

NIH RELAIS Document Delivery

NIH-10082503

NIH -- W1 J0796

JANICE LEE
NIDCR/NIH, bldg 30, rm 229
Bethesda, MD 20892

ATTN:	SUBMITTED:	2001-12-03 17:17:20
PHONE: 301-435-1674	PRINTED:	2001-12-04 16:27:07
FAX: -	REQUEST NO.:	NIH-10082503
E-MAIL:	SENT VIA:	LOAN DOC
		5181621

NIH	Fiche to Paper	Journal
TITLE:	JOURNAL OF NUCLEAR MEDICINE : OFFICIAL PUBLICATION, SOCIETY OF MEDICINE	
PUBLISHER/PLACE:	Society Of Nuclear Medicine New York Ny	
VOLUME/ISSUE/PAGES:	1998 Feb;39(2):238-40 238-40	
DATE:	1998	
AUTHOR OF ARTICLE:	Chen CC; Czerwiec FS; Feuillan PP	
TITLE OF ARTICLE:	Visualization of fibrous dysplasia during somatost	
ISSN:	0161-5505	
OTHER NOS/LETTERS:	Library reports holding volume or year 0217410 9476926	
SOURCE:	PubMed	
CALL NUMBER:	W1 J0796	
NOTES:	i do not have an ip address at this terminal.	
REQUESTER INFO:	JANICELEE	
DELIVERY:	E-mail: jlee@dir.nidcr.nih.gov	
REPLY:	Mail:	

NOTICE: THIS MATERIAL MAY BE PROTECTED BY COPYRIGHT LAW (TITLE 17, U.S. CODE)

-----National-Institutes-of-Health,-Bethesda,-MD-----

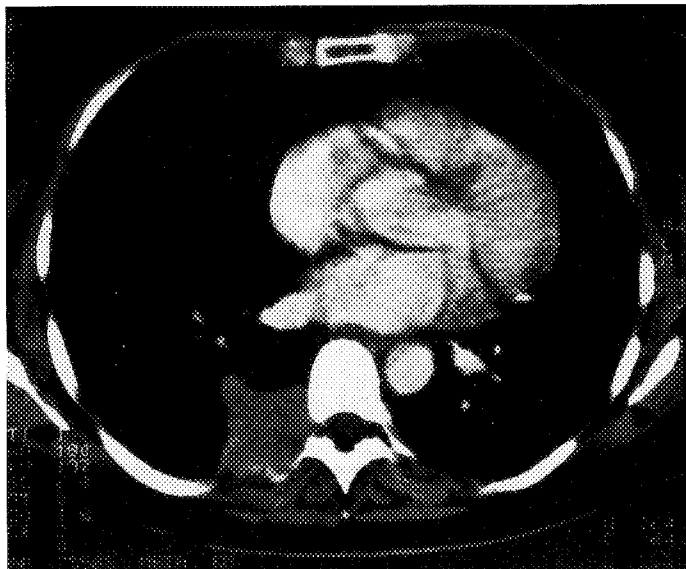

FIGURE 3. Transmission CT confirmed the scintigraphically detected lesion in the posterior mediastinum.

with some ^{131}I positive metastases, ^{201}Tl or other nonspecific tracers can detect additional ^{131}I negative lesions (16,17).

CONCLUSION

We report a patient with metastasizing papillary thyroid carcinoma oxyphilic subtype, in whom thyroid ^{131}I whole-body scan nor measurement of serum Tg was able to indicate metastatic disease. The lack of ^{131}I accumulation in differentiated thyroid carcinoma with oxyphilic subtype is well known (18,19). However, the additional absence of Tg expression, as demonstrated in this case, is a rare phenomenon. For patients with oxyphilic subtype and negative Tg expression, ^{201}Tl or other nonspecific tracers may be the only tool to detect metastatic disease. Therefore, ^{201}Tl whole-body scans or other nonspecific radionuclides should be used consistently in the postoperative follow-up, especially in patients with oxyphilic subtype of differentiated thyroid carcinoma and negative immunohistochemical Tg expression.

REFERENCES

1. Lubin E, Mechlis-Frish S, Zatz S, et al. Serum thyroglobulin and iodine- ^{131}I whole-body scan in the diagnosis and assessment of treatment for metastatic differentiated thyroid carcinoma. *J Nucl Med* 1994;35:257-262.
2. Van Sörge-Van Boxtel RAJ, Van Eck-Smit BLF, Goslings BM. Comparisons of serum thyroglobulin, I- ^{131}I and Tl- ^{201}Tl scintigraphy in the postoperative follow-up of differentiated thyroid cancer. *Nucl Med Commun* 1993;14:365-372.
3. Uğur Ö, Kostakoglu L, Caner B, et al. Comparison of Tl- ^{201}Tl , Tc- $^{99\text{m}}$ -MIBI and I- ^{131}I imaging in the follow-up of patients with well-differentiated thyroid carcinoma. *Nucl Med Commun* 1996;17:373-377.
4. Schlumberger M, Challeton C, De Vathaire F, et al. Radioactive iodine treatment and external radiotherapy for lung and bone metastases from thyroid carcinoma. *J Nucl Med* 1996;37:598-605.
5. Lind P, Gallowitsch HJ. The use of nonspecific tracers in the follow-up of differentiated thyroid cancer: results with Tc- $^{99\text{m}}$ tetrofosmin whole-body scintigraphy. *Acta Med Austriaca* 1996;23:69-75.
6. Franceschi M, Kusic Z, Franceschi D, et al. Thyroglobulin determination, neck ultrasonography and iodine- ^{131}I whole-body scintigraphy in differentiated thyroid carcinoma. *J Nucl Med* 1996;37:446-451.
7. Ozata M, Suzuki S, Miyamoto T, et al. Serum thyroglobulin in the follow-up of patients with treated differentiated thyroid cancer. *J Clin Endocrinol Metab* 1994;79:98-105.
8. Brendel AJ, Guyot M, Jeandot R, et al. Thallium- ^{201}Tl imaging in the follow-up of differentiated thyroid carcinoma. *J Nucl Med* 1988;29:1515-1520.
9. Hoefnagel CA, Delprat CC, Marcuse HR, et al. Role of thallium- ^{201}Tl total-body scintigraphy in follow-up of thyroid carcinoma. *J Nucl Med* 1986;27:1854-1857.
10. Ramanna L, Waxman A, Braunstein G. Thallium- ^{201}Tl scintigraphy in differentiated thyroid cancer: comparison with radioiodine scintigraphy and serum thyroglobulin determinations. *J Nucl Med* 1991;32:441-446.
11. Burman KD, Anderson JH, Wartofsky L, et al. Management of patients with thyroid carcinoma: application of thallium- ^{201}Tl scintigraphy and magnetic resonance imaging. *J Nucl Med* 1990;31:1958-1964.
12. Charles ND, Vitti RA, Brooks K, et al. Thallium- ^{201}Tl SPECT increases detectability of thyroid cancer metastases. *J Nucl Med* 1990;31:147-153.
13. Briele B, Hotze H, Kropp J, et al. Comparison of Tl- ^{201}Tl and Tc- $^{99\text{m}}$ MIBI in the follow-up of differentiated thyroid carcinoma. *Nuklearmedizin* 1991;30:115-124.
14. Elser H, Henze M, Hermann C, et al. Follow-up of differentiated thyroid carcinoma by Tc- $^{99\text{m}}$ MIBI. *Nuklearmedizin* 1997;36:7-12.
15. Klain M, Maurea S, Cuocolo A, et al. Tc- $^{99\text{m}}$ tetrofosmin imaging in thyroid diseases. Comparison with Tc- $^{99\text{m}}$ pertechnetate, thallium- ^{201}Tl and Tc- $^{99\text{m}}$ methoxyisobutylisonitrile scans. *Eur J Nucl Med* 1996;23:1568-1574.
16. Lind P, Gallowitsch HJ, Langsteiger W, et al. Technetium- $^{99\text{m}}$ tetrofosmin whole-body scintigraphy in the follow-up of differentiated thyroid carcinoma. *J Nucl Med* 1997;38:348-352.
17. Nemec J, Zamrzní V, Pohunková D, et al. The rationale use of Tl- ^{201}Tl scintigraphy in the evaluation of differentiated thyroid cancer. *Eur J Nucl Med* 1984;9:261-264.
18. Reiners Ch, Schäffer R. Feasibility and limitations of radioiodine therapy in oxyphilic, medullary and anaplastic thyroid cancer. *Nuklearmedizin* 1991;14:37-43.
19. Hamann A, Gratz KF, Soudah B, et al. Clinical behavior of oxyphilic thyroid carcinoma. *Nuklearmedizin* 1992;31:230-238.

Visualization of Fibrous Dysplasia During Somatostatin Receptor Scintigraphy

Clara C. Chen, Frank S. Czerwiec and Penelope P. Feuillan

Department of Nuclear Medicine, Warren G. Magnuson Clinical Center and Developmental Endocrinology Branch, National Institute of Child Health and Human Development, National Institutes of Health, Bethesda, Maryland

Somatostatin receptor scintigraphy was performed on a patient with McCune-Albright syndrome and acromegaly. No evidence of pituitary disease was found, but uptake of ^{111}In -pentetate was noted in areas of fibrous dysplasia. This uptake was not changed after 6 mo of octreotide therapy. The patient's bone disease also remained stable. The possible implications of these findings are discussed.

Key Words: indium-111-pentetate; fibrous dysplasia; McCune-Albright syndrome; somatostatin

J Nucl Med 1998; 39:238-240

Somatostatin receptor scintigraphy with ^{111}In -pentetate (Octreoscan®), a labeled form of the somatostatin analog octreotide, is used primarily in localizing neuroendocrine tumors. Sensitivities of >90% have been reported for gastrinomas, paragangliomas and carcinoid tumors (1) and of 70%-75%

Received Jan. 16, 1997; accepted Apr. 23, 1997.

For correspondence or reprint contact: Clara C. Chen, MD, Department of Nuclear Medicine, Warren G. Magnuson Clinical Center, NIH, Building 10/1C401, 10 Center Drive MSC 1180, Bethesda, MD 20892-1180.

for growth hormone (GH)-secreting pituitary adenomas (2,3). Specific binding also occurs in inflammation (leukocytes) (4), myxedema (fibroblasts) (5) and veins (6,7). We report a case of ^{111}In -pentetreotide uptake by areas of fibrous dysplasia in a patient with McCune-Albright syndrome and acromegaly.

CASE REPORT

The patient was an 11-yr-old girl with McCune-Albright syndrome manifested by café-au-lait spots, precocious puberty, goiter and subclinical hyperthyroidism and polyostotic fibrous dysplasia. She had progressive bone disease primarily involving the skull and extremities and required bilateral hip osteotomies with placement of femoral rods by age 7. Radiographic evidence of rickets also was noted and she was treated with calcitriol and phosphate supplements. At age 10, acromegaly was diagnosed with a coarsening of facial features and elevated levels of GH, insulin-like growth factor (IGF)-Type I and IGF-binding protein-Type 3 (8). Magnetic resonance imaging with gadolinium enhancement showed no pituitary or hypothalamic abnormalities.

Before initiating therapy with the somatostatin analog octreotide (Sandostatin[®]), the patient was imaged with ^{111}In -pentetreotide (4 mCi), and 4-hr whole-body images using a double-headed gamma camera and medium-energy collimators were obtained. SPECT images of the skull also were obtained at 4- and 24-hr. No intracranial abnormalities were noted, however, multiple areas of abnormally increased bone uptake were observed (Fig. 1).

After 6 mo of treatment with Sandostatin (100 μg tid), GH, IGF-Type I and IGF-binding protein-Type 3 levels had returned to normal. Indices of bone turnover (serum alkaline phosphatase, urinary hydroxyproline, urinary pyridinium cross-links), which had been fluctuating before therapy, continued to do so. Repeat ^{111}In -pentetreotide imaging performed 1 wk after discontinuation of Sandostatin was unchanged, and again revealed multiple areas of increased bone uptake. These were later correlated with lesions observed on a bone scan (14 mCi $^{99\text{m}}\text{Tc}$ -MDP) performed to assess extent of bone disease (Fig. 2).

DISCUSSION

McCune-Albright syndrome, which is characterized by polyostotic fibrous dysplasia, café-au-lait spots, precocious puberty and other associated endocrinopathies such as thyroid disease and acromegaly, is thought to result from the presence of activating somatic mutations in the alpha subunit of the G_s protein ($G_s \alpha$). These mutations result in increased G_s protein activity and overproduction of cyclic AMP and are thought to underlie all the varied endocrine and organ disorders observed in McCune-Albright patients including bone lesions (9,10).

Somatostatin receptor scintigraphy has a sensitivity of 70%–75% for detecting GH-secreting pituitary adenomas (2,3). However, whereas 80%–90% of patients with acromegaly have radiographic evidence of pituitary adenoma, approximately 50% of McCune-Albright patients with acromegaly do not (11). Thus, the negative pituitary findings with ^{111}In -pentetreotide and MRI in our patient are not surprising.

Garcia et al. (12) reported increased uptake of pentetreotide in the frontal bone of an adult male acromegalic patient with hyperprolactinemia and polyostotic fibrous dysplasia of the skull and right lower extremity. However, they did not specify if this finding corresponded to the area of known involvement with fibrous dysplasia in the skull. No abnormal uptake was described in the right lower extremity as the rest of the study was described as normal. In another report, Gessl et al. (13) observed pituitary uptake of ^{111}In -pentetreotide in a patient with atypical McCune-Albright syndrome (fibrous dysplasia and a



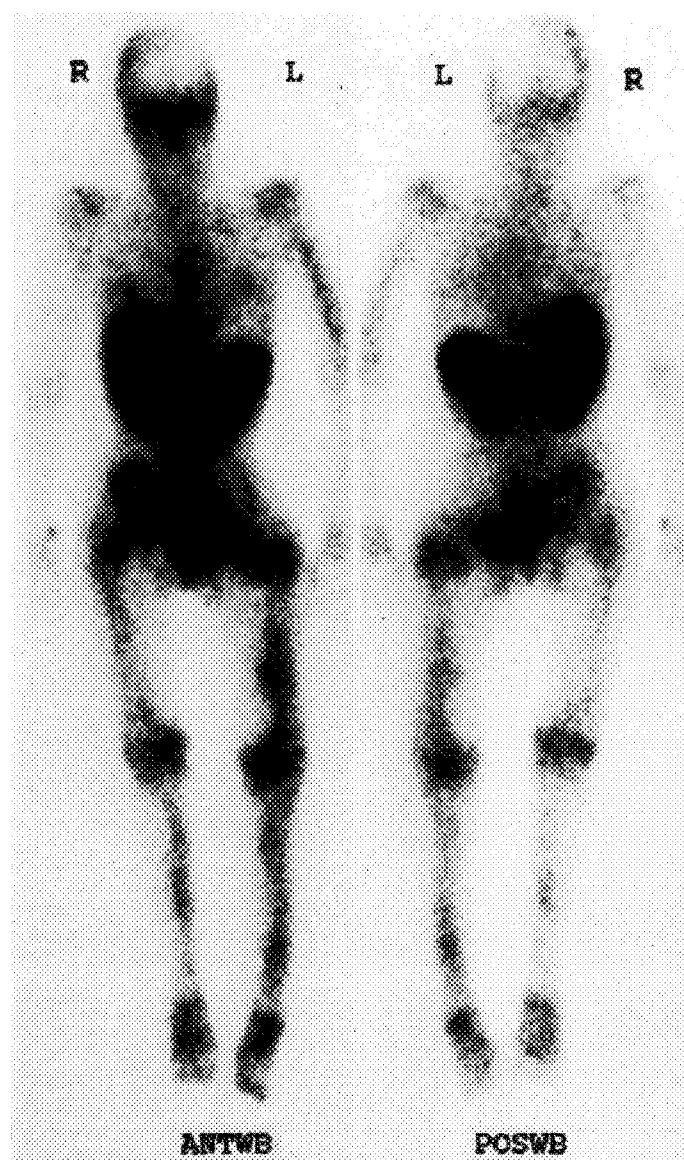

FIGURE 1. Pretreatment Octreoscan shows abnormal increased bone uptake, particularly in the skull, left humerus, left femur and right hemipelvis. Lesser increased uptake is seen in the right proximal femur and both tibias. These findings correspond to areas of fibrous dysplasia on bone scan (Fig. 2). Follow-up Octreoscan after 6 mo of therapy with Sandostatin was unchanged.

pituitary adenoma but without the $G_s \alpha$ mutation). Uptake in the patient's fibrous dysplasia was not described. In contrast, abnormal uptake of pentetreotide was present in all major sites of known fibrous dysplasia in our patient, although several smaller lesions such as those in ribs were not appreciated.

The significance of increased uptake of ^{111}In -pentetreotide in fibrous dysplasia is unclear. In part, it may be due to increased delivery of the radiopharmaceutical to these lesions, which can be highly vascularized in areas (14). In addition, specific binding of pentetreotide to vascular beds may be occurring as described in tumors (6) and in the synovium of patients with active rheumatoid arthritis (7).

There is the possibility that somatostatin receptors are expressed by the fibrous dysplastic cells themselves. Dysplastic lesions are thought to derive from osteoblastic precursors that have been developmentally arrested by the activating $G_s \alpha$ mutation (10). Somatostatin receptors have been found in osteoblastic precursors in neonatal rat bones (15), and they have been implicated in regulating bone development (16). Inanir et



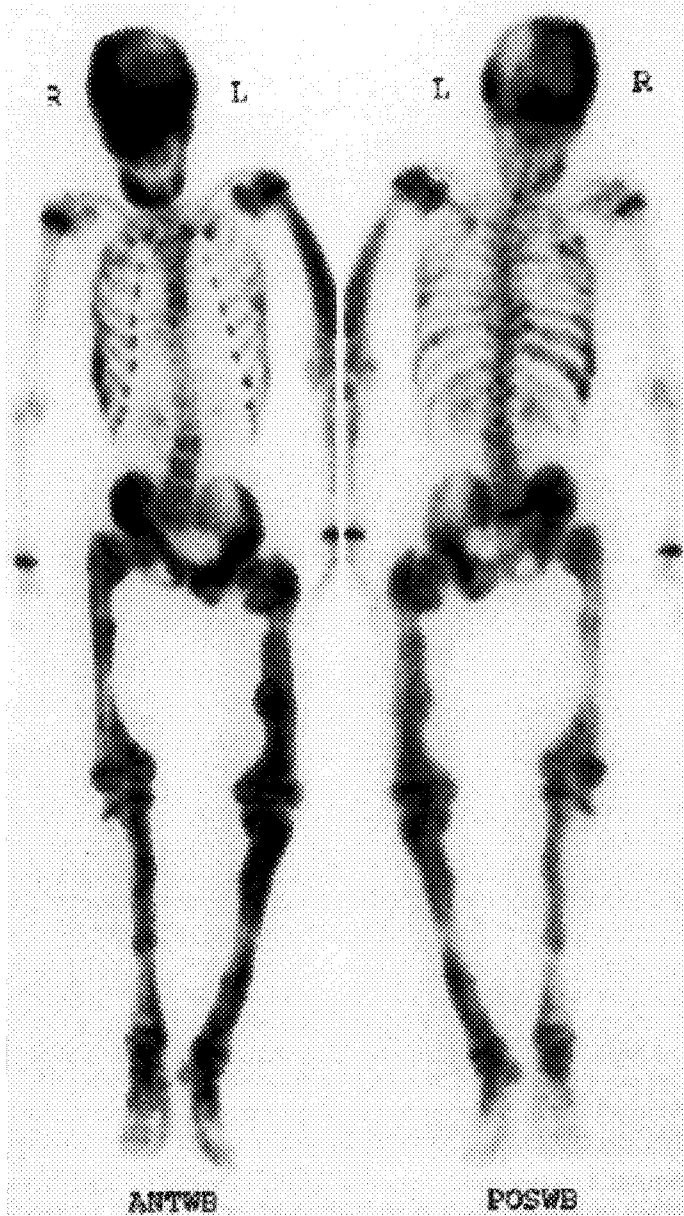

FIGURE 2. Bone scan showing multiple areas of increased uptake consistent with fibrous dysplasia. Major findings correlate with those seen on Octreoscan. The bone scan reveals additional areas of bony disease that are not seen on the Octreoscan.

al. (17) observed that ^{111}In -pentetreotide uptake in benign and malignant bone tumors, which could be decreased after a course of cold octreotide therapy, also suggests the presence of specific somatostatin receptors in those lesions.

If there are somatostatin receptors in fibrous dysplasia as suggested by ^{111}In -pentetreotide scanning in our patient, might there be a role for somatostatin in the pathogenesis or treatment of this disease? Somatostatin is known to act through G protein-coupled receptors and, in many organ systems, modulates function negatively by inhibiting adenylyl cyclase and decreasing production of cyclic adenosine monophosphate (18). It inhibits both proliferation and differentiation of bone/carti-

lage precursor cells (16), and has shown some effectiveness in the treatment of osteosarcoma-bearing mice (19) and rats bearing chondrosarcoma (20,21). Somatostatin analogs may nullify the effects of the G_s α mutation and halt or reverse the progress of bone disease in McCune-Albright syndrome. However, there have been no reports documenting either positive or negative responses of fibrous dysplasia to octreotide therapy. In our patient, no changes were noted in her bone disease after 6 mo of Sandostatin, and her laboratory indices of bone metabolism continued to fluctuate as they had before therapy. We were not able to document any definite effect of Sandostatin on our patient's fibrous dysplasia. Further investigation is needed to clarify somatostatin's role, if any, in this and other bone diseases.

REFERENCES

1. Krenning EP, Kwekkeboom DJ, Reubi JC, et al. Indium-111-octreotide scintigraphy in oncology. *Digestion* 1993;54(suppl 1):84-87.
2. Krenning EP, Kwekkeboom DJ, Bakker WH, et al. Somatostatin receptor scintigraphy with [^{111}In -DTPA-D-Phe1]- and [^{123}I -Tyr3]-octreotide: the Rotterdam experience with more than 1000 patients. *Eur J Nucl Med* 1993;20:716-731.
3. Scheidhauer K, Hildebrandt G, Luyken C, Schomacker K, Klug N, Schicha H. Somatostatin receptor scintigraphy in brain tumors and pituitary tumors: first experiences. *Horm Metab Res Suppl* 1993;27:59-62.
4. van Hagen PM, Krenning EP, Kwekkeboom DJ, et al. Somatostatin and the immune and haematopoietic system; a review. *Eur J Clin Invest* 1994;24:91-99.
5. Priestley GC, Aldridge RD, Sime PJ, Wilson D. Skin fibroblast activity in pretibial myxedema and the effect of octreotide (Sandostatin) in vitro. *B J Dermatol* 1994;131:52-56.
6. Reubi JC, Horisberger U, Laissue J. High density of somatostatin receptors in veins surrounding human cancer tissue: role in tumor-host interaction? *Int J Cancer* 1994;56:681-688.
7. Reubi JC, Waser B, Markusse HM, Krenning EP, Van Hagen M, Laissue JA. Vascular somatostatin receptors in synovium from patients with rheumatoid arthritis. *Eur J Pharmacol* 1994;271:371-378.
8. Feuilleux PP, Jones J, Ross JL. Growth hormone hypersecretion in a girl with McCune-Albright syndrome: comparison with controls and response to a dose of long-acting somatostatin analog. *J Clin Endocrinol Metab* 1995;80:1357-1360.
9. Weinstein LS, Shenker A, Gejman PV, Merino MJ, Friedman E, Spiegel AM. Activating mutations of the stimulatory G protein in the McCune-Albright syndrome. *N Engl J Med* 1991;325:1688-1695.
10. Shenker A, Weinstein LS, Sweet DE, Spiegel AM. An activating G_s α mutation is present in fibrous dysplasia of bone in the McCune-Albright syndrome. *J Clin Endocrinol Metab* 1994;79:750-755.
11. Sherman SI, Ladenson PW. Octreotide therapy of growth hormone excess in the McCune-Albright syndrome. *J Endocrinol Invest* 1992;15:185-190.
12. Garcia MB, Koppeschaar HP, Lips CJ, Thijssen JH, Krenning EP. Acromegaly and hyperprolactinemia in a patient with polyostotic fibrous dysplasia: dynamic endocrine studies and treatment with the somatostatin analogue octreotide. *J Endocrinol Invest* 1994;17:59-65.
13. Gessl A, Freissmuth M, Czech T, et al. Growth hormone-prolactin-thyrotropin-secreting pituitary adenoma in atypical McCune-Albright syndrome with functionally normal G_s α protein. *J Clin Endocrinol Metab* 1994;79:1128-1134.
14. Lichtenstein L, Jaffe HL. Fibrous dysplasia of bone. *Clinical Pathology* 1942;33:777-816.
15. Mackie EJ, Trechsel U, Bruns C. Somatostatin receptors are restricted to a subpopulation of osteoblast-like cells during endochondral bone formation. *Development* 1990;110:1233-1239.
16. Weiss RE, Reddi AH, Nimni ME. Somatostatin can locally inhibit proliferation and differentiation of cartilage and bone precursor cells. *Calcif Tissue Int* 1981;33:425-430.
17. Inanir S, Unlu M, Okudan B, Cila E, Atik S. Indium-111 octreotide scintigraphy in patients with bone tumours of the extremities. *Eur J Nucl Med* 1996;23:987-990.
18. Patel YC, Greenwood MY, Panetta R, Demchyshyn L, Niznik H, Srikant CB. The somatostatin receptor family. *Life Sci* 1995;57:1249-1265.
19. Schally AV, Cai R-Z, Torres-Aleman I, et al. Endocrine, gastrointestinal, and antitumor activity of somatostatin analogues. In: Moody TW, ed. *Neural and endocrine peptides and receptors*. NY: Plenum Press; 1987:73-88.
20. Reubi JC. A somatostatin analogue inhibits chondrosarcoma and insulinoma tumour growth. *Acta Endocrinologica* 1985;109:108-114.
21. Redding TW, Schally AV. Inhibition of growth of the transplantable rat chondrosarcoma by analogs of hypothalamic hormones. *Proc Natl Acad Sci USA* 1983;80:1078-1082.