

NIH RELAIS Document Delivery

NIH-10091473

NIH -- W1 BA46EM

PAMELA GEHRON ROBEY
CSDB/NIDR/NIH Bldng 30 Rm 228
30 CONVENT DRIVE MSC 4320
BETHESDA, MD 20892

ATTN:	SUBMITTED:	2001-12-14 10:57:03
PHONE: 301-496-4563	PRINTED:	2001-12-18 08:31:40
FAX: 301-402-0824	REQUEST NO.:	NIH-10091473
E-MAIL:	SENT VIA:	LOAN DOC 5296540

NIH	Fiche to Paper	Journal
TITLE:	BAILLIERE'S BEST PRACTICE _RESEARCH. CLINICAL RHEUMATOLOGY	
PUBLISHER/PLACE:	Bailliere Tindall, London :	
VOLUME/ISSUE/PAGES:	2000 Jun;14(2):385-98	385-98
DATE:	2000	
AUTHOR OF ARTICLE:	Chapurlat RD; Meunier PJ	
TITLE OF ARTICLE:	Fibrous dysplasia of bone.	
ISSN:	1521-6942	
OTHER NOS/LETTERS:	Library reports holding volume or year 100883496 10925751	
SOURCE:	PubMed	
CALL NUMBER:	W1 BA46EM	
REQUESTER INFO:	AB424	
DELIVERY:	E-mail: probey@DIR.NIDCR.NIH.GOV	
REPLY:	Mail:	

NOTICE: THIS MATERIAL MAY BE PROTECTED BY COPYRIGHT LAW (TITLE 17, U.S. CODE)

-----National-Institutes-of-Health,-Bethesda,-MD-----

Fibrous dysplasia of bone

Roland D. Chapurlat MD

Assistant Professor of Rheumatology

Pierre J. Meunier MD

Professor of Rheumatology

Department of Rheumatology and Bone Diseases, Pavillon F, Hôpital E. Herriot, 69437, Lyon Cedex 03, France

Fibrous dysplasia of bone is a disease that can involve one or several bones and is characterized by bone deformities, pain and iterative fractures. Some patients can present with endocrine dysfunction (generally precocious puberty) and cutaneous café-au-lait spots. Some complications, such as nerve compression and malignant transformation, are uncommon. Many patients can, however, be asymptomatic. Diagnosis relies on X-ray examination and pathology. Prognosis is assessed by X-rays and markers of bone remodelling. Several breakthroughs in the understanding of the pathophysiology have been made in the past 10 years. It is now recognized that fibrous dysplasia is caused by a somatic activating mutation of the *Gsx* subunit of protein G, resulting in an increased cAMP concentration and thus in abnormalities of osteoblast differentiation, these osteoblasts producing abnormal bone. There is also an increase in interleukin-6-induced osteoclastic bone resorption, which is the rationale for treating these patients with bisphosphonates. In the past 10 years, the bisphosphonate pamidronate has been used by infusion for fibrous dysplasia (two courses per year), with good results with respect to pain and, in about 50% of patients, the refilling of osteolytic lesions.

Key words: fibrous dysplasia of bone; McCune–Albright syndrome; pamidronate; bisphosphonates; G-protein.

Fibrous dysplasia (FD) of bone is a rare congenital disease characterized by a focal proliferation of fibrous tissue in the bone marrow, leading to osteolytic lesions, deformities and fractures.¹ It may account for about 2.5% of bone disorders and 7% of so-called benign bone tumours.² The epidemiology of this disease is, however, not well known, and few studies have addressed the issue of treatment.

CLINICAL AND RADIOLOGICAL FEATURES

Many patients with FD are asymptomatic. The first symptoms often present during childhood or adolescence, but the diagnosis can be made in adults with mild or absent symptoms when an X-ray is performed for another reason. FD can be limited to a single bone (monostotic form) or may involve several bones (polyostotic form). In polyostotic FD, one side of the body is generally preferentially involved. Monostotic

forms are often asymptomatic, and the diagnosis often comes to light as an incidental X-ray finding.³

Clinical symptoms

Pain

Patients with FD can suffer from bone pain, but this pain is seldom of articular origin, except when secondary osteoarthritis is present. Pain is often the consequence of an incomplete fracture, being either spontaneous or triggered by a minor trauma.⁴ The intensity of the pain is variable, ranging from minimal to excruciating, and can be activated by palpation. This pain can have pseudo-inflammatory characteristics in some patients, with or without swelling.

Bone deformities

The shape of all long bones can be altered, giving a shepherd's crook deformity of the tibia or femur.⁴ The forearm or the humerus can also be affected. When the craniofacial bones are involved⁵, the most common presentation of the disease is facial asymmetry and swelling. These deformities can result in exophthalmia, abnormalities of tooth development and leontiasis ossea, and significant prejudice may arise as a result of the sufferer's appearance.

Fractures

A pathological fracture is the most common way of discovering FD.^{3,4} Fractures of all the involved bones can occur, either because of deformities altering the mechanical properties of long bones during growth, or because of osteolytic lesions, which reduce cortical thickness. These fractures often result in severe functional incapacity, and corrective surgery is commonly required.

Radiological features

The radiological characteristics are diverse and depend on the degree of ossification of FD lesions, i.e. the proportion of bone and fibrous tissue in a lesion. The typical lesions appear to expand from the medulla to the cortex and are cystic (Figure 1). These lesions generally thin the surrounding cortical bone.⁶ The cortex sometimes becomes sclerotic, especially after a previous fracture. The lesions usually exhibit a ground glass appearance or are radiolucent. Calcification may be visible if a significant amount of cartilage is present within the lesion. Sclerotic or mixed lesions can also be observed if there is a large amount of osseous tissue. All these types of lesion look benign, i.e. there is no periosteal reaction or soft tissue involvement.

The long bones are most commonly involved, and cystic lesions are usually observed. The ribs, iliac bones and small bones, for example those of fingers, can also display this type of lesion. Radiological diagnosis may be less easy for sites in the skull and facial bones because the lesions often resemble those of Paget's disease of bone or condensations. Spinal lesions are very rare and take many radiological forms, such as a lytic or pseudo-angiomatous appearance. In such cases, it is generally impossible to confirm the diagnosis only by imaging, and a bone biopsy is required.

Figure 1. Typical old girl.

McCune-Albright

McCune-Albright syndrome is characterized by the occurrence of café-au-lait spots, bone deformities, and the presence of neurofibromas. The café-au-lait spots are usually located on the trunk and limbs, and may extend to the face. The bone deformities are usually of the fibrous dysplasia type, and the neurofibromas are usually of the peripheral nerve type.

Multiple endocrine adenomas and hyperthyroidism may also be present. The café-au-lait spots are usually more numerous than in the same side of the body, and may be segmental.

The co-existence of café-au-lait spots, bone deformities, and neurofibromas is known as the triad and is characteristic of the disease.

The co-existence of café-au-lait spots, bone deformities, and neurofibromas is known as the triad and is characteristic of the disease.

gnosis often comes to light as an incidental

, but this pain is seldom of articular origin, present. Pain is often the consequence of an injury or triggered by a minor trauma.⁴ The range can be from minimal to excruciating, and can be pseudo-inflammatory characteristics in some

giving a shepherd's crook deformity of the humerus can also be affected. When the common presentation of the disease is facial, it can result in exophthalmos, abnormalities of the nose and significant prejudice may arise as a result

on way of discovering FD.^{3,4} Fractures of all bones can occur because of osteolytic lesions, which reduce the mechanical strength and result in severe functional incapacity, and

and depend on the degree of ossification of the fibrous tissue in a lesion. The typical lesions are in the cortex and are cystic (Figure 1). These lesions are usually visible on the radiograph of the bone.⁶ The cortex sometimes becomes thin. The lesions usually exhibit a ground glass appearance. The lesions may be visible if a significant amount of fibrous tissue is present. Fibrotic or mixed lesions can also be observed. All these types of lesion look benign, but they can involve the bone.

involved, and cystic lesions are usually seen in the long bones, for example those of the fingers, can also be seen in the skull. The diagnosis may be less easy for sites in the skull because they resemble those of Paget's disease of bone or osteosarcoma and take many radiological forms, such as a mixed pattern. In such cases, it is generally impossible to make a definite diagnosis and a bone biopsy is required.

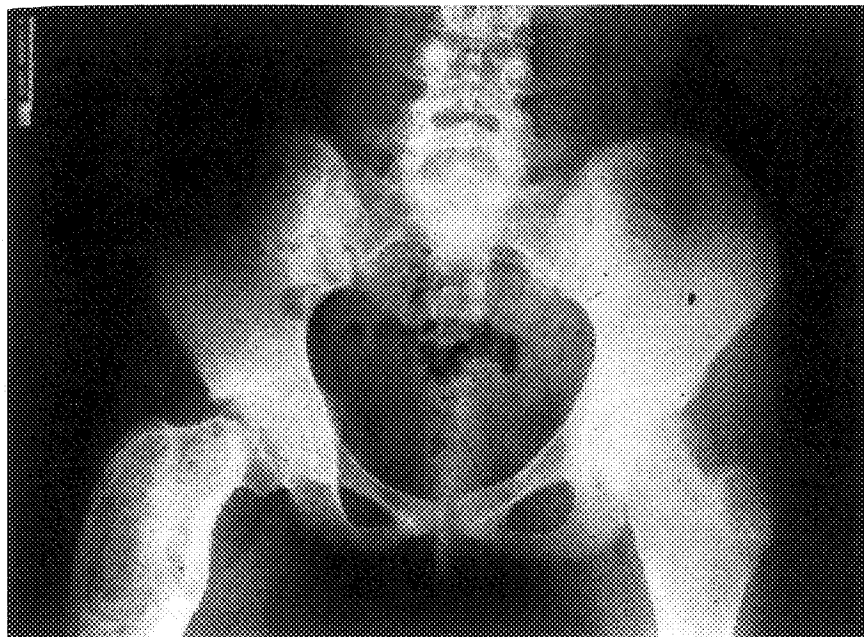

Figure 1. Typical X-ray appearance of fibrous dysplasia of bone involving both femoral necks in a 16-year-old girl.

McCune-Albright syndrome and other associations

McCune-Albright syndrome (MAS) was first described as a triad defined by the co-occurrence of precocious puberty, polyostotic FD and areas of brown hyperpigmentation of the skin (café-au-lait spots).^{7,8} This hyperpigmentation is distinguished from that of neurofibromatosis by the shape of its borders, which are more irregular and similar to the coast of Maine, in contrast to those of neurofibromatosis, which are smoother, being more similar to the coast of California.⁸ These café-au-lait spots are usually on the same side of the body as the bone involvement, often being arranged in a segmental pattern that follows the development lines of Blaschko.⁹

Multiple endocrine abnormalities may co-exist, for example thyroid nodules and hyperthyroidism¹⁰, adrenal hyperplasia and hypercortisolism¹¹, pituitary tumours with acromegaly¹⁰ or hyperprolactinaemia, and hypophosphataemic rickets and osteomalacia resulting from an inappropriately decreased reabsorption of phosphate from the renal tubules.¹² Non-endocrine abnormalities are occasionally present, affecting the liver, heart, thymus, spleen, liver, bone marrow, gastrointestinal tract and brain.¹³ However, the vast majority of patients present with only two of the features of the triad and are still considered to have MAS.

The co-existence of FD and intramuscular myxomas may be seen in some patients (Mazabraud's syndrome), particularly those with polyostotic FD and MAS.¹⁴ These myxomas are often large and multiple.

Diagnosis

The diagnosis should be based on the clinical, radiological and pathological findings. Clinical symptoms are non-specific, and the diagnosis has to be considered in patients with radiological features resembling those of FD. One should think of FD even in asymptomatic individuals. In polyostotic FD or in MAS, the radiological findings are often sufficient to provide a high probability of the diagnosis, and a bone biopsy is generally unnecessary. In contrast, many diagnoses are possible in monostotic FD, and a bone biopsy may be useful to confirm both the diagnosis of FD and that the lesion is not malignant. The bone biopsy is likely to result in a fracture, which can be difficult to heal. It should thus be avoided whenever possible, provided the radiological appearance allows differential diagnoses to be ruled out. Bone biopsy is usually performed in children during the surgical treatment of the first fracture. The most common differential diagnoses are Paget's disease of bone, cherubism, meningioma, angioma and osteofibrous dysplasia. In Paget's disease, dedifferentiation of the cortices is generally observed on X-ray, and there are no cystic cavities within the bone. In FD, cortical bone is thinned by the cancellous fibrous processes. The diagnosis of FD is also to be considered in a patient with numerous characteristic café-au-lait macules with or without precocious puberty.

Computed tomography (CT) and magnetic resonance imaging (MRI) can be of further assistance in studying bone abnormalities to prove the diagnosis of FD and avoid a bone biopsy. A ground glass appearance can be shown on CT scanning, as well as bone widening and islets of heterogeneous bone in the medulla.^{15,16} Density values may vary, largely as a function of the amount of both fibrous and bone tissue. Density readings can be useful in distinguishing FD from other conditions such as osteomyelitis, Langerhans granulomatosis and some malignancies, in which bone density is significantly lower. In contrast, CT scans do not preclude the diagnosis of other cystic conditions. The fibrous tissue is responsible for the low-intensity signals seen on MRI T1-weighted and spin-echo sequences.¹⁷ Variable-intensity signals, especially high-intensity signals in T2-weighted sequences, are a consequence of the heterogeneous histology seen in FD, and of metabolically active lesions.¹⁸ Non-specific liquid intensity signals are encountered in cases of cystic FD lesions. High-intensity signals after gadolinium injection may be present, with no established cause.

When the diagnosis cannot be ascertained by imaging methods, bone biopsy is necessary, but the high risk of fracture of the involved bone needs to be considered. The most prominent histological characteristic¹ of FD is fibrous tissue made up of immature mesenchymal cells, expanding from the medullary cavity to the cortical bone. Long, spindle-shaped fibroblast-like cells are arranged in parallel arrays or whirls. They are embedded in a matrix of parallel collagen fibrils.¹⁹ These spindle-shaped cells are abnormally differentiated to an osteoblastic phenotype as they express alkaline phosphatase. Spicules of woven bone are located in the fibrous tissue. These osteoblasts, involved in the deposition of lesional bone, produce a bone matrix enriched in some anti-adhesion molecules (versican and osteonectin) and poor in the pro-adhesive molecules osteopontin and bone sialoprotein.²⁰ Islands of hyaline cartilage can sometimes be noted embedded in the fibrous tissue.¹⁹ Recently, three primary, but distinct, histological patterns have been described²¹ – the Chinese writing, sclerotic/Pagetoid and sclerotic/hypercellular types – which seem to be characteristically associated with the axial/appendicular skeleton, cranial bones and gnathic bones respectively. The outer cortical bone is often invaded by FD as a consequence of the action of surrounding osteoclasts, resulting in cortical thinning²² (Figure 2).

Figure 2. Histology of bone marrow.

OUTCOME

Prognosis

Usual evolution

The general prognosis is good, and some severe disease may require iterative fracture repair. The prognosis is also

Complications

Malignancies are rare, but their frequency is increasing. Around 50% of patients receive a radiological diagnosis of FD. The recognition of FD is developing, and the extension of the disease is suspected. The diagnosis of FD is often delayed. Neurological complications are rare, but expansion of the disease can lead to neurological symptoms.

cord compression. Urgent surgery may be required for optic nerve compression. When this highly specialized surgery has not immediately been available, high-dose corticosteroids (1 mg/kg per day) have been tried, with good results.

Assessment of prognosis

Evaluating the prognosis in patients with FD can be undertaken using biochemical markers of bone turnover and various imaging techniques, such as plain X-rays, CT, MRI and bone scanning. These techniques allow the clinician to study the severity of a lesion, its regional consequences and the number of possible other lesions.

Bone markers

Bone markers are used to assess the activity of the disease and the response to treatment. The classical markers in FD are serum total bone alkaline phosphatase (SAP) and urinary hydroxyproline (OHP). SAP is found to be elevated in about 75% of patients^{8,28,29}, its level being proportional to the extent and activity of the disease. The same is true for OHP, although it is less sensitive as a marker. In any one patient, SAP activity can vary over time, according to the spontaneous activity of the disease.²⁸ Osteocalcin (OC), urinary deoxypyridinoline (D-Pyr) and the C-telopeptide of type I collagen breakdown products (CTX) can also be raised in patients with FD.³⁰ However, OC and urinary D-Pyr have been used in only a small number of patients, so it is difficult to draw a firm conclusion with regard to their sensitivity in assessing the activity of FD and the response to treatment. In contrast, urinary CTX levels are increased in active forms of FD, showing a sharp decrease after treatment with the bisphosphonate pamidronate.^{31,32}

Imaging

It is important to perform a bone scan at least once, when the diagnosis is made, in order to map the sites of disease. There is an increased uptake in dysplastic lesions, generally with a lower intensity than is seen in Paget's disease. CT scanning is often necessary to assess the risk of fracture as it reveals fissures or thinning of cortices that can be missed on plain X-rays. MRI is less useful as the clinical relevance of the altered signals is unclear. MRI may sometimes reveal features of the exceptional malignant transformation.

Bone densitometry

It has recently been suggested that hip densitometry could be helpful in assessing the response to bisphosphonate treatment, revealing a sharp increase in the bone mineral density of femoral neck lesions after only 1–2 years of treatment.^{33,34}

NEW UNDERSTANDINGS

In pathophysiology

Mutations of the Gs α subunit gene that lead to the constitutive activation of protein Gs and cAMP production have been identified in various tissues taken from MAS patients.^{35,36} These mutations involve a substitution of arg at position 201 by his or cys,

which can be detected. The disease is proposed to be caused by a mutated gene co-expressed in all hyperplastic or endocrine tissues and bone, the dysplastic lesions as in MAS, but at a lower level in mutant cells.⁴¹

The cells present a high proliferation rate, but the alkaline phosphatase activity is disrupted.

Some genes downregulated by cAMP caused by the disease increase the expression of a cAMP dependent protein kinase. This seems to be localized in the nucleus and translocate to the nucleus, such as cAMP response element binding proteins. The transcription factor heterodimer named CREB, in the phase of osteoblast differentiation and osteoblastic differentiation in transgenic mice is increased in FD.⁴³ It has been suggested that this factor is involved in osteoblast abnormal differentiation.

In abnormally differentiated cells, IL-6 appears to be involved in the mechanism⁴⁵, with IL-6 permitting the FD lesion. PDGF-B has been suggested to be involved in activation. The level of IL-6 can account for the increased bone mass in oral contraceptives.⁴⁶

These biological processes

In treatment

So far, the only therapeutic preventive measures are the management of the disease and the management of the disease. It has been tried in a few cases, but no results have been observed. No randomized controlled trials have been published.

What is new, however, is the use of bisphosphonates, to treat the increased bone mass. In patients who were treated with bisphosphonates, the results have been published and

optic nerve compression, been available, high-dose and results.

undertaken using biochemical such as plain X-rays, CT, to study the severity of a e other lesions.

ase and the response to bone alkaline phosphatase e elevated in about 75% of activity of the disease. The er. In any one patient, SAP s activity of the disease.²⁸ he C-telopeptide of type I d in patients with FD.³⁰ small number of patients, their sensitivity in assessing st, urinary CTX levels are after treatment with the

n the diagnosis is made, in ptake in dysplastic lesions, ease. CT scanning is often or thinning of cortices that cal relevance of the altered the exceptional malignant

be helpful in assessing the increase in the bone mineral atment.^{33,34}

utative activation of protein us tissues taken from MAS at position 201 by his or cys.

which can be detected in varying amounts. It has been suggested that the severity of the disease is proportional to the abundance of the mutation.³⁷ In each tissue, the mutated gene co-exists with the normal gene as a mosaic, and the presence of normal cells is compulsory for the viability of the mutated cells.³⁸ These mutations are found in all hyperplastic or adenomatous endocrine tissues, in café-au-lait spots³⁹, in non-endocrine tissues and in bone^{40,41}, while other tissues are normal. In isolated FD of bone, the dysplastic process is highly likely to result from the same somatic mutation as in MAS, but at a later time in development, resulting in a limited distribution of the mutant cells.⁴¹

The cells present in FD are poorly differentiated osteoblasts with an increased proliferation rate, but they express markers of osteoblastic differentiation such as alkaline phosphatase and OC. In these cells, regulation of normal differentiation is disrupted.

Some genes downstream in the signalling cascade may be affected by the elevation of cAMP caused by the activation of Gs α protein in osteoprogenitor cells. Gs α protein increases the expression of *c-fos*⁴² and other oncogenes through the activation of cAMP-dependent protein kinase (PKA). The increased expression of the product of *c-fos*, Fos, seems to be localized to the osteoblastic precursors. The catalytic subunits of PKA translocate to the nucleus and phosphorylate cAMP-responsive transcription factors such as cAMP response element binding protein (CREB) and the related CREM proteins. The transcription of *c-fos* is then activated, Fos binding with Jun to form a heterodimer named AP-1. AP-1 complexes are highly expressed in the proliferative phase of osteoblast development and can suppress the expression of late markers of osteoblastic differentiation, such as OC. The consequence of the overexpression of Fos in transgenic mice is an abnormal bone remodelling and bone lesions reminiscent of FD.⁴³ It has been suggested that the increased cAMP level could downregulate another factor involved in osteoblast differentiation, CBFA-1, thus contributing to the pattern of abnormal differentiation.⁴⁴

In abnormally differentiated osteoblasts in FD lesions, the secretion of interleukin (IL)-6 appears to be increased as a result of Gs activation, by a cAMP-dependent mechanism⁴⁵, with a consequential activation of the surrounding osteoclasts, thus permitting the FD lesion to expand. The beta-chain of platelet-derived-growth-factor (PDGF-B) has been shown to be increased in FD and could be important for osteoclast activation. The level of sex steroid receptors in FD osteoblasts is elevated and could account for the increased aggressiveness of FD during puberty, pregnancy or the use of oral contraceptives.^{46,47}

These biological points are summarized in Figure 3.

In treatment

So far, the only treatment for FD has been orthopaedic surgery, consisting of preventive measures (curettage, bone grafting and the internal fixation of long bones) and the management of fractures. Calcitonin, mithramycin and etidronate have been tried in a few cases, with poor results. Spontaneous improvement has never been observed. No randomized controlled trial has been undertaken to study these treatments.

What is new, however, is the use of a second-generation bisphosphonate, pamidronate, to treat the increased osteoclastic resorption of FD, as in Paget's disease. The first patients were treated 10 years ago in our department, and several sets of results have been published concerning the first 9, 20 and 28 patients.³⁰⁻³² Adult patients receive

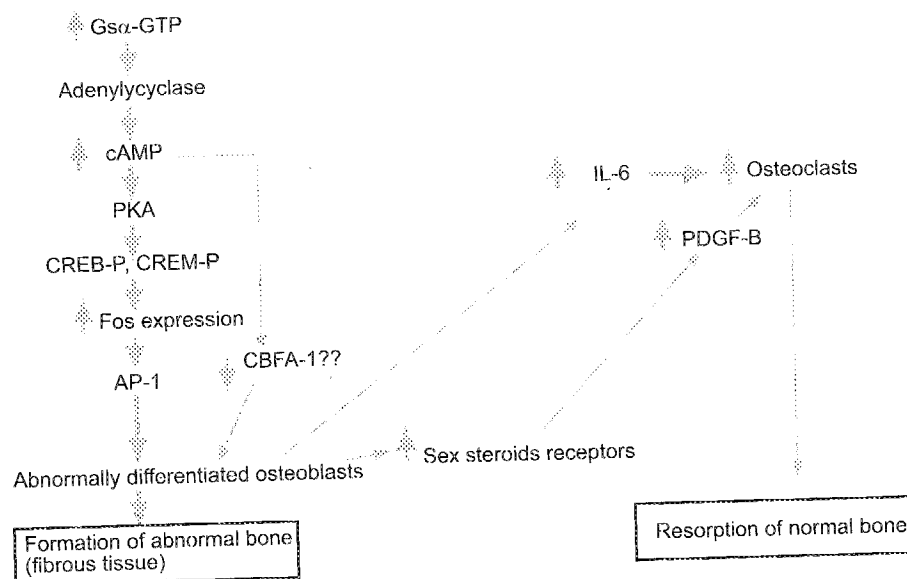

Figure 3. Possible pathophysiological mechanisms involved in fibrous dysplasia of bone.

180 mg intravenous pamidronate (60 mg per day for 3 days) every 6 months for a minimum of 2 years. After that, they are often treated once a year, according to their response to the treatment. Patients receive a daily supplementation with calcium (1 g per day) and vitamin D (800 IU per day) in order to avoid secondary hyperparathyroidism. The effects of intravenous pamidronate have been assessed in several ways: in clinics, biologically and using X-rays. Intravenous pamidronate markedly decreases bone pain without the early development of drug resistance. When patients with a relapse of pain were re-treated, a new positive response was obtained in all but one patient (who had been treated for 8 years with good results at the time when resistance to treatment developed).

Bone remodelling is significantly reduced, as shown by markers of bone remodelling (alkaline phosphatase and CTX). A trend towards secondary hyperparathyroidism has been observed in the first patients, showing that the use of calcium and vitamin D supplementation should be checked.

A refilling of osteolytic areas with cortical thickening has been observed in about 50% of treated patients (Figures 4 and 5). This effect is sometimes striking, and at least 18 months are needed to observe it. No predictive factor for the radiographic response (for example, sex, age, bone markers or number of sites) has been found. These findings suggest an increase in bone strength, with perhaps a decrease in the risk of fracture. Absorptiometry has confirmed these findings by a rapid and significant increase in bone mineral density at the involved sites.^{33,34} Two other bisphosphonates have been tried in fewer than 10 patients: olpadronate (S Papapoulos, personal communication, 1998) and alendronate in a woman with McCune-Albright syndrome³³, with very good results.

Children or adolescents can also be treated, but intravenous pamidronate must be used cautiously during growth. These patients can receive 1 mg/kg per day over 3 days in every 6 months. The improvement is similar to that seen in adults. It may be more

Figure 4. Radiographic response to intravenous pamidronate.

efficacious to subsequent fracture.

Treatment of osteopathies is often noticed. Three of them involving the ribs contributed to his further course.

Only open surgery for heterogeneous FD is a rare disease. Randomized trials

MANAGEMENT

To confirm

Making the diagnosis. Radiological changes



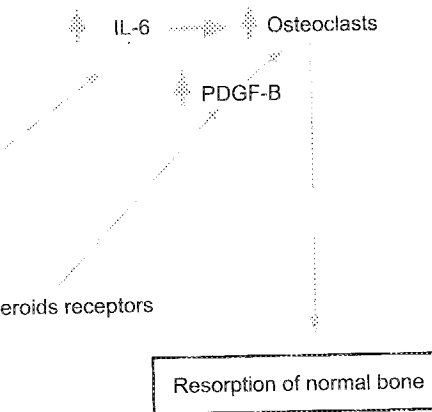

isms involved in fibrous dysplasia of bone.

er day for 3 days) every 6 months for a
 en treated once a year, according to their
 ve a daily supplementation with calcium
 day) in order to avoid secondary hyper-
 pamidronate have been assessed in several
 -rays. Intravenous pamidronate markedly
 lopment of drug resistance. When patients
 w positive response was obtained in all but
 years with good results at the time when

, as shown by markers of bone remodelling
 towards secondary hyperparathyroidism has
 ng that the use of calcium and vitamin D

ical thickening has been observed in about
 his effect is sometimes striking, and at least
 o predictive factor for the radiographic
 rkers or number of sites) has been found.
 e strength, with perhaps a decrease in the
 ned these findings by a rapid and significant
 olved sites.^{33,34} Two other bisphosphonates:
 olpadronate (S Papapoulos, personal
 in a woman with McCune-Albright

ated, but intravenous pamidronate must be
 nts can receive 1 mg/kg per day over 3 days
 milar to that seen in adults. It may be more



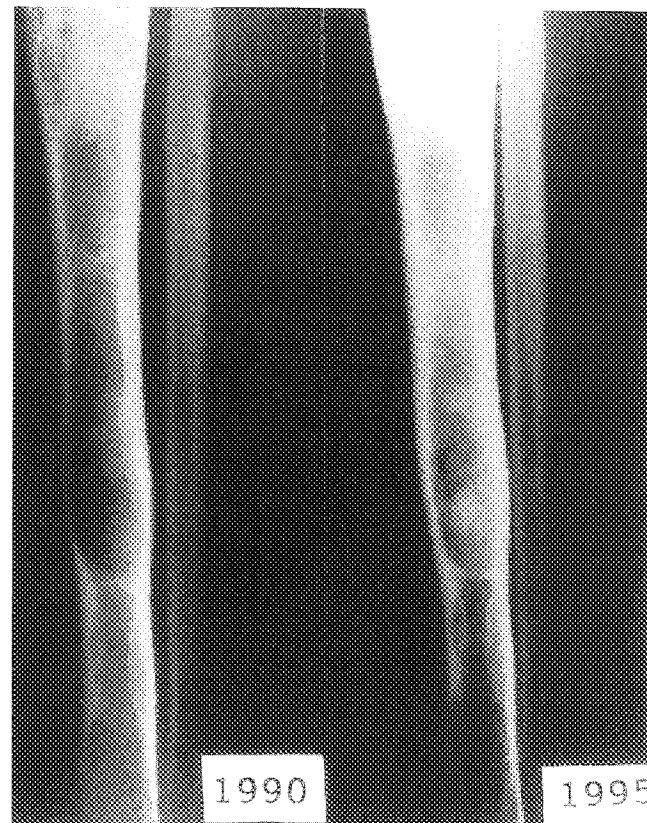

Figure 4. Radiological appearance of a tibia before and after 5 years of treatment with intravenous pamidronate.

efficacious to treat young patients to limit the worsening of lesions, thus decreasing the subsequent fracture risk.

Treatment with intravenous pamidronate is well tolerated, as in malignant osteopathies and Paget's disease. Transient fever or an increase in bone pain may be noticed. Three cases of localized mineralization defect have been observed, one of them involving a 13-year-old boy³⁰ with hypophosphataemia, which probably contributed to his mineralization defect. In these three patients, it was possible to resume further courses of pamidronate without any problem.

Only open studies have been published. Nevertheless, bone lesions are highly heterogeneous, and thus assessment criteria are very difficult to standardize. In addition, FD is a rare disease. Therefore, it does not currently seem to be possible to carry out a randomized trial. Furthermore, no spontaneous improvement has been described.

MANAGEMENT OF FD

To confirm the diagnosis

Making the diagnosis of FD is often easy for patients with polyostotic FD or MAS. Radiological criteria are generally sufficient, and the use of bone biopsy is exceptional.

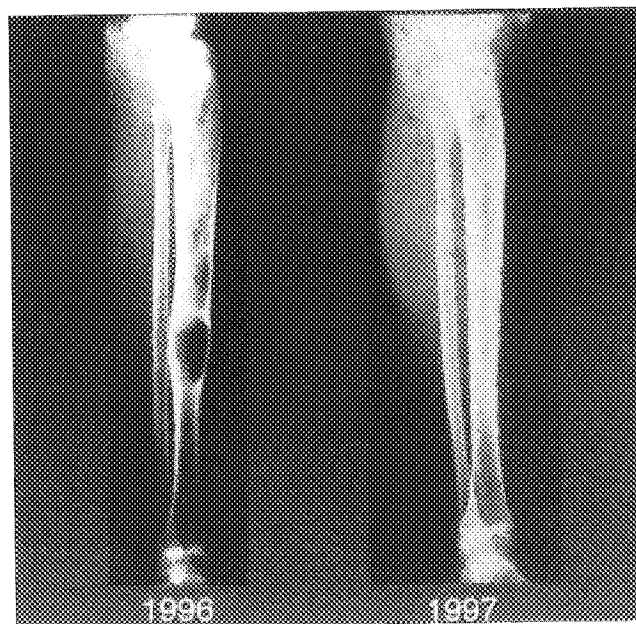

Figure 5. X-ray of a tibia before and after 18 months of treatment with intravenous pamidronate in a 16-year-old boy.

For patients with monostotic FD, the diagnosis of several bone tumours can be evoked. Thus, the history, clinical symptoms, and biochemical and radiological features have to be carefully studied to reach a diagnosis. When the diagnosis is dubious, a bone biopsy is indicated, providing it is not too risky.

To look for other sites

Bone scanning is necessary to discover all the sites of FD in an individual. X-rays of all the involved sites have to be taken.

To establish prognosis

FD is commonly asymptomatic, diagnosis being made from X-rays requested for another reason. Is it then worth treating all patients, or is it better to treat only patients with complications of the disease (pain, deformation, fractures or nerve compression)? In our opinion, it seems reasonable to treat not only symptomatic FD, but also sites at risk of complications, i.e. when there is a clear risk of fracture (for example, a femoral lytic lesion), when there is a high risk of nerve compression (craniofacial sites) and when the occurrence of secondary osteoarthritis is possible (osteoarthritis of the hip secondary to FD of the femur), as in Paget's disease. There is no randomized controlled trial studying this aspect.

Medical treatment in practice

Patients usually receive a course of 180 mg intravenous pamidronate over 3 days every 6 months. It is recommended that this treatment be continued for at least 2 years.

Later on
vitamin
order to

Ortho

Patients
generally
bone de
process
risk of f
neck.

SUM

Clinical

FD of b
can, ho
polyoste
dysfunc
lact spe
transfor

Key poin

Diagnos
should
Prognos
be used

Pathophy

The und
past 10
the Gsc
increas
woven
which i
such as

Key poin

In the p
results
This tre

Later on, courses can be delivered once a year. Patients should also receive calcium and vitamin D supplements. Hypophosphataemia must be corrected in MAS patients in order to avoid osteomalacia.

Orthopaedic treatment

Patients presenting with fractures generally require surgery. Internal fixation is generally performed, and cortical bone grafts are sometimes used to fill important bone defects. Cancellous bone grafts, which are prone to resorption by the dysplastic process, are not recommended. Preventative surgical measures are necessary when the risk of fracture is very high, for example in a large lytic lesion occupying the femoral neck.

SUMMARY

Clinical key points

FD of bone is a disease underlying bone deformities, pain and fractures. Many patients can, however, be asymptomatic. FD can be monostotic (involving one bone) or polyostotic (involving several bones), some patients presenting with endocrine dysfunction (usually precocious puberty) and cutaneous hyperpigmentation (café-au-lait spots). Some complications, for example nerve compression and malignant transformation, are exceptional.

Key points in diagnosis

Diagnosis relies on X-ray examination and sometimes on pathology, but bone biopsy should be avoided whenever possible because of the risk of iatrogenic fracture. Prognosis is assessed by X-rays and markers of bone remodelling, and CT scanning can be used to assess the risk of fracture.

Pathophysiological key points

The understanding of the pathophysiology of FD has been significantly improved in the past 10 years. It is now recognized that FD is caused by a somatic activating mutation of the *Gsα* subunit, resulting in osteoblast differentiation abnormalities arising from an increase in cAMP concentration. These osteoblasts produce abnormal fibrous and woven bone. There is also an IL-6-induced increased osteoclastic bone resorption, which is the rationale for treating these patients with potent anti-resorptive agents such as bisphosphonates.

Key points in treatment

In the past 10 years, the bisphosphonate pamidronate has been used in FD, with good results in terms of pain and, in about 50% of patients, the refilling of osteolytic lesions. This treatment is well tolerated.

Practice points

- clinical features of FD are pain, which is sometimes pseudo-inflammatory, bone deformities and fractures
- the radiological characteristics of FD are diverse and depend on the proportion of bone and fibrous tissue in a lesion. Typical lesions appear to extend from the medulla to the cortex and are fibrous or cystic in nature. These lesions generally thin the surrounding cortical bone
- prognosis in patients with FD can be evaluated using biochemical markers of bone turnover and various imaging techniques, such as plain X-rays, CT, MRI and bone scanning. These techniques allow the clinician to study the severity of a lesion, its regional consequences and the number of other possible lesions
- the different steps of practical management are:
 - confirming the diagnosis
 - searching for other sites
 - establishing the prognosis
 - prescribing medical treatment when it is necessary

Research agenda

- discovery of the aetiology of the somatic mutations causing FD may allow prevention during pregnancy
- a further understanding of the abnormalities occurring in the differentiation of osteoblasts is necessary in order to improve the treatment of FD
- studies aimed at determining the optimal regimen of bisphosphonates are needed; these should be randomized controlled trials

REFERENCES

1. Lichtenstein L & Jaffé HL. Fibrous dysplasia of bone. *Archives of Pathology* 1942; **33**: 777–816.
2. Coley B. *Neoplasms of Bone and Related Conditions*, vol. 1. New York: Paul Hoeber, 1960.
3. Henry A. Monostotic fibrous dysplasia. *Journal of Bone and Joint Surgery* 1969; **51B**: 300–306.
- * 4. Harris WH, Dudley HR & Barry RJ. The natural history of fibrous dysplasia. *Journal of Bone and Joint Surgery* 1962; **44A**: 207–233.
5. Mohammadi-Araghi H & Haery C. Fibro-osseous lesions of craniofacial bones. *Radiologic Clinics of North America* 1993; **31**: 121–134.
6. Lucas E, Sundaram M & Boccini T. Radiological case study: polyostotic fibrous dysplasia. *Orthopedics* 1995; **18**: 311–313.
7. McCune DJ. Osteitis fibrosa cystica: the case of a nine year old girl who also exhibits precocious puberty, multiple pigmentation of the skin and hyperthyroidism. *American Journal of Diseases of Children* 1936; **52**: 743–744.
8. Albright F, Butler AM, Hampton AO & Smith P. Syndrome characterized by osteitis fibrosa disseminata, areas of pigmentation and endocrine dysfunction, with precocious puberty in females. *New England Journal of Medicine* 1937; **216**: 727–746.
9. Happle R. The McCune–Albright syndrome: a lethal gene surviving by mosaicism. *Clinical Genetics* 1986; **29**: 321–324.
10. Pritchard JE. Fibrous dysplasia of bone. *American Journal of Medical Sciences* 1951; **22**: 313–332.
11. Aarskog G & Tveraas E. Albright syndrome following adrenalectomy for Cushing's syndrome in infancy. *Journal of Pediatrics* 1968; **73**: 89–96.

12. Shwin...
1993; ...
13. Schen...
the M...
Journal...
14. Mazab...
Rhuma...
15. Mend...
dysplas...
16. Daffne...
Americ...
17. Fisher...
Assisted...
18. Utz JA...
Tomog...
19. Greco...
cartilag...
20. Riminu...
Americ...
- *21. Riminu...
activati...
Patholog...
22. Dorfma...
protube...
23. Schwart...
Medical...
24. Huvo...
Joint Sur...
25. Yabut S...
and revi...
- *26. Ruggier...
27. Simpson...
sarcoma...
28. Lichtens...
29. Van Ho...
- cases. M...
- *30. Liens D...
bone. L...
- *31. Chapurlat...
fibrous d...
32. Chapurlat...
treated i...
33. Weinstei...
- bone de...
34. Chapurlat...
Edition)...
35. Schenke...
McCune...
Pediatric...
- *36. Weinstei...
McCune...
37. Stanton...
mineraliz...
and Mine...
- *38. Bianco P...
immunoc...
cells. Jour...
39. Schwindi...
α subunit...
the Nation...

Key points

which is sometimes pseudo-inflammatory,

are diverse and depend on the proportion
Typical lesions appear to extend from the
or cystic in nature. These lesions generally

evaluated using biochemical markers of
techniques, such as plain X-rays, CT, MRI
allow the clinician to study the severity of
and the number of other possible lesions
management are:

when it is necessary

Research agenda

omatic mutations causing FD may
y

ormalities occurring in the differentiation
to improve the treatment of FD

optimal regimen of bisphosphonates are
d controlled trials

bone. *Archives of Pathology* 1942; **33**: 777-816.

ns, vol. 1. New York: Paul Hoeber, 1960.

of Bone and Joint Surgery 1969; **51B**: 300-306.

ral history of fibrous dysplasia. *Journal of Bone and Joint*

us lesions of craniofacial bones. *Radiologic Clinics of North*

case study: polyostotic fibrous dysplasia. *Orthopedics* 1995;

a nine year old girl who also exhibits precocious puberty,
roidism. *American Journal of Diseases of Children* 1936; **52**:

P. Syndrome characterized by osteitis fibrosa disseminata,
tion, with precocious puberty in females. *New England*

lethal gene surviving by mosaicism. *Clinical Genetics* 1986;

an *Journal of Medical Sciences* 1951; **22**: 313-332.

the following adrenalectomy for Cushing's syndrome in

12. Shwindinger WF & Levine MA. McCune-Albright syndrome. *Trends in Endocrinology and Metabolism* 1993; **4**: 238-242.
13. Schenker A, Weinstein LS, Moran LS et al. Severe endocrine and non endocrine manifestations of the McCune-Albright syndrome associated with activating mutations of stimulatory G protein G_s . *Journal of Pediatrics* 1993; **123**: 509-518.
14. Mazabraud A & Girard J. Un cas particulier de dysplasie de localisations osseuses et tendineuses. *Revue du Rhumatisme* 1957; **34**: 652-659.
15. Mendelsohn DB, Hertzanu Y, Cohen M & Lello G. Computed tomography of craniofacial fibrous dysplasia. *Journal of Computed Assisted Tomography* 1984; **8**: 1062.
16. Daffner RH, Kirks DR, Gehweiler JA & Heaston DK. Computed tomography of fibrous dysplasia. *American Journal of Roentgenology* 1982; **8**: 939-943.
17. Fisher AJ, Totty WG & Kyriakos M. MR appearance of cystic fibrous dysplasia. *Journal of Computed Assisted Tomography* 1994; **18**: 315-318.
18. Utz JA, Kransdorf MJ, Jelinek JS et al. MR appearance of fibrous dysplasia. *Journal of Computed Assisted Tomography* 1989; **13**: 845-851.
19. Greco MA & Steiner GC. Ultrastructure of fibrous dysplasia of bone: a study of its fibrous, osseous, and cartilaginous components. *Ultrastructural Pathology* 1986; **10**: 55-66.
20. Riminucci M, Fisher LW, Shenker A et al. Fibrous dysplasia of bone and the McCune-Albright syndrome. *American Journal of Pathology* 1997; **151**: 1587-1600.
- *21. Riminucci M, Liu B, Corsi A et al. The histopathology of fibrous dysplasia of bone in patients with activating mutations of the $Gs\alpha$ gene: site-specific patterns and recurrent histological hallmarks. *Journal of Pathology* 1999; **187**: 249-258.
22. Dorfman HD, Ishida T & Tsuneyoshi M. Exophytic variant of fibrous dysplasia (fibrous dysplasia protuberans). *Human Pathology* 1994; **25**: 1234-1237.
23. Schwartz DT & Alpert M. The malignant transformation of fibrous dysplasia. *American Journal of the Medical Sciences* 1964; **247**: 1-20.
24. Huvas AG, Higinbotham NL & Miller TR. Bone sarcomas arising in fibrous dysplasia. *Journal of Bone and Joint Surgery* 1972; **54A**: 1047-1056.
25. Yabut SM, Kenan S, Sissons HA & Lewis MM. Malignant transformation of fibrous dysplasia: a case report and review of the literature. *Clinical Orthopedics and Related Research* 1988; **228**: 281-289.
- *26. Ruggieri P, Sim FH, Bond JR & Unni KK. Malignancies in fibrous dysplasia. *Cancer* 1994; **73**: 1411-1424.
27. Simpson AH, Creasy TS, Williamson DM et al. Cystic degeneration of fibrous dysplasia masquerading as a sarcoma. *Journal of Bone and Joint Surgery* 1989; **71B**: 434-436.
28. Lichtenstein L. Polyostotic fibrous dysplasia. *Archives of Surgery* 1938; **36**: 874-898.
29. Van Horn PE, Dahlin DC & Bickel WH. Fibrous dysplasia: clinical pathologic study of orthopedic surgical cases. *Mayo Clinic Proceedings* 1963; **38**: 175-189.
- *30. Liens D, Delmas PD & Meunier PJ. Long-term effects of intravenous pamidronate in fibrous dysplasia of bone. *Lancet* 1994; **343**: 953-954.
- *31. Chapurlat RD, Delmas PD, Liens D & Meunier PJ. Long-term effects of intravenous pamidronate in fibrous dysplasia of bone. *Journal of Bone and Mineral Research* 1997; **12**: 1746-1752.
32. Chapurlat RD, Delmas PD & Meunier PJ. Extended follow-up of patients with fibrous dysplasia of bone treated with pamidronate. *Bone* 1998; **22**: 56S.
33. Weinstein RS. Long-term aminobisphosphonate treatment of fibrous dysplasia: spectacular increase in bone density. *Journal of Bone and Mineral Research* 1997; **12**: 1314-1315.
34. Chapurlat R & Meunier PJ. The non surgical treatment of fibrous dysplasia. *Revue du Rhumatisme (English Edition)* 1999; **66**: 1-3.
35. Schenker A, Weinstein LS, Moran A et al. Severe endocrine and nonendocrine manifestations of the McCune-Albright syndrome associated with activating mutations of the stimulatory G protein. *Journal of Pediatrics* 1993; **123**: 509-518.
- *36. Weinstein LS, Shenker A, Gejman PV et al. Activating mutations of the stimulatory G protein in the McCune-Albright syndrome. *New England Journal of Medicine* 1991; **325**: 1688-1695.
37. Stanton RP, Hobson GM, Montgomery BE et al. Glucocorticoids decrease interleukin-6 levels and induce mineralization of cultured osteogenic cells from children with fibrous dysplasia patients. *Journal of Bone and Mineral Research* 1999; **14**: 1104-1114.
- *38. Bianco P, Kuznetsov SA, Riminucci M et al. Reproduction of human fibrous dysplasia of bone in immunocompromised mice by transplanted mosaics of normal and $Gs\alpha$ -mutated skeletal progenitor cells. *Journal of Clinical Investigation* 1998; **101**: 1737-1744.
39. Shwindinger WF, Francomano CA & Levine MA. Identification of a mutation in the gene encoding the α subunit of the stimulatory G protein of adenylylcyclase in McCune-Albright syndrome. *Proceedings of the National Academy of Sciences of the USA* 1992; **89**: 5152-5156.

40. Shenker A, Weinstein LS, Sweet DE & Spiegel AM. An activating *Gsx* mutation is present in fibrous dysplasia of bone in the McCune-Albright syndrome. *Journal of Clinical Endocrinology and Metabolism* 1994; **79**: 750-755.
- *41. Shenker A, Chanson P, Weinstein LS et al. Osteoblastic cells derived from isolated lesions of fibrous dysplasia contain somatic activating mutations of the *Gsx* gene. *Human Molecular Genetics* 1995; **4**: 1675-1676.
- *42. Candelieri GA, Glorieux FH, Prud'homme J & Saint-Arnaud R. Increased expression of the *c-fos* proto-oncogene in bone from patients with fibrous dysplasia. *New England Journal of Medicine* 1995; **332**: 1546-1551.
43. Rüther U, Garber C, Komitowski D et al. Deregulated *c-fos* expression interferes with normal bone development in transgenic mice. *Nature* 1987; **325**: 412-416.
44. Olsen BJ. A rare disorder, yes; an unimportant one, never. *Journal of Clinical Investigation* 1998; **101**: 1545-1546.
- *45. Yamamoto K, Ozono K, Kasayama S et al. Increased IL-6 production by cells isolated from the fibrous bone dysplasia tissues in patients with McCune-Albright syndrome. *Journal of Clinical Investigation* 1996; **98**: 30-35.
46. Kaplan FS, Fallon MD, Boden SD et al. Estrogen receptors in bone in a patient with polyostotic fibrous dysplasia (McCune-Albright syndrome). *New England Journal of Medicine* 1988; **319**: 421-425.
47. Stevens-Simon C, Stewart J, Nakashima II & White M. Exacerbation of fibrous dysplasia associated with an adolescent pregnancy. *Journal of Adolescent Health* 1991; **12**: 403-405.

Osteonecrosis is a specific disease leading to death. The most common tissue disorder is the most common of the small bone disorders. Imaging, however, is the initial step in the localization of the disease and non-surgical treatment of the head osteonecrosis. There is a high risk of failure of the evidence-based

Key words:
imaging.

Osteonecrosis (osteonecrosis) is a condition (disease) of the bone. The aetiology of the disease is sickle-cell disease, corticosteroid therapy, and forms are also known. It has a multifactorial aetiology. Idiopathic ON, probably

EPIDEMIOLOGY

There are few cases detected and traumatic ON by alcohol abuse is less frequent.