

# NIH RELAIS Document Delivery

NIH-10082247

NIH -- W1 PA962NL

PAMELA GEHRON ROBEY  
CSDB/NIDR/NIH Bldng 30 Rm 228  
30 CONVENT DRIVE MSC 4320  
BETHESDA, MD 20892

ATTN:	SUBMITTED:	2001-12-03 15:04:37
PHONE: 301-496-4563	PRINTED:	2001-12-04 13:07:56
FAX: 301-402-0824	REQUEST NO.:	NIH-10082247
E-MAIL:	SENT VIA:	LOAN DOC 5178556

NIH	Fiche to Paper	Journal
TITLE:	PATHOLOGY INTERNATIONAL	
PUBLISHER/PLACE:	Blackwell Scientific Publications For Th Carlton South	
VOLUME/ISSUE/PAGES:	1995 Feb;45(2):165-71 165-71	
DATE:	1995	
AUTHOR OF ARTICLE:	Aoki T; Kouho H; Hisaoka M; Hashimoto H; Nakata H; Sakai A	
TITLE OF ARTICLE:	Intramuscular myxoma with fibrous dysplasia: a rep	
ISSN:	1320-5463	
OTHER NOS/LETTERS:	Library reports holding volume or year 9431380 7742929	
SOURCE:	PubMed	
CALL NUMBER:	W1 PA962NL	
REQUESTER INFO:	AB424	
DELIVERY:	E-mail: probey@DIR.NIDCR.NIH.GOV	
REPLY:	Mail:	

NOTICE: THIS MATERIAL MAY BE PROTECTED BY COPYRIGHT LAW (TITLE 17, U.S. CODE)

-----National-Institutes-of-Health,-Bethesda,-MD-----

## Case Report

# Intramuscular myxoma with fibrous dysplasia: A report of two cases with a review of the literature

Takatoshi Aoki,<sup>1</sup> Hiromi Kouho,<sup>1</sup> Masanori Hisaoka,<sup>1</sup> Hiroshi Hashimoto,<sup>1</sup> Hajime Nakata<sup>2</sup> and Akinori Sakai<sup>3</sup>

Departments of <sup>1</sup>Pathology and Oncology, <sup>2</sup>Radiology and <sup>3</sup>Orthopedic Surgery, School of Medicine, University of Occupational and Environmental Health, Kitakyushu, Japan

Two cases are reported of a rare association of intramuscular myxoma with fibrous dysplasia in a 70 and 40 year old Japanese woman, respectively. One of them had a solitary intramuscular myxoma, and the other patient suffered from two intramuscular tumors that had been initially misdiagnosed as myxoid liposarcoma. Only 24 cases of this kind of association have been recorded in the literature. This association should be taken into consideration to avoid inappropriate treatment, when cases of myxoid soft tissue tumor with a bone lesion are encountered.

**Key words:** fibrous dysplasia, intramuscular myxoma, soft tissue tumor

Since 1926, when Henschen presented a case of osteitis fibrosa with multiple intramuscular myxoma, the association has been sporadically reported.<sup>1-21</sup> The soft tissue myxomas may be misinterpreted as malignant tumors, such as myxoid liposarcoma and myxoid malignant fibrous histiocytoma, because of the multiple, intramuscular, large tumors and the associated bone lesion.

We report here two additional patients with intramuscular myxomas associated with fibrous dysplasia, and analyze their clinicopathologic features with those of 24 cases from the literature.

## CLINICAL SUMMARY

### Case 1

A 70 year old woman having had a bone lesion diagnosed as fibrous dysplasia of the bilateral femurs and pelvic bones at the age of 37 years, noticed a painless mass in the right thigh when she was 67 years old. An X-ray film demonstrated multiple radiolucent areas interpreted as fibrous dysplasia in the bilateral pelvic bones and femurs with portions that had increased in radiodensity due to bone grafting in the bilateral proximal femurs (Fig. 1a). Computed tomography also revealed a well circumscribed, homogeneous low density mass in the right great adductor muscle (Fig. 1b).

Simple excision of the soft tissue tumor was performed. The tumor was located within the muscle and measured 4 × 3.5 × 3 cm in diameter.

Three years later, another painless mass on the anterior aspect of the left thigh was detected and excised. This tumor was located in the rectus femoris muscle, measuring 2 × 3 cm in diameter. The initial diagnosis of the second tumor was metastatic myxoid liposarcoma, although the first one had been correctly diagnosed. The patient had no cutaneous lesions or endocrinopathy.

### Case 2

A 46 year old woman had a painless mass of 2 months duration in the lateral side of the right thigh. An X-ray film demonstrated multiple radiolucent areas throughout the femur and in the right pelvic bones, with a 'ground glass' appearance typical of fibrous dysplasia (Fig. 2a,b). Computed tomography revealed a rounded intramuscular mass with homogeneous

Correspondence: Hiroshi Hashimoto, MD, Department of Pathology and Oncology, School of Medicine, University of Occupational and Environmental Health, 1-1 Iseigaoka, Yahatanishi-ku, Kitakyushu 807, Japan.

Received 27 June 1994. Accepted for publication 12 September 1994.



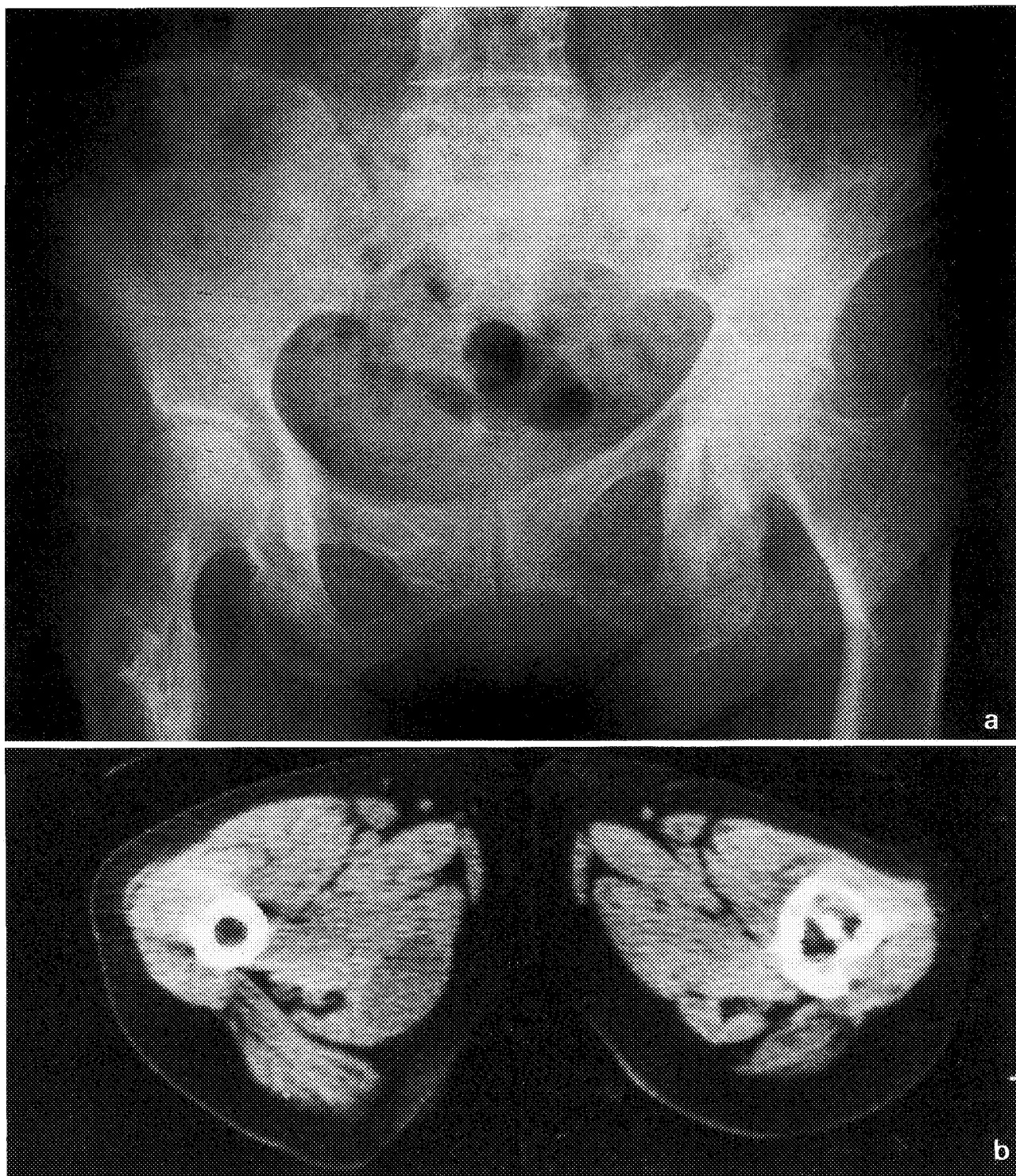

**Figure 1** (a) Multiple radiolucent areas interpreted as fibrous dysplasia in the bilateral proximal femurs and pelvic bones. (b) Computerized tomography reveals a well circumscribed, homogeneous low density mass in the right great adductor muscle.



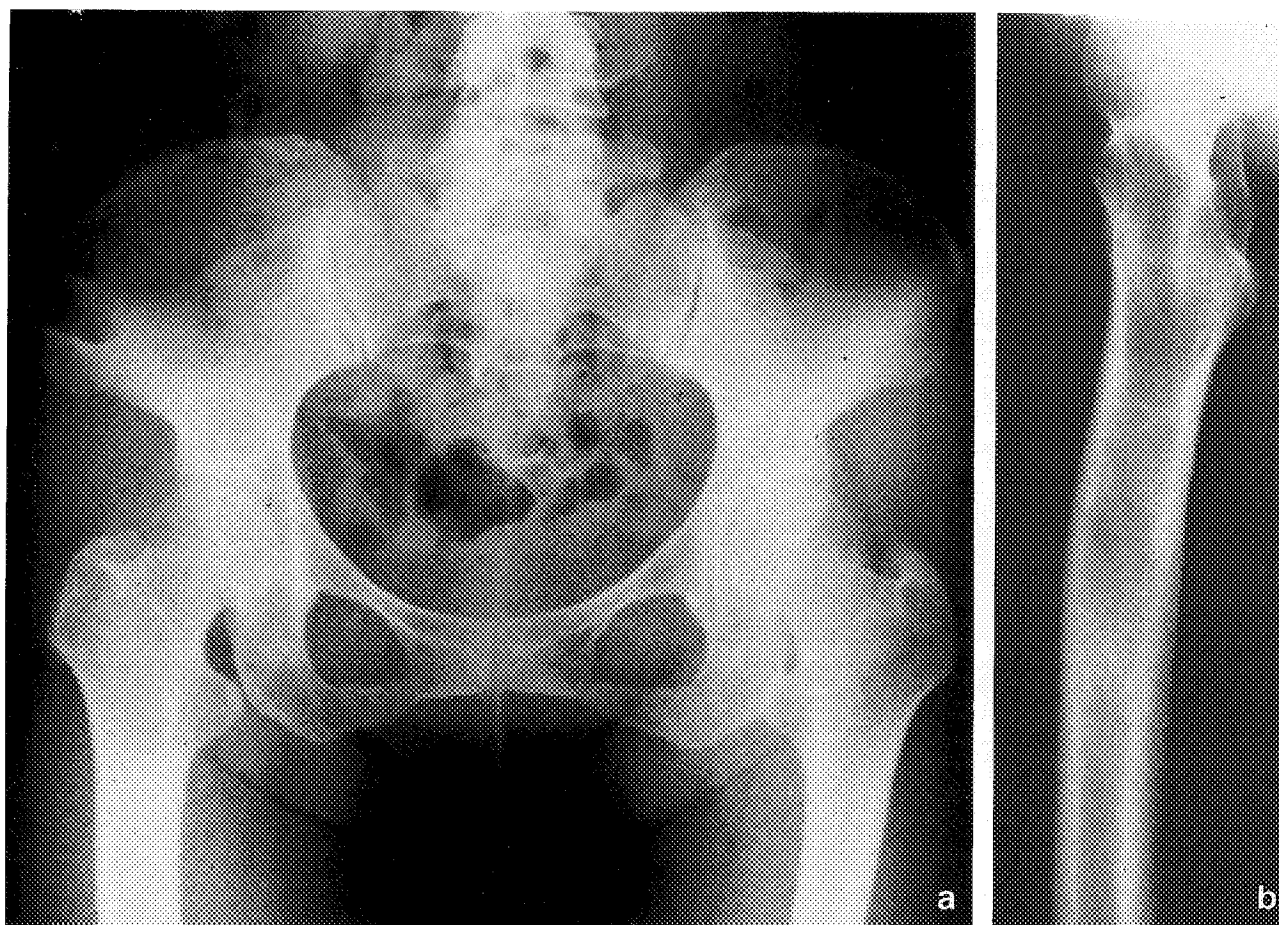

**Figure 2** (a,b) Multiple radiolucent areas throughout the femur and in the right pelvic bones, showing a 'ground glass' appearance typical of fibrous dysplasia.

low density (Fig. 2c), and angiography indicated that the mass was hypovascular. Both axial and coronal magnetic resonance (MR) scans revealed that the mass was homogeneous hypointense to the muscle on T1-weighting and markedly hyperintense and brighter than fat on T2-weighting (Fig. 2d,e). Contrast-enhanced images demonstrated an inhomogeneous increase in signal intensity (Fig. 2f). The pre-operative diagnosis of this recently encountered case was intramuscular myxoma associated with fibrous dysplasia.

The excised tumor located within the vastus lateralis muscle measured  $2.5 \times 3 \times 3$  cm in diameter. The patient was free of skin lesions or endocrinopathy.

#### **PATHOLOGICAL FINDINGS**

All three intramuscular tumors of the thigh in both cases exhibited essentially the same macroscopic and microscopic features.

Grossly, the tumors appeared well-circumscribed but not encapsulated. The cut surfaces were gray-white and had a gelatinous or mucoid appearance.

Histologically, the tumors were made up of a small number of inconspicuous cells embedded in a prominent mucoid matrix. The scattered cells consisted predominantly of spindle, oval or stellate cells with spindle or plump nuclei, many of which were hyperchromatic or pyknotic (Fig. 3). Vascular components were scanty, and no pericapillary cellular aggregates were noted. Mitotic figures of the tumor cells were absent. Surrounding skeletal muscle fibers that merged with the tumors were atrophic and occasionally were split up by an abundant mucoid matrix. The spindle or stellate cells in the tumors were negative with periodic acid-Schiff staining. The shape of these cells often appeared to be determined by the adjacent reticulin fibers. The mucoid material consisted mainly of acid mucopolysaccharides, and was almost completely removed by hyaluronidase digestion. Immunohistochemically, there were no tumor cells with a staining reaction for S-100 protein.



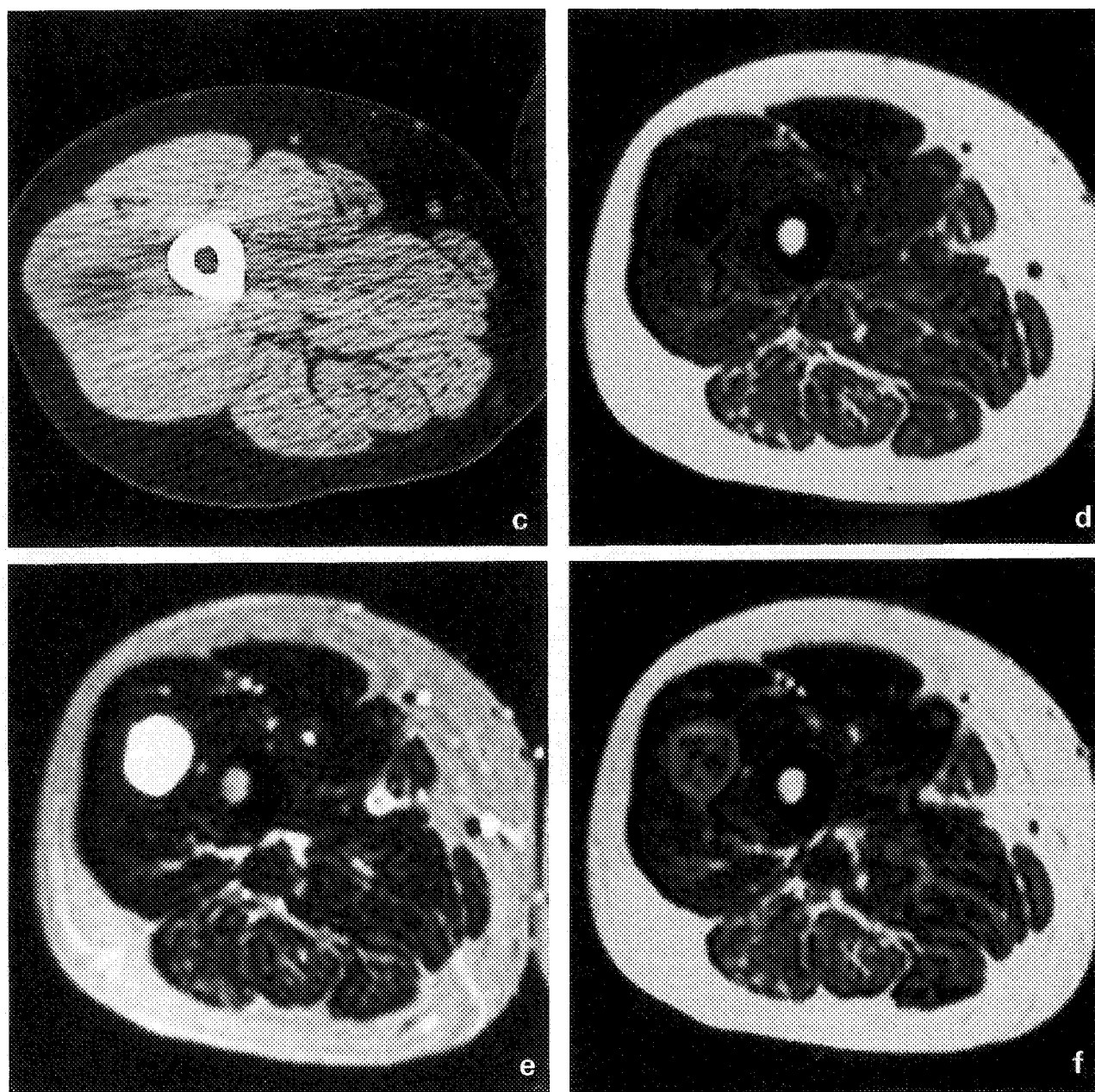

**Figure 2** (c) Computerized tomography reveals a rounded intramuscular mass with homogeneous low density in the right vastus lateralis muscle. (d) Axial magnetic resonance scans demonstrate the mass with homogeneous hypointense to the muscle on T1-weighting and (e) markedly hyperintense, brighter than fat on T2-weighting. (f) Contrast-enhanced images exhibit an inhomogeneous increase in signal intensity.

### DISCUSSION

Intramuscular myxoma is a relatively uncommon benign neoplasm of unknown origin, which has an abundant myxoid matrix as seen in the core of the umbilical cord of the mature fetus.<sup>12</sup>

Henschén presented the first description of the association of soft tissue myxoma with osteitis fibrosa in 1926.<sup>1</sup> To our knowledge, only 24 cases with such an association have been reported in the literature, and these are summarized in Table 1.<sup>1-21</sup> In such cases, several unique points are recognized when we compare them to cases without the associa-





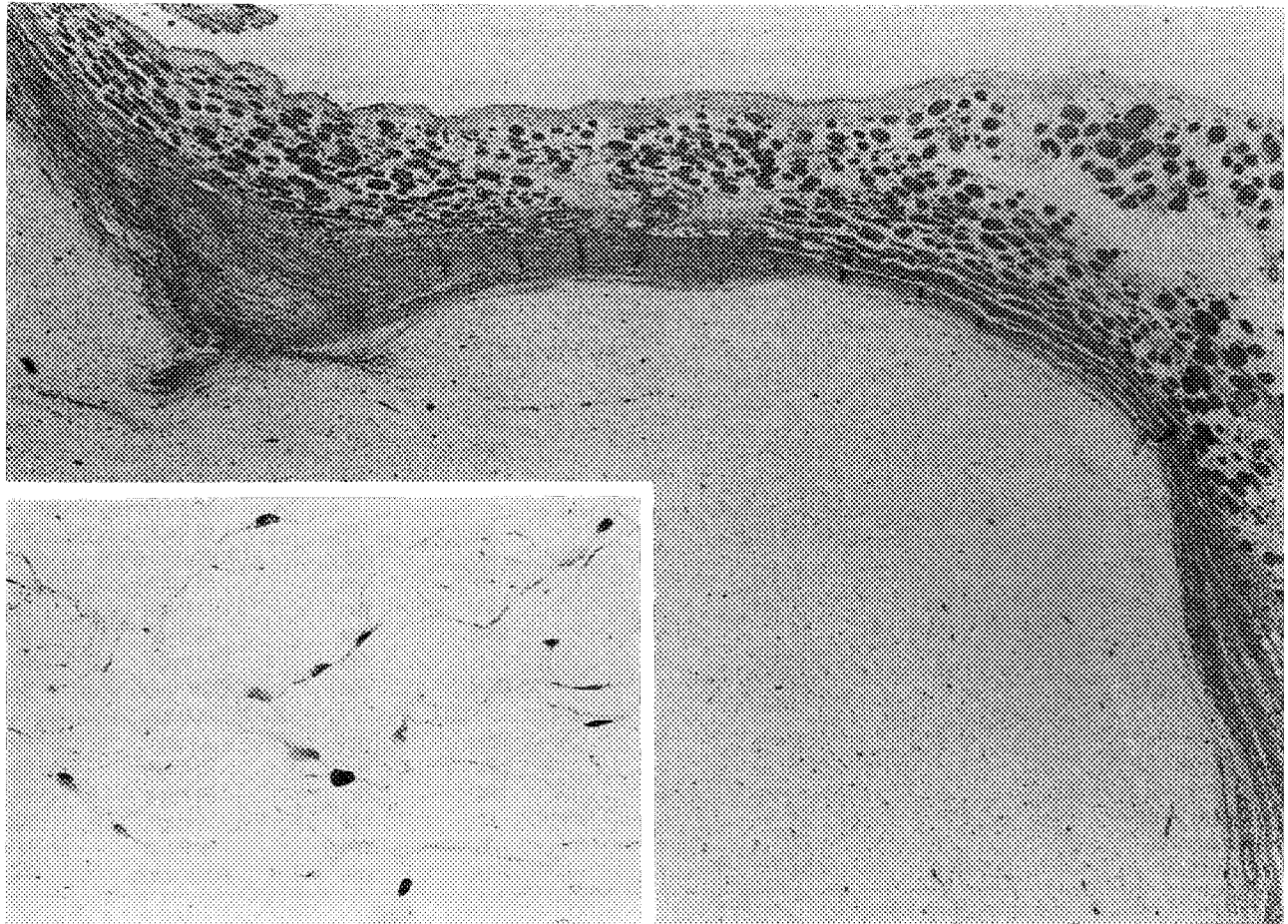

**Figure 3** A low-power view of intramuscular myxoma showing the paucity of both constituent cells and vasculature, and an abundance of mucoid material. Inset: the constituent cells are composed predominantly of spindle, oval or stellate cells with hyperchromatic or pyknotic nuclei.

tion. Generally, the monostotic form of fibrous dysplasia is more common than the polyostotic form, while polyostotic fibrous dysplasia is found often in the cases with the association. Most intramuscular myxomas are solitary, but myxomas associated with fibrous dysplasia often occur as multiple tumors. Furthermore, myxomas in such association tended to be located in the vicinity of the bone lesion. One of our patients also had multiple myxomas with these features. In the 24 reported cases, six were associated with McCune-Albright syndrome.<sup>13</sup> However, no skin lesions or endocrine abnormalities were detected in our patients.

Because of the intramuscular location and large size, intramuscular myxoma may be misdiagnosed as a malignant lesion, particularly as a myxoid liposarcoma. Hypovascularity on the angiogram, a homogeneous appearance with low density determined by computed tomography, and homo-

geneous intensity on both T1- and T2-weighted MR images are helpful in prediction of myxomas.<sup>22-25</sup> Microscopically, unlike myxoid liposarcomas, intramuscular myxomas display hypocellularity with no plexiform capillary network or lipoblasts. Immunohistochemically, S-100 protein, confirmed to be present in the cytoplasm and nuclei of lipoblasts in most liposarcomas as well as Schwann cells,<sup>26</sup> is negative in myxoma cells.<sup>24</sup> Recognition of the distinction between intramuscular myxoma associated with fibrous dysplasia of bone and myxoid liposarcoma or other malignant myxoid lesions, such as myxoid malignant fibrous histiocytoma and extraskeletal myxoid chondrosarcoma, with bone involvements will prevent incorrect diagnosis and inappropriate treatment.

The association of intramuscular myxoma with fibrous dysplasia has been sporadically reported, but the explanation for the association has not been made clear. Wirth *et al.*

**Table 1** Reported cases of intramuscular myxoma associated with skeletal fibrous dysplasia

Authors	Sex	Age when detected (years)		Fibrous dysplasia	Area of involvement		
		Fibrous dysplasia	Myxoma		Polyostotic	Myxoma	Multiple
Henschen (1926) <sup>1</sup>	F	Childhood	66	Rt thigh	Yes	Rt thigh	Yes
Krogus (1928) <sup>2</sup>	F	6	26	Bilat.	Yes	Rt thigh	Yes
Uehlinger (1940) <sup>3</sup>	M	11	67	Bilat.	Yes	Rt thigh	Yes
Braunwarth (1953) <sup>4</sup>	F	Not avail.	55	Lt	No	Lt	Yes
Mazabraud & Girard (1957) <sup>5</sup>	M	22	54	Rt	Yes	Rt	No
Heinemann & Woerth (1958) <sup>6</sup>	M	18	82	Rt	Yes	Rt	Yes
Laporte et al. (1961) <sup>7</sup>	F	12	24	Rt	Yes	Rt	Yes
Lick & Viehweger (1962) <sup>8</sup>	M	18	59	Bilat.	Yes	Rt	Yes
Mazabraud et al. (1967) <sup>9</sup>	F	Infancy	Not given	Rt	Yes	Rt	Yes
Wirth et al. (1971) <sup>10</sup>	M	3	17	Bilat.	Yes	Lt chest and arm	Yes
	M	20	33	Bilat.	Yes	Rt buttock and thigh	Yes
Lejeune et al. (1972) <sup>11</sup>	M	Not given	42	Bilat.	Yes	Rt arm and buttock	Yes
Ireland et al. (1973) <sup>12</sup>	F	Not given	49	Lt	No	Rt arm	Yes
	F	Not given	61	Rt	Yes	Lt thigh	
	F	23	28	Lt	Yes	Rt thigh	Yes
Logel et al. (1976) <sup>13</sup>	F	Childhood	41	Rt	Yes	Lt thigh and groin	Yes
Sedmak et al. (1983) <sup>14</sup>	M	Not given	50	Lt	Yes	Rt trunk	Yes
Witkin et al. (1986) <sup>15</sup>	M	15	41	Bilat.	Yes	Lt thigh	No
Blasier et al. (1986) <sup>16</sup>	F	Not given	57	Lt	Yes	Lt thigh	No
Biagini et al. (1987) <sup>17</sup>	F	10	42	Bilat.	Yes	Lt thigh	Yes
						Bilat. thigh	
Glass-Royal et al. (1989) <sup>18</sup>	M	Not given	33	Bilat.	Yes	Lt thigh	No
Sundaram et al. (1989) <sup>19</sup>	F	Not given	31	Rt	No	Lt arm	No
Gianoutsos et al. (1990) <sup>20</sup>	M	Not given	53	Rt	No	Rt thigh	No
Goger et al. (1993) <sup>21</sup>	F	32	37	Lt	No	Rt thigh	Yes
Present case 1	F	46	46	Rt	Yes	Lt thigh	Yes
case 2	F	37	70	Bilat.	Yes	Rt thigh	No
						Bilat. thigh	Yes

F, female; M, male; Rt, right; Lt, left; Bilat., bilateral.

proposed the concept of a basic metabolic error of both tissues during the initial growth period.<sup>10</sup> Recent molecular studies have suggested that McCune-Albright syndrome is caused by a somatic mutation of the gene encoding the G protein.<sup>27,28</sup> The association may also be related to such a somatic mutation.

#### ACKNOWLEDGMENT

The authors thank S. Ohishi, a naturalized Japanese, for his critical reading of the English in this manuscript.

#### REFERENCES

- Henschen F. Fall von Ostitis Fibrosa mit Tumoren in der umgebenden Muskulatur. *Verh. Dtsch. Ges. Pathol.* 1926; **21**: 93-97.
- Krogus A. Ein Fall von Ostitis fibrosa mit multiplen fibromyxomatösen muskeltumoren. *Acta Chir. Scand.* 1928; **64**: 465-472.
- Uehlinger E. Osteofibrosis deformans juvenilis. (Polyostotische fibrose Dysplasia Jaffe-Lichtenstein.) *Virchows Archiv. A. Pathol. Anat. Histol.* 1940; **306**: 255-298.
- Braunwarth K. Gleichzeitiges Auftreten von fibrosen Dysplasie (Jaffe-Lichtenstein) und extraossalen Fibromyxomen. *Fortschr. Geb. Röntgenstr.* 1953; **78**: 589-594 (English abstract).
- Mazabraud A, Girard J. Un cas particulier de dysplasia localisations osseuses et tendineuses. *Rev. Rhum. Mal. Osteoartic.* 1957; **34**: 652-659.
- Heinemann G, Woerth D. Zur Osteofibrosis deformans juvenilis. *Beitr. Klin. Chir.* 1958; **197**: 327-336 (English abstract).
- Laporte F, Leger H, Malchair G. Le syndrome d'Albright. *J. Chir.* 1961; **82**: 457-475.
- Lick RF, Viehweger G. Ein Beitrag zur Diagnose der fibrosen Dysplasia des Knochensystems. *Fortschr. Geb. Röntgenstr.* 1962; **97**: 33-38 (English abstract).
- Mazabraud A, Semat P, Roze R. A propos de l'association de fibromyxomes des tissus mous a la dysplasia fibreuse des os. *Presse Med.* 1967; **75**: 2223-2228 (English abstract).
- Wirth UA, Leavitt D, Enzingen FM. Multiple intramuscular myxomas: Another extraskelatal manifestation of fibrous dysplasia. *Cancer* 1971; **27**: 1167-1173.
- Lejeune E, Bouvier M, Vauzelle JL et al. Dysplasie fibreuse et myxomes des tissus mous. *Rev. Rhum.* 1972; **39**: 281-288.
- Ireland DCR, Soule EH, Ivins JC. Myxoma of somatic soft tissues: A report of 58 patients, 3 with multiple tumors and fibrous dysplasia of bone. *Mayo Clin. Proc.* 1973; **48**: 401-410.
- Logel RJ. Recurrent intramuscular myxoma associated with Albright's syndrome. *J. Bone Joint Surg.* 1976; **58**: A565-568.

- 14 Sedmak DD, Hart WR, Belhobek GH, Marks KE. Massive intramuscular myxoma associated with fibrous dysplasia of bone. *Cleve. Clin. Q.* 1983; **50**: 469-472.
- 15 Witkin GB, Guilford WB, Siegal GP. Osteogenic sarcoma and soft tissue myxoma in a patient with fibrous dysplasia and hemoglobins J-Baltimore and S. *Clin. Orthop. Relat. Res.* 1986; **209**: 245-252.
- 16 Blasier RD, Ryan JR, Schaldenbrand MR. Multiple myxoma of soft tissue associated with polyostotic fibrous dysplasia. *Clin. Orthop.* 1986; **206**: 211-214.
- 17 Biagini R, Ruggier P, Boriani S, Picci P. The Mazabraud syndrome: Case report and review of literature. *Ital. J. Orthop. Trauma* 1987; **13**: 105-111.
- 18 Glass-Royal MC, Nelson MC, Albert F, Lacck EE, Bogumill GP. Case report 557. *Skeletal Radiol.* 1989; **18**: 392-398.
- 19 Sundaram M, McDonald DJ, Merenca G. Intramuscular myxoma: A rare but important association with fibrous dysplasia of bone. *Am. J. Radiol.* 1989; **153**: 107-108.
- 20 Gianoutsos MP, Thompson JF, Marsden FW. Mazabraud's syndrome: Intramuscular myxoma associated with fibrous dysplasia of bone. *Aust. N.Z. J. Surg.* 1990; **60**: 825-828.
- 21 Goger GA, Nicholas RW. Case report 800. *Skeletal Radiol.* 1993; **22**: 452-455.
- 22 Kindblom L, Stener B, Angervall L. Intramuscular myxoma. *Cancer* 1974; **34**: 1734-1744.
- 23 Ekelund L, Herrlin K, Rydholm A. Computed tomography of intramuscular myxoma. *Skeletal Radiol.* 1982; **9**: 14-16.
- 24 Hashimoto H, Tsuneyoshi M, Daimaru Y, Enjoji M, Shinohara N. Intramuscular myxoma: A clinicopathologic, immunohistochemical, and electron microscopic study. *Cancer* 1986; **58**: 740-747.
- 25 Peterson KK, Renfrew DL, Feddersen RM, Buckwalter JA, El-Khoury GY. Magnetic resonance imaging of myxoid containing tumours. *Skeletal Radiol.* 1991; **20**: 245-250.
- 26 Hashimoto H, Daimaru Y, Enjoji M. S-100 protein distribution in liposarcoma: An immunoperoxidase study with special reference to the distinction of liposarcoma from myxoid malignant fibrous histiocytoma. *Virchows Arch. A. Pathol. Anat. Histopathol.* 1984; **405**: 1-10.
- 27 Weinstein L, Shenker A, Gejman P, Merino M, Friedman E, Spiegel A. Activating mutations of the stimulatory G protein in the McCune-Albright syndrome. *N. Engl. J. Med.* 1991; **325**: 1688-1695.
- 28 Schwindinger W, Francomano C, Levine M. Identification of a mutation in the gene encoding the  $\alpha$  subunit of the stimulatory G protein of adenyl cyclase in McCune-Albright syndrome. *Proc. Natl Acad. Sci. USA* 1992; **89**: 5152-5156.