

Fibrous Dysplasia of the Spine

J. F. C. WRIGHT* and D. J. STOKER

Department of Radiology, Institute of Orthopaedics, Royal National Orthopaedic Hospital, 45-51, Bolsover Street, London W1P 8AQ

Fibrous dysplasia affecting the spine is unusual. A further 11 cases are reported and the radiological features are described. The complications and difficulties with the diagnosis of this condition are discussed.

In 1938, Lichtenstein introduced the concept of polyostotic fibrous dysplasia to describe a number of cases in which the medullary cavities of the involved bones were replaced by fibrous tissue containing primitive bone trabeculae. In a survey of the disorder in 1942, Lichtenstein and Jaffe described such lesions of single or multiple bones with a predominantly unilateral involvement. They also described the association of the more severely

affected cases with abnormal skin pigmentation, precocious puberty, hyperthyroidism and other extra-skeletal abnormalities.

Fibrous dysplasia may affect any bone. Polyostotic lesions are most commonly found in the femur, tibia, pelvis and humerus, monostotic lesions in the femur, tibia, ribs, maxilla and mandible (Gibson and Middlemiss, 1971). Involvement of the vertebral column is uncommon and is usually associated with polyostotic fibrous dysplasia; only six cases of vertebral involvement in the monostotic variety have been reported (Resnick and Lininger, 1984).

This article describes the radiological features of a further nine cases of vertebral involvement in polyostotic fibrous dysplasia and another two cases of the monostotic form.

Table 1 – Radiological appearances and sites of involvement of vertebral lesions in nine patients with polyostotic fibrous dysplasia.

Case no.	Site of involvement	Radiological features
1	Cervical spine	Expansion of the laminae and spinous processes of C1 and C2 with a ground glass appearance.
2	Cervical spine	Expansion of the right transverse process of C7 by a lucent lesion with some apparent internal septation.
3	Cervical spine	Collapse of the body of C2 with expansion of the posterior elements with lucent areas. Possible expansion of the spinous processes of C3 and C5 (Fig. 1).
4	Thoracic spine	Collapse of the right side of the vertebral body of T9 with extrusion of the body anteriorly. Also expansion of the right transverse process of T10 by a lesion with well defined margins and some internal septation probably extending into pedicle (Fig. 2).
5	Lumbar spine	Minor expansion of the body of L2 by a fairly well-defined lucent lesion with an incomplete sclerotic rim (Fig. 3).
6	Lumbar spine	Loss of height antero-inferiorly of the vertebral body of L2. Lucent lesion within body with sclerotic margin and some internal septation. No involvement of posterior elements. The L2-3 disc space is narrow and L3 has remodelled to fill the gap (Fig. 4).
7	Lumbar spine	Well-defined lucent lesion with some expansion of L2 vertebral body and an incomplete sclerotic rim. Possible extension into pedicle.
8	Lumbar spine	Expansion of involved left pedicle of L3 (Fig. 5).
9	Sacral spine	Expansion of right lateral mass of S1 with sclerotic rim and lucent centre (Fig. 6).

*Present address: Royal Marsden Hospital, Downs Road, Sutton, Surrey.

Correspondence to: Dr D. J. Stoker, address as above.

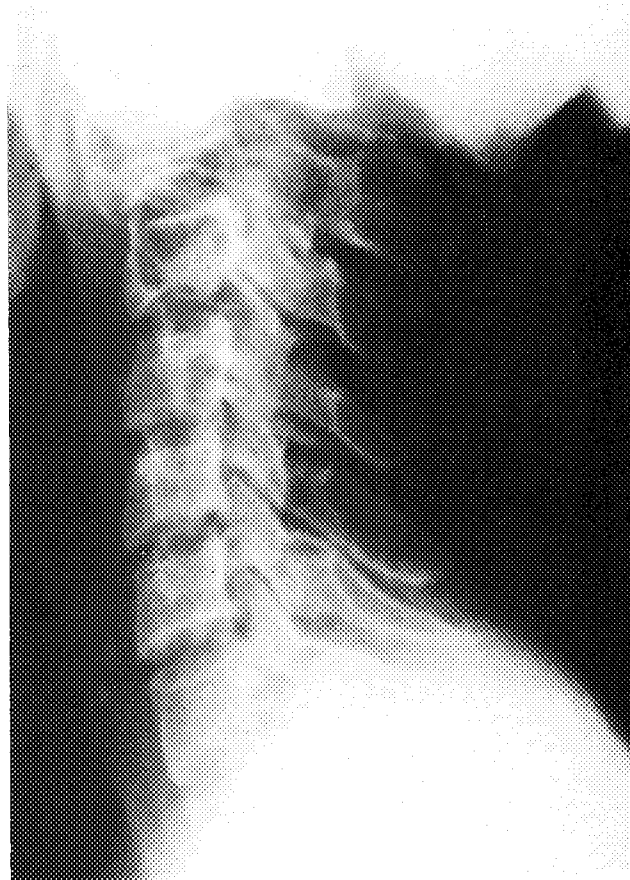

Fig. 1. – Involvement of the body of C2 has resulted in collapse with a localised kyphosis.

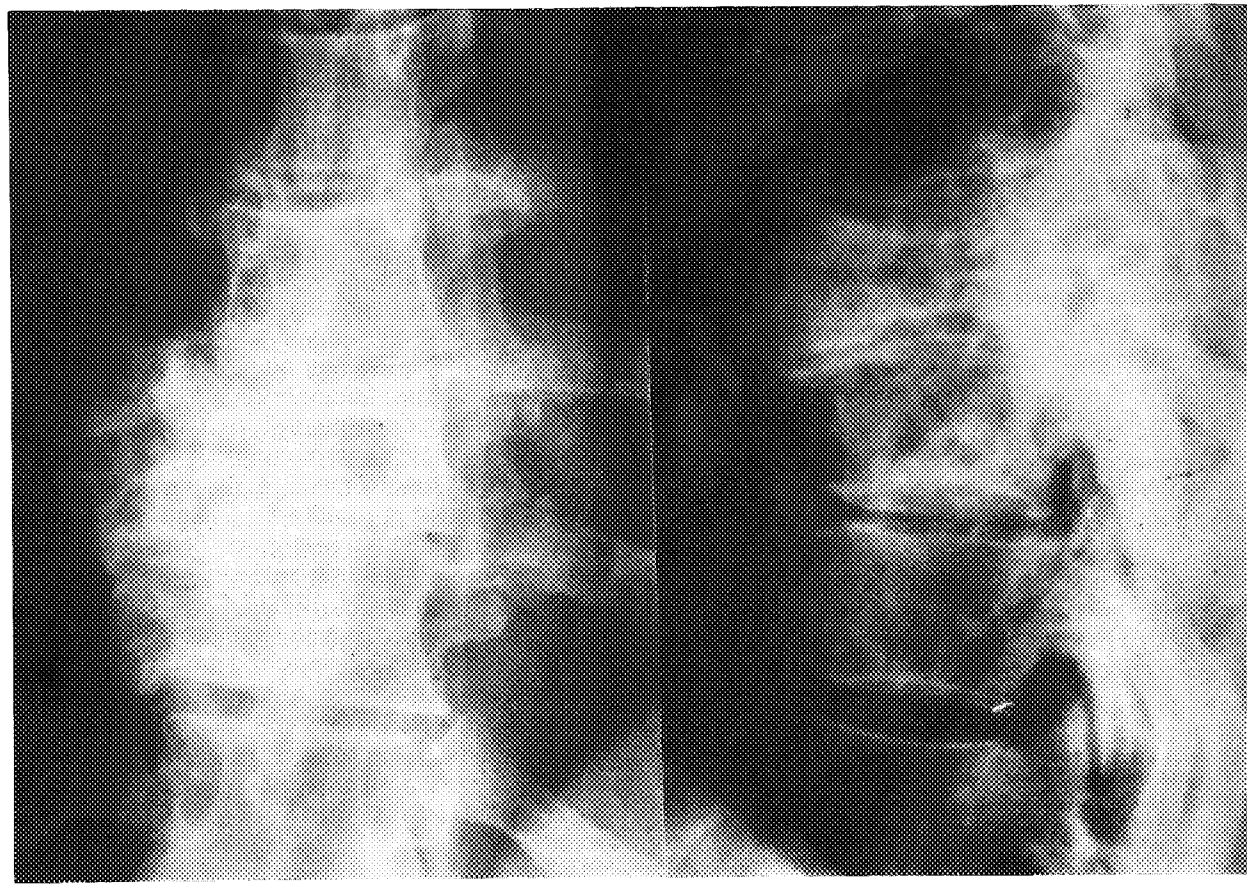

Fig. 2 - Collapse has occurred of the right lateral aspect of the ninth thoracic vertebral body. The tenth thoracic vertebra is also involved with expansion of its right transverse process and pedicle.

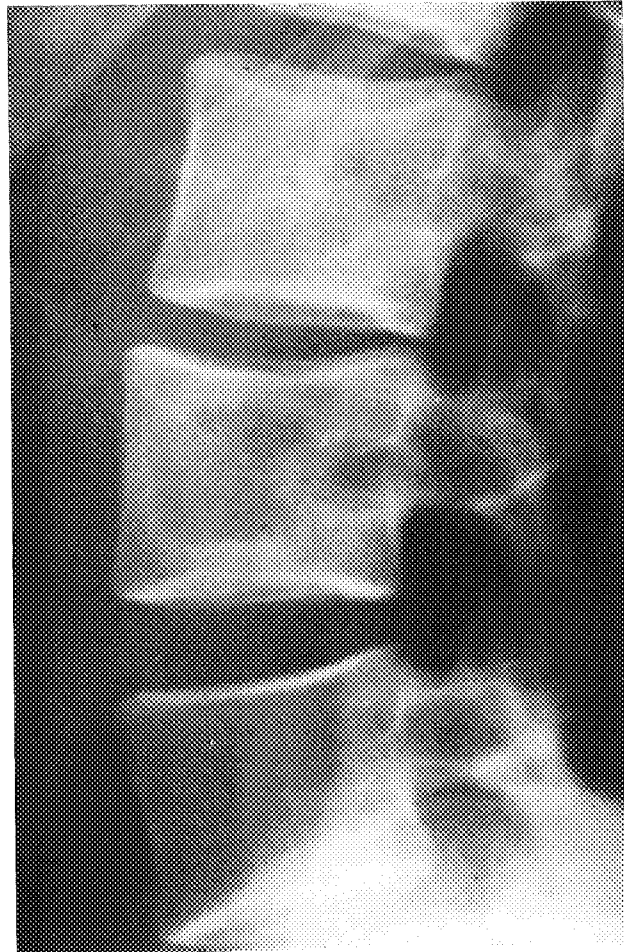

Fig. 3 - A well-defined lesion of L2 is present with some expansion of the vertebral body; the rim of the lesion is sclerotic in places.

MATERIAL AND METHODS

The material was drawn from the radiological library of the Institute of Orthopaedics at the Royal National Orthopaedic Hospital, Bolsover Street, London and reviewed by two radiologists (D.J.S. & J.F.C.W.).

RESULTS

Nine cases of spinal involvement in patients with polyostotic fibrous dysplasia and a further two cases of monostotic vertebral involvement are reported. In the polyostotic cases, typical radiological appearances of fibrous dysplasia were present in other bones. In both

Table 2 - Radiological appearances and sites of involvement of vertebral lesions in two patients with no other evidence of fibrous dysplasia

Case no.	Site of involvement	Radiological features
10	Cervical spine	Marked expansion of the spinous process of C2. A lucent lesion with a well defined cortical margin and some internal septation. Biopsy proven fibrous dysplasia (Fig. 7).
11	Cervical spine	Expansion of the lamina of C5 with a thick sclerotic rim surrounding a well defined rounded lucent area containing a central dense nidus. The appearances were consistent with an osteoblastoma. Fibrous dysplasia was proved on biopsy (Fig. 8).

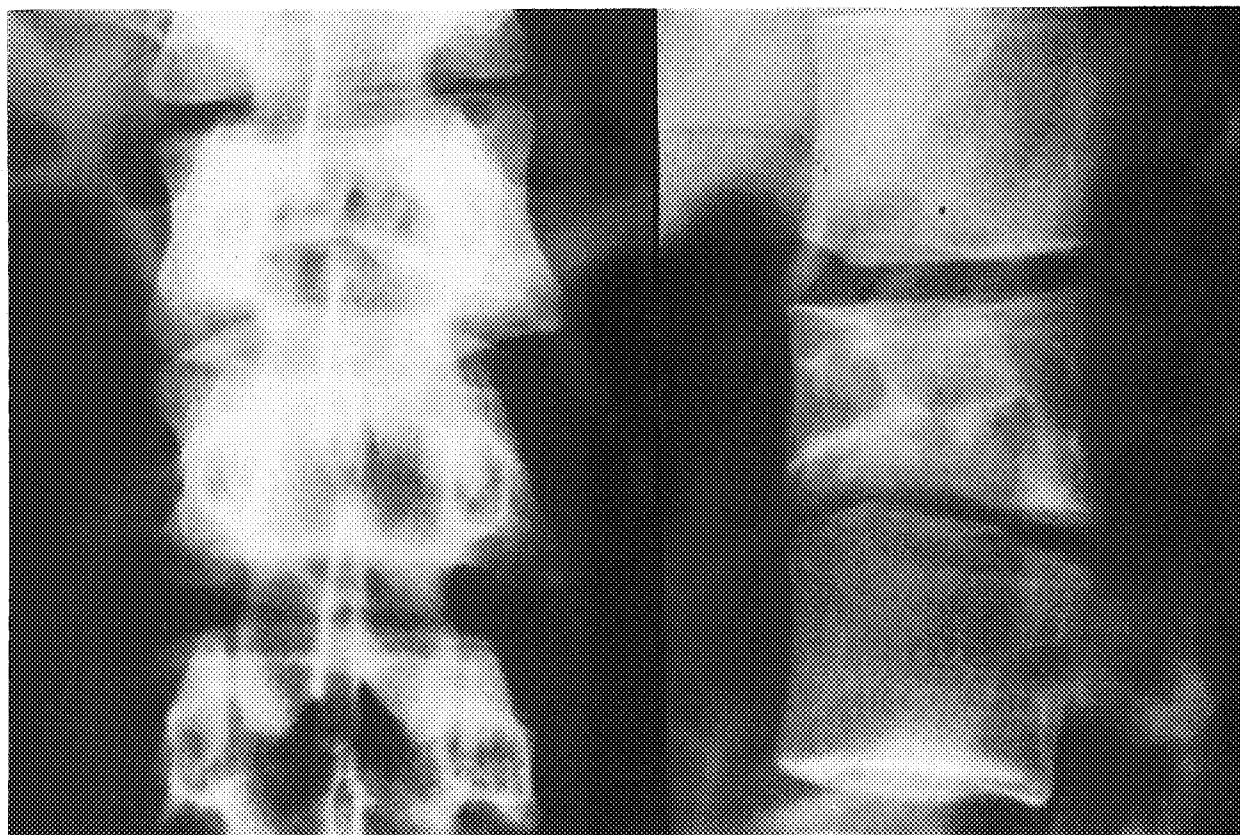

Fig. 4 – Involvement of the second lumbar vertebral body by a lucent lesion with a sclerotic margin and some internal septation is shown. A long-standing collapse of the inferior vertebral plate has resulted in reduced height of the disc and remodelling of L3.

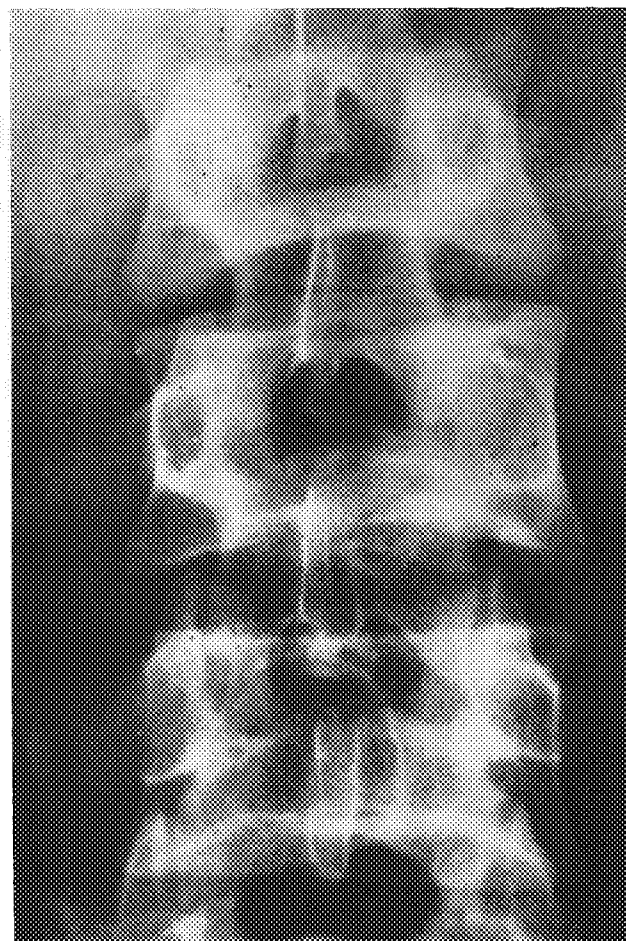

Fig. 5 – The left pedicle of the third lumbar vertebra is expanded presumably due to fibrous dysplasia.

monostotic cases the diagnosis was confirmed histologically. The distribution and radiological features are summarised in Tables 1 and 2.

DISCUSSION

Fibrous dysplasia may be classified into several types: (a) monostotic; (b) pauciestotic, with lesions similar to the monostotic form and not showing the general involvement of the polyostotic form, but with several bones involved in one region, e.g. involvement of the pelvis and proximal femur; (c) polyostotic; and (d) involvement of the facial bones, which is sufficiently different to merit separation into a distinct type.

Involvement of the spine in fibrous dysplasia is uncommon (Epstein, 1976; Murray and Jacobson, 1977; Resnick and Lininger, 1984). Its frequency varies in different series. Some report no spinal involvement (Stewart *et al.*, 1962; Reed, 1963; Gibson and Middlemiss, 1971) but in others vertebral involvement occurs in 7% to 24% of patients (Harris *et al.*, 1962; Henry, 1969; Warrick, 1973). Vertebral involvement in fibrous dysplasia shows the same features as lesions in the appendicular skeleton: (a) expansion of bone, sometimes with thinning of the cortex; (b) central, mainly lytic, lesions of the vertebral body or appendage, with well-defined sclerotic margins, and (c) generalised mixed lytic and sclerotic involvement of a vertebral body, sometimes giving the appearance of coarse trabeculation. A soft tissue mass may be present.

When involvement of the vertebral body becomes extensive, vertebral collapse may occur, usually as a consequence of a compression fracture of one or other vertebral plate (Grabias and Campbell, 1977). Eight

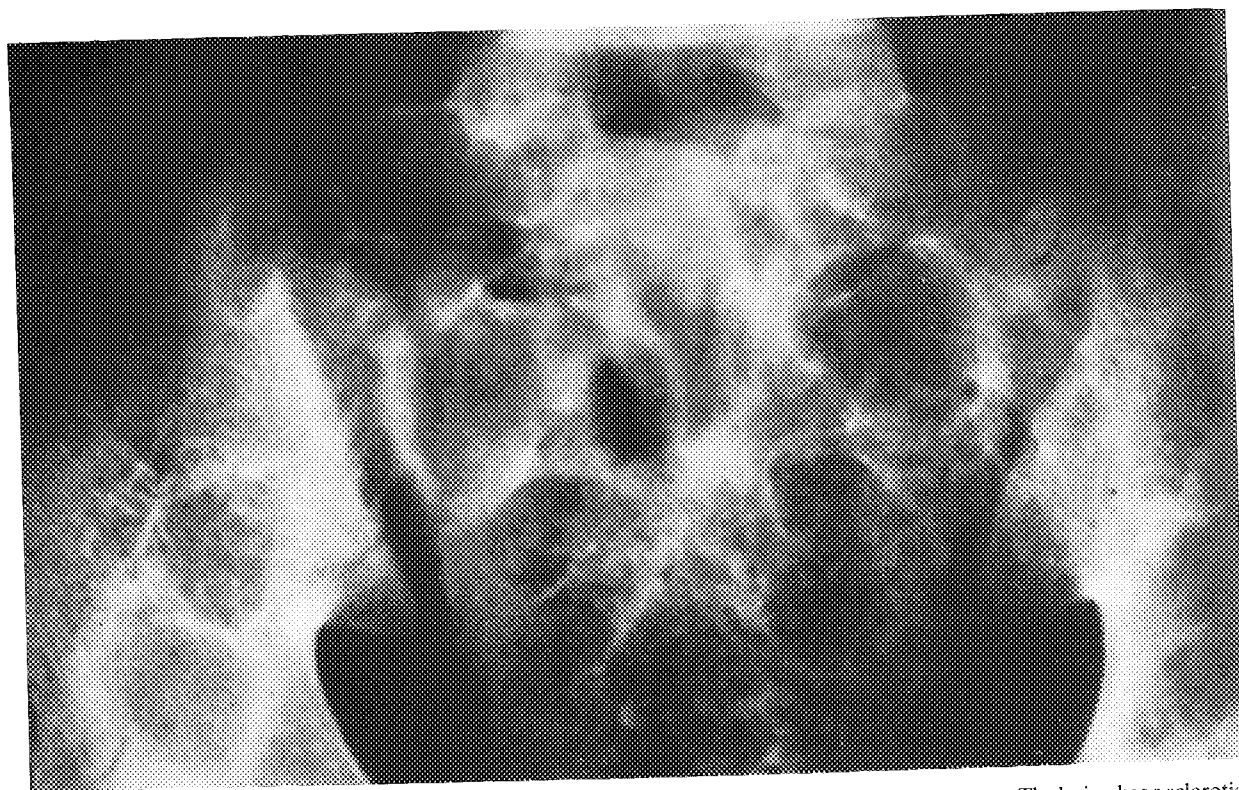

Fig. 6—Frontal radiograph of the sacrum which shows expansion of the right lateral mass of the first sacral segment. The lesion has a sclerotic rim and lucent centre.

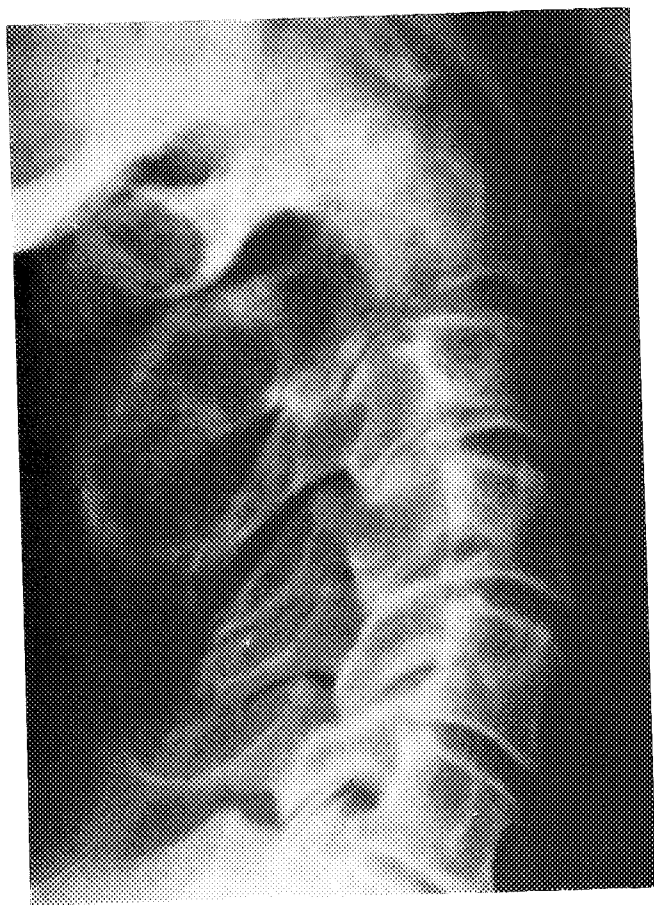

Fig. 7—The spinous process of the second cervical vertebra is markedly expanded. The lesion has a well defined margin with a lucent centre and some internal septation.

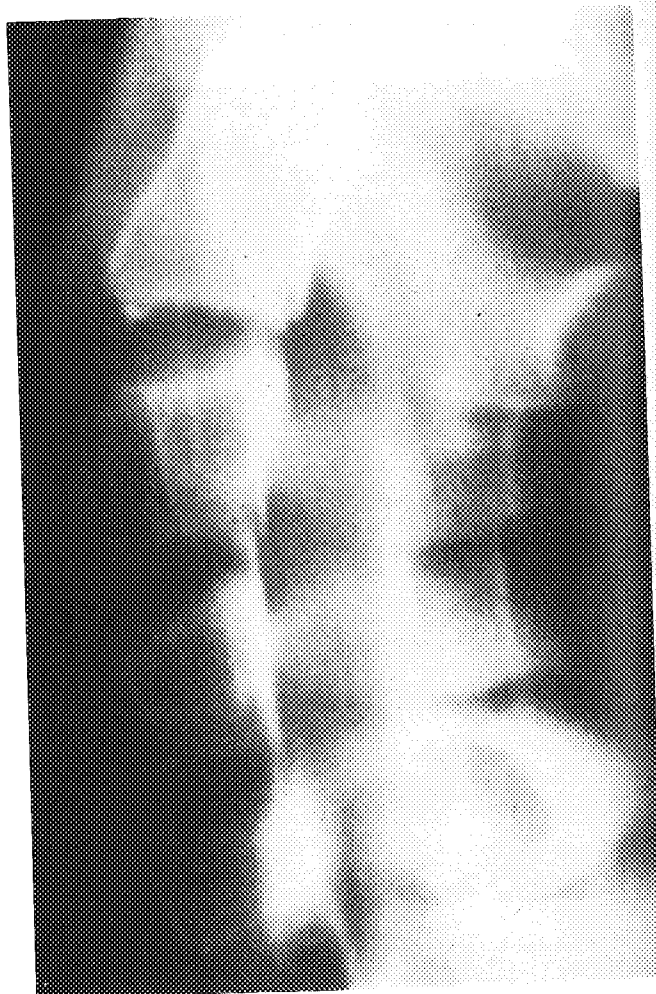

Fig. 8—Lateral tomography demonstrates expansion of the lamina of the fifth cervical vertebra. The lesion has a thick sclerotic rim surrounding a well-defined rounded lucent area and a central density.

instances of spinal cord compression have been described (Rosencrantz, 1965; Montoya *et al.*, 1968). These were not always related to the vertebral collapse but were sometimes produced by a posteriorly expanding fibrous tissue mass. Cord compression may also be caused by expansion of either the vertebral body itself or of pedicles and articular processes.

In most cases of fibrous dysplasia the regions of lesser density are not completely radiolucent only appearing so in comparison to the surrounding sclerosis of the normal cortical bone. In fact, comparison of such areas with the adjoining normal vertebral medulla indicates that density usually is increased overall. This is the 'ground glass' appearance of fibrous dysplasia in other locations, and is due to the presence of many irregular spicules of bone within the fibrous stroma.

As fibrous dysplasia of the spine is uncommon and solitary lesions are often asymptomatic, vertebral lesions in the monostotic disease are the least common manifestations, discovered as incidental findings during radiological examination for some other reason. However, when such lesions occur and are not diagnosed radiologically, the absence of a characteristic lesion elsewhere may necessitate further investigation and even biopsy before the diagnosis can be established. In this series one monostotic lesion was mistakenly identified as an osteoblastoma, and in other series vertebral involvement has been said to resemble non-ossifying fibroma, Paget's disease, aneurysmal bone cyst, hyperparathyroidism, and vertebra plana due to eosinophilic granuloma (Warrick, 1973; Gualtieri *et al.*, 1978).

REFERENCES

- Epstein, BS (1976). *The Spine. A Radiological Text and Atlas*, pp. 269–273. Lea & Febiger, Philadelphia.
- Gibson, MJ & Middlemiss, JH (1971). Fibrous dysplasia of bone. *British Journal of Radiology*, **44**, 1–13.
- Grabias, SL & Campbell, CJ (1977). Fibrous dysplasia. *Orthopaedic Clinics of North America*, **8**, 771–783.
- Gualtieri, I, Capelli, A, Bazzocchi, P & Gualtieri, G (1978). Displasia fibrosa dello scheletro con interassamento vertebrale. *Chirurgia Degli Organi Di Movimento*, **64**(3), 339–342.
- Harris, WH, Dudley, HR Jnr & Barry, RJ (1962). The natural history of fibrous dysplasia. *Journal of Bone and Joint Surgery*, **44A**, 207–233.
- Henry, A (1969). Monostotic fibrous dysplasia. *Journal of Bone and Joint Surgery*, **51B**, 300–306.
- Lichtenstein, L (1938). Polyostotic fibrous dysplasia. *Archives of Surgery*, **36**, 874–898.
- Lichtenstein, L & Jaffe, HL (1942). Fibrous dysplasia of bone. *Archives of Pathology*, **33**, 777–816.
- Montoya, G, Evarts, CM & Dohn, DF (1968). Polyostotic fibrous dysplasia and spinal cord compression. *Journal of Neurosurgery*, **29**, 102–105.
- Murray, RO & Jacobson, HG (1977). *The Radiology of Skeletal Disorders*, 2nd edition, pp. 1020. Churchill-Livingstone, Edinburgh.
- Reed, RJ (1963). Fibrous dysplasia of bone. *Archives of Pathology*, **75**, 480–495.
- Resnik, CS & Lininger, JR (1984). Monostotic fibrous dysplasia of the cervical spine: case report. *Radiology*, **151**, 49–50.
- Rosencrantz, M (1965). A case of fibrous dysplasia with vertebral fracture and compression of the spinal cord. *Acta Orthopaedica Scandinavica*, **36**, 435–440.
- Stewart, MJ, Gilmer, WS & Edmonson, AS (1962). Fibrous dysplasia of bone. *Journal of Bone and Joint Surgery*, **44B**, 302–318.
- Warrick, CK (1972). Some aspects of polyostotic fibrous dysplasia possible hypothesis to account for the associated endocrinological changes. *Clinical Radiology*, **24**, 125–138.

Book Review

Age-related Factors in Radionuclide Metabolism and Dosimetry Edited by G. B. Gerber, H. Métiévier and H. Smith, Martinus Nijhoff, Dordrecht, 1987, 416 pp. 151 figs, £79.95.

This book contains the proceedings of a workshop held in Angers on 26–28 November 1986, and addresses a vital aspect of radiation protection which judging by the lack of published data in recent years, has received far less attention than it deserves. The 45 papers in this book go some way to remedying this situation, by providing valuable literature reviews and by drawing attention to the many areas where more information is required. Anyone with a knowledge of the available data who reads this book will be struck by the fact that most of the material is still derived from animal studies, and that the same concerns are still being voiced: the dubious nature with which animal data can be related to humans, and the need to obtain human data.

The papers cover gastrointestinal absorption, inhalation, skeleton, thyroid, general aspects of age-dependence, placental transfer and fetal dosimetry. It is a pity that no discussion has been reported at the end of each paper or at the end of the subject areas, although a short report of a panel discussion separated into the different subjects is given at the end of the book. Most of the material presented in the book relates to the radiation protection of fission products, with a few papers about radium and its daughter products. Only a few papers relate directly to clinical nuclear medicine, such as the reviews by Johnson (Canada) on age-dependent radioiodine dosimetry and by Roedler (FRG) on fetal radiopharmaceutical dosimetry. Existing

methods of assessing doses to a fetus or to a pregnant woman using the MIRD system take no account of displacement of maternal organs in pregnancy. Thus it is of particular interest to note from the papers of Watson and Stabin, and Davies *et al.* that S-factors are being developed for the 3, 6 and 9 month pregnant woman to allow for such displacements. This book contains no information to fill the yawning gap in the data describing human placental transfer of radiopharmaceuticals and their biokinetic behaviour in pregnant women and in children, despite the firm place which paediatric nuclear medicine has now established for itself as a routine diagnostic tool.

The Chernobyl accident has heightened the need to provide age-related radiation protection standards and has provided the unwelcome opportunity of obtaining human data. Two papers in this book relate somewhat unusual ways in which human data has been obtained: Rondo (UK) traced the Cs-137 activities from long range weapons fallout in his own children throughout the mid 1960s, and Schlenker and Keane (USA) assayed the skeletal Ra-226 and Ra-228 activity in the exhumed remains of a mother (a radium dial painter) and her stillborn child 40 years after their death.

Although this book is invaluable for the radiation protection specialist, it is not cheap, and it suffers from the disadvantages of presentation associated with the camera-ready form of production (e.g. pages 297 and 298 have been transposed). It is not an essential purchase for a nuclear medicine service, but should find its way to the reference library shelf.

P. J. Mountford