

NIH RELAIS Document Delivery

NIH-10105640

NIH -- W1 CL761

JANICE LEE
NIDCR/NIH, bldg 30, rm 229
Bethesda, MD 20892

ATTN:	SUBMITTED:	2002-01-08 19:22:57
PHONE: 301-435-1674	PRINTED:	2002-01-10 10:19:53
FAX: -	REQUEST NO.:	NIH-10105640
E-MAIL:	SENT VIA:	LOAN DOC 5475343

NIH	Fiche to Paper	Journal
TITLE:	CLINICAL ORTHOPAEDICS AND RELATED RESEARCH	
PUBLISHER/PLACE:	J B Lippincott Philadelphia Pa	
VOLUME/ISSUE/PAGES:	1988 Mar;(228):281-9 281-9	
DATE:	1988	
AUTHOR OF ARTICLE:	Yabut SM; Kenan S; Sissons HA; Lewis MM	
TITLE OF ARTICLE:	Malignant transformation of fibrous dysplasia. A c	
ISSN:	0009-921X	
OTHER NOS/LETTERS:	Library reports holding volume or year 0075674 3277758	
SOURCE:	PubMed	
CALL NUMBER:	W1 CL761	
NOTES:	i do not have an ip address at this terminal.	
REQUESTER INFO:	JANICELEE	
DELIVERY:	E-mail: jlee@dir.nidcr.nih.gov	
REPLY:	Mail:	

NOTICE: THIS MATERIAL MAY BE PROTECTED BY COPYRIGHT LAW (TITLE 17, U.S. CODE)

-----National-Institutes-of-Health,-Bethesda,-MD-----

at as a painless mass or
tion of symptoms. Ma-
tion is extremely rare.
is simple excision with
o preserve the involved

REFERENCES

- usfield, R. D., Strong, E. W.,
nign solitary schwannomas
er 24:355, 1969.
d Bronson, J. L.: Malignant
medial plantar branch of the
unassociated with von Reck-
Bone Joint Surg. 57A:701,
omas of the extremities. J.
605, 1967.

Malignant Transformation of Fibrous Dysplasia

A Case Report and Review of the Literature

SANTIAGO M. YABUT, JR., M.D.,* SAMUEL KENAN, M.D.,* HUBERT A. SISSONS, M.D.,**
AND MICHAEL M. LEWIS, M.D.†

A 34-year-old man developed a spindle-cell sarcoma originating in a preexisting lesion of monostotic fibrous dysplasia. A review of the literature reveals 83 cases of a malignant degeneration in fibrous dysplasia; osteosarcoma was the most common type of tumor. The next most common were fibrosarcoma and chondrosarcoma. The malignant tumor usually developed in the third or fourth decade of life. The most frequent anatomic sites were the craniofacial bones, the femur, and the tibia. Twenty-three of the 83 cases were treated with local radiation. In fibrous dysplasia, any abrupt alteration in the clinical course, manifested by pain and swelling, raises the possibility of malignant degeneration.

The term *fibrous dysplasia* was introduced by Lichtenstein and Jaffe^{48,50} to describe a group of bone lesions with histologic and clinical features that distinguish them from other fibroosseous lesions. Some of the cases they described had solitary (monostotic) lesions, some had multiple (polyostotic) lesions, and some were associated with multiple bone lesions, precocious puberty, and skin pigmentation (Albright's syndrome).³

* Fellow in Orthopaedic Oncology, Hospital for Joint Diseases Orthopaedic Institute, New York, New York.

** Chairman, Department of Pathology and Laboratory Medicine, Hospital for Joint Diseases Orthopaedic Institute, New York; Professor of Pathology, New York University School of Medicine, New York, New York.

† Professor and Chairman, Department of Orthopaedics, Mount Sinai School of Medicine, New York, New York.

Reprint requests to Michael M. Lewis, M.D., 61 East 77th Street, New York, NY 10021.

Received: November 5, 1986.

Fibrous dysplasia is one of several bone diseases known to undergo malignant change. (Others are Paget's disease,^{31,72} enchondromatosis (Ollier's disease),^{51,72} and solitary and multiple osteochondromas.^{29,72}) A malignant tumor can also develop in relation to a bone infarct^{28,53} or an osteomyelitis sinus^{2,26} or can occur as a result of irradiation.^{5,6,8,15,19,24,33,37,38,63,64}

The purpose of this article is to report a case of malignant transformation of fibrous dysplasia and to review the literature on this subject.

CASE REPORT

A 34-year-old man presented with a two-year history of pain and swelling of the left leg. Roentgenographic examination (Fig. 1) revealed an osteolytic lesion involving the lower third of the shaft of the tibia, eroding and expanding the cortex; above the lesion the cortical bone of the tibia was irregularly thickened and sclerotic. A bone scan showed increased uptake in the region of the lesion. Routine blood chemistry studies gave normal values.

At the age of five years the patient had been treated at another institution for a lesion involving the same tibia. The lesion had been biopsied, and a diagnosis of fibrous dysplasia had been made. Review of the original histologic sections showed the characteristic changes of fibrous dysplasia (Fig. 2). The lesion consisted of mature fibrous tissue containing trabeculae of nonlamellar bone, some of which were arranged in the curved plates typical of fibrous dysplasia.

At this stage (age, 34 years) biopsy study of the lytic lesion showed a malignant spindle-celled sarcoma, without evidence of any recognizable

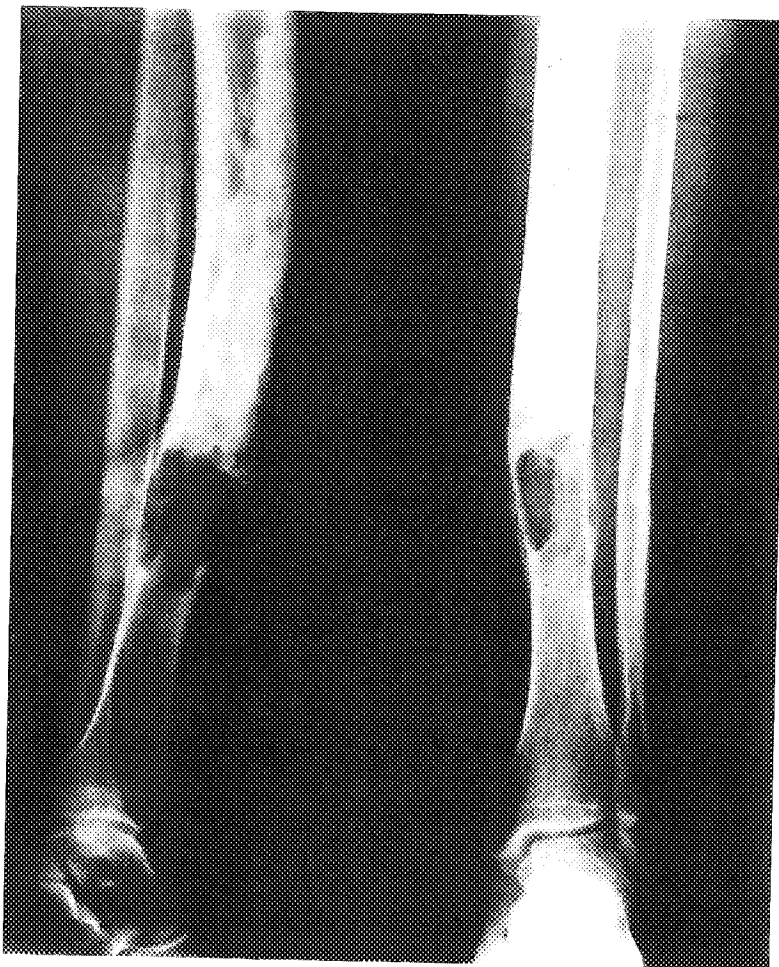

FIG. 1. Anteroposterior (AP) and lateral roentgenograms, showing the osteolytic lesion involving the lower part of the shaft of the tibia. The cortical bone above the lesion is thickened and sclerotic.

pattern of histologic differentiation (Fig. 3). The tumor tissue consisted of interweaving bundles of elongated cells; numerous mitoses were present, some of them abnormal.

A below-knee amputation was performed. The amputation specimen showed a mass of hemorrhagic fleshy tissue, 6×5.5 cm, expanding the lower tibia (Fig. 4). The cortical bone is thinned and deficient anteriorly. Proximal to the tumor, the tibial cortex is thickened and dense. A roentgenogram of the specimen showed this abnormal bone to have a coarsely trabecular appearance and an irregular endosteal margin (Fig. 5).

Histologically, the tumor tissue in the amputation specimen showed the same appearance as in the biopsy specimen. Much of the tissue is cystic and hemorrhagic. Sections from the dense cortical bone showed thickened bone trabeculae together

with fibrous tissue containing collections of foamy histiocytic cells (Fig. 6).

The histologic structure of the abnormal bone in the amputation specimen suggested that the authors were dealing with the end stage of the evolution of the original fibrous dysplasia lesion. They concluded that the spindle-celled sarcoma originated in the tissue of the long-standing fibrous dysplasia lesion.

Follow-up data showed that the patient died, with pulmonary metastases, two years after amputation.

DISCUSSION

Malignant transformation of fibrous dysplasia is a rare but established complication

FIG. 1. Anteroposterior (AP) and lateral roentgenograms, showing the osteolytic lesion involving the lower part of the shaft of the tibia. The cortical bone above the lesion is thickened and sclerotic.

FIG. 2. Biopsy at age five, showing characteristic changes of fibrous dysplasia (original magnification, $\times 92$).



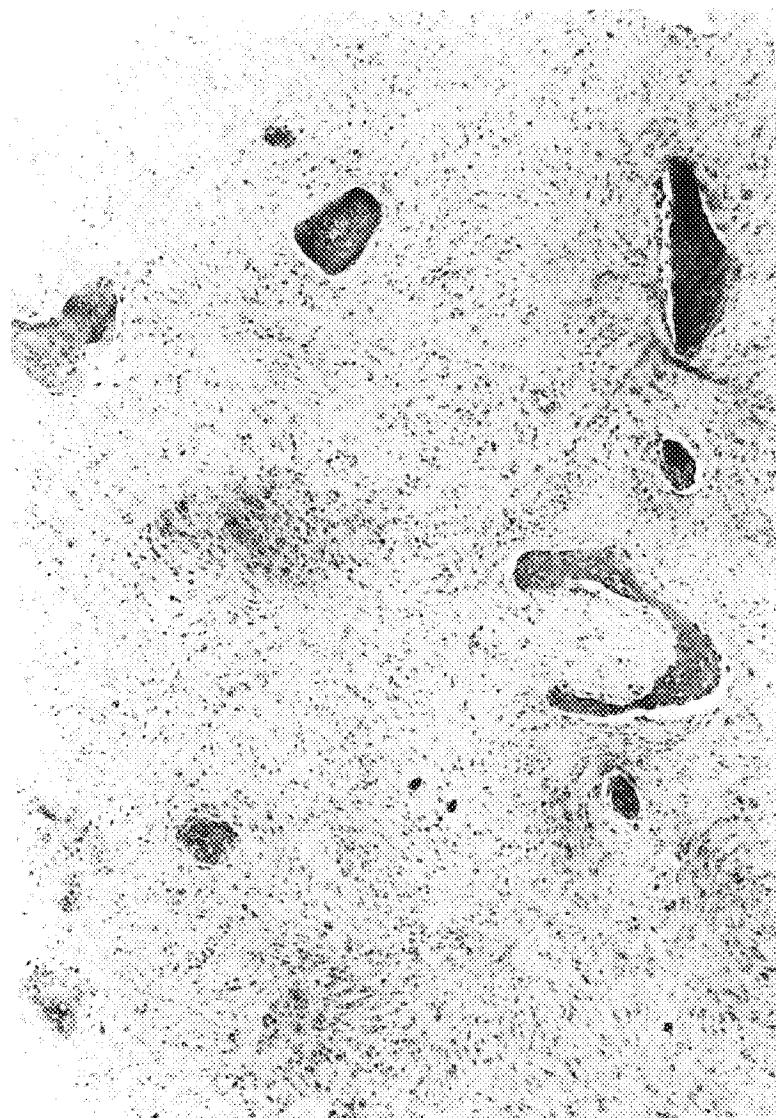

maintaining collections of (Fig. 6).

of the abnormal bone men suggested that the in the end stage of the fibrous dysplasia lesion. spindle-celled sarcoma of the long-standing fi-

that the patient died, es, two years after am-

DISCUSSION

ation of fibrous dys-
published complication

of this disease. The first well-documented account is that of Coley and Stewart, in 1945,¹⁸ although it is clear that cases had been encountered by earlier workers.⁶⁰ Many case reports have now been published. From the 53 papers available,^{1,4,7,9-14,16-18,20,23,25,27,30,32-36,39-47,49,52,54-59,61,62,65-68,70-75} the authors collected data, not always complete, from 83 cases, with reference to the age and sex of the

patient, the anatomic site and type (monostotic or polyostotic) of the lesion, the histologic type of the malignant tumor, the use of radiation treatment for the original lesion, and the period of survival after the diagnosis of the malignant tumor. The results are shown in Table 1.

In most reported cases, the diagnosis of fibrous dysplasia was made in childhood but



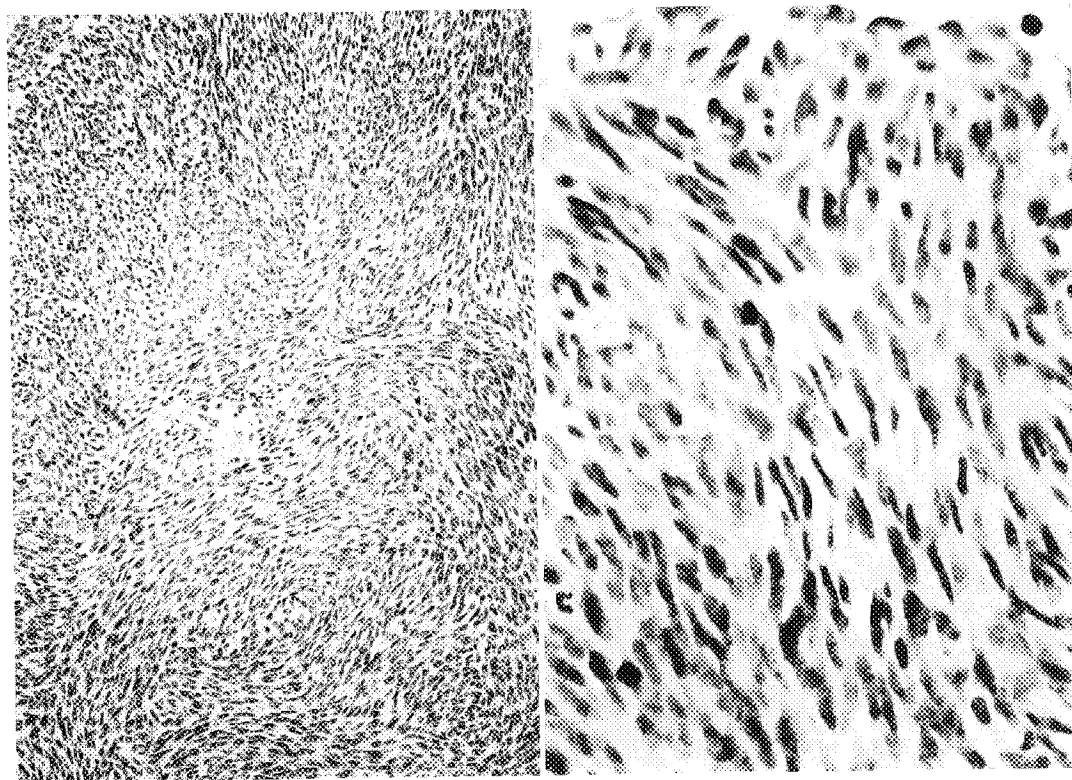

FIGS. 3A AND 3B. (A) Biopsy at age 34, showing an undifferentiated malignant spindle-celled tumor (original magnification, $\times 147$). (B) Biopsy at age 34. Numerous mitotic cells are apparent (original magnification $\times 587$).

the malignant tumor developed during the third or fourth decades of life. It has been estimated that only about 0.4% of all cases of fibrous dysplasia undergo malignant change, although a higher incidence (approximately 4%) was found in cases of Albright's syndrome.⁶⁵ Among the cases reviewed, men and women were equally affected. Of the 72 cases with information available, 41 had monostotic fibrous dysplasia and 31 had the polyostotic form. A variety of types of tumor were encountered. Osteosarcoma was the most frequent histologic type (40 cases), followed by fibrosarcoma (22 cases) and chondrosarcoma (11 cases). The craniofacial region, particularly the mandible and maxilla,

was the most common site of involvement (27 cases), followed by the femur (20 cases), tibia (9 cases), and pelvis (8 cases). This distribution appears to correspond to the relative frequency of occurrence of fibrous dysplasia in different parts of the skeleton.

In 23 cases, local radiation was mentioned as a mode of treatment for the original fibrous dysplasia lesion. In 46 cases it was stated that there had been no antecedent radiotherapy, and there was no mention of such treatment in the remaining 14 cases. It is clear that radiation is not a prerequisite for malignant transformation in fibrous dysplasia. The authors believe that the tumors in the 23 cases treated with radiation should be



malignant spindle-celled tumor cells are apparent (original

mon site of involvement
1 by the femur (20 cases),
pelvis (8 cases). This dis-
o correspond to the rela-
occurrence of fibrous dys-
parts of the skeleton.

radiation was mentioned
tment for the original fi-
sion. In 46 cases it was
d been no antecedent ra-
here was no mention of
he remaining 14 cases. It
on is not a prerequisite for
mation in fibrous dyspla-
believe that the tumors in
with radiation should be

regarded as radiation-induced sarcomas not necessarily related to fibrous dysplasia.

Prognosis for sarcomas developing in fibrous dysplasia is poor. Most patients died with pulmonary metastases, and the mean



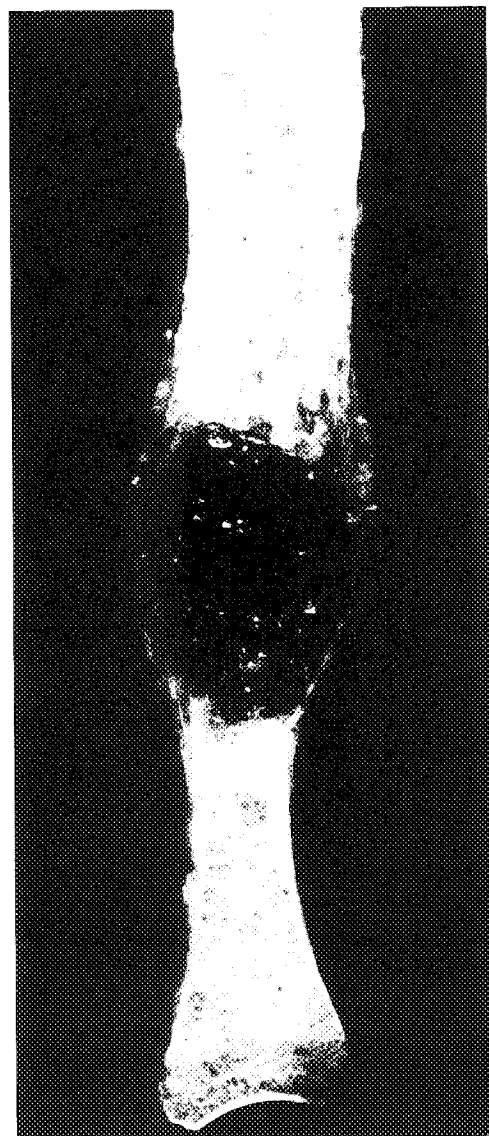

FIG. 4. Amputation specimen hemorrhagic tumor of the tibia. Note the thickened cortical bone proximal to the lesion.

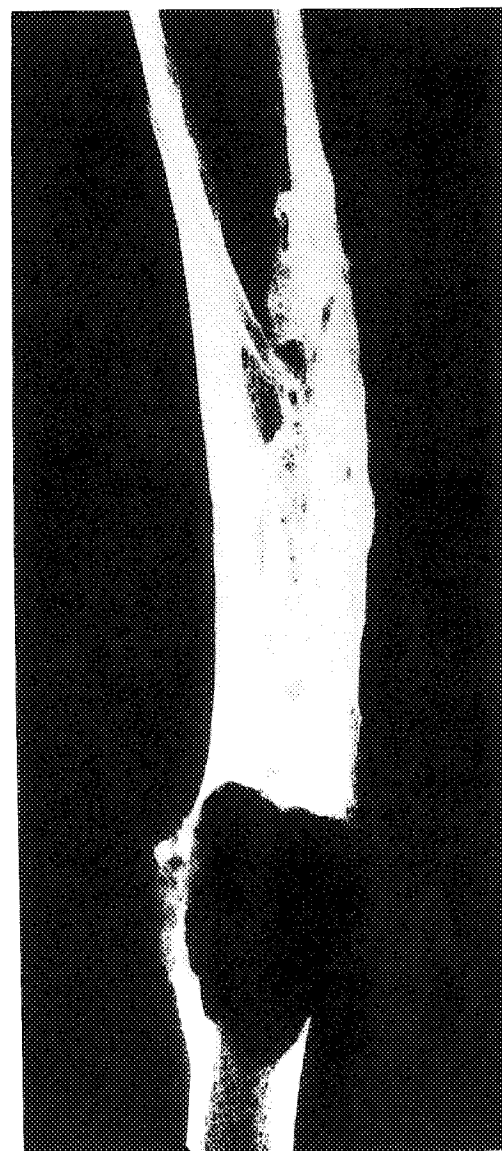

FIG. 5. Roentgenogram of a sawn slab of tissue from the surface of the specimen in Figure 4.

survival period was 3.4 years. Patients with fibrous dysplasia should remain under medical supervision, unless the lesions have been surgically eradicated in their entirety. The late development of pain and swelling, particularly in an older patient, should alert the

TABLE 1. Malignant Transformation of Fibrous Dysplasia: Data from Reported Cases

<i>Histologic Diagnosis</i>	<i>Number of Cases</i>	<i>Age (Years) Mean Range</i>	<i>Sex</i>	<i>Type of Lesion</i>	<i>Site</i>	<i>Radiation Treatment</i>	<i>Mean Survival (Years)</i>	
Osteosarcoma	40	29.7 3-54	M 17 F 16 U 7	P 16 M 22 U 2	Facial bones	18 Rad	15	2.4
					Femur	12 No	20	
					Tibia	7 U	5	
					Fibula	1		
					Humerus	1		
					Scapula	1		
					Rib	1		
					Ilium	1		
Fibrosarcoma (and spindle-cell sarcoma)	22	38.1 15-61	M 8 F 7 U 7	P 4 M 11 U 7	Facial bones	7 Rad	6	2.4
					Skull	1 No	10	
					Femur	4 U	6	
					Tibia	1		
					Humerus	1		
					Rib	2		
					Ischium	1		
					Chondrosarcoma	11	34.0 11-51	
Humerus	1 No	7						
Ilium	3 U	3						
Ischium	1							
Metatarsal	1							
Other	10	33.6 17-49	M 4 F 6	P 5 M 5				Mandible			2 Rad	1	5.5
					Femur	2 No	9	
					Tibia	1		
					Scapula	2		
					Ilium	1		
					Pubis	2		
					Shoulder	1		
Total	83	32.7 3-61	M 33 F 34 U 16	P 31 M 41 U 11	Facial bones	27 Rad	23	3.0
					Skull	1 No	46	
					Femur	20 U	14	
					Tibia	9		
					Fibula	1		
					Humerus	3		
					Scapula	3		
					Rib	3		
					Ilium	5		
					Ischium	2		
					Pubis	1		
					Metatarsal	1		
					Shoulder	1		

M, male; F, female; P, polyostotic; M, monostotic; Rad, radiation; No, no radiation; U, unknown.

physician to the possibility of malignant change, the presence of which can be established by radiologic examination and biopsy

study. Because of the risk of radiation sarcoma, radiotherapy should not be used in the treatment of fibrous dysplasia.

a from Reported Cases

Case		Radiation Treatment	Mean Survival (Years)
1	18	Rad	15
2	12	No	20
3	7	U	5
4	1		
5	1		
6	1		
7	1		
8	1		
9	1		
10	7	Rad	6
11	1	No	10
12	4	U	6
13	1		
14	1		
15	2		
16	1		
17	1	Rad	1
18	1	No	7
19	3	U	3
20	1		
21	1		
22	2	Rad	1
23	2	No	9
24	1		
25	2		
26	1		
27	2		
28	1		
29	27	Rad	23
30	1	No	46
31	20	U	14
32	9		
33	1		
34	3		
35	3		
36	3		
37	5		
38	2		
39	1		
40	1		
41	1		
42	1		

U, unknown.

the risk of radiation sar-
should not be used in the
dysplasia.

FIG. 6. Appearance of
thickened cortical bone
seen in Figures 4 and 5
(original magnification,
×92).



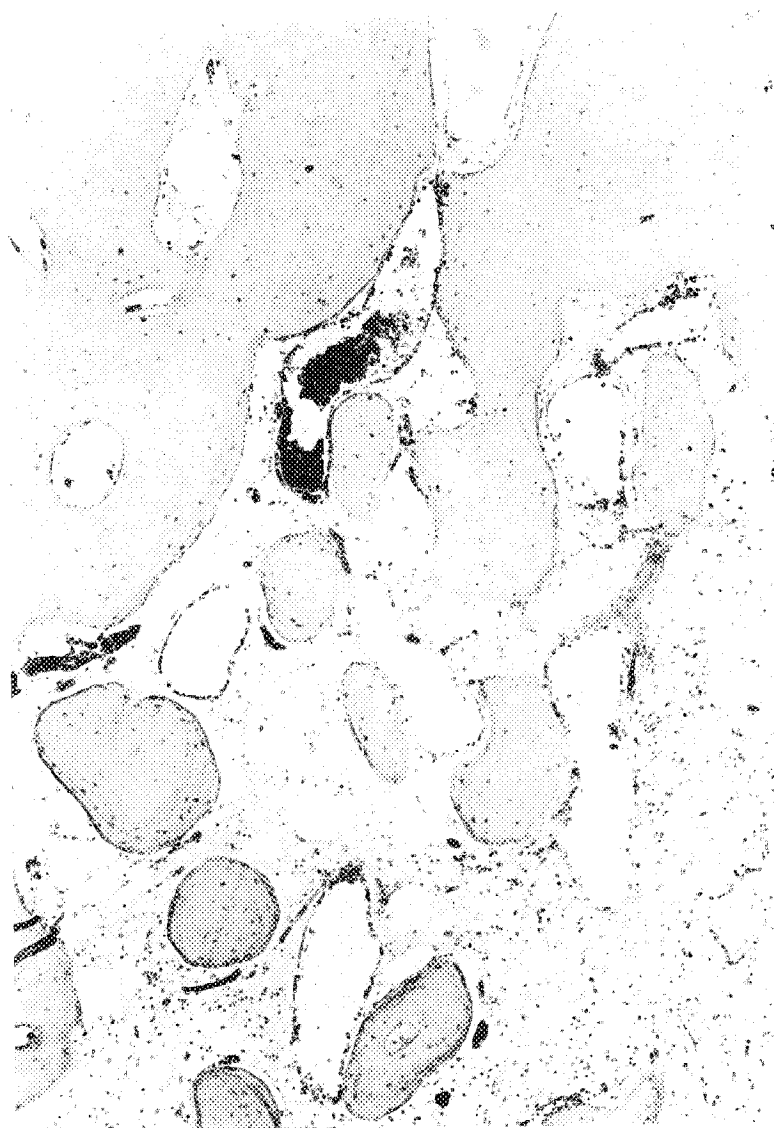

REFERENCES

1. Abelanet, R., Forest, M., Meary, R., Languelin, A., and Tomeno, B.: Sarcomes sur dysplasia fibreuse des os: a propos d'une forme complexe hemimelique et revue de la litterature. *Bull. Cancer* 61:443, 1974.
2. Akbarnia, B. A., Wirth, C. R., and Colman, N.: Fibrosarcoma arising from chronic osteomyelitis. *J. Bone Joint Surg.* 58A:123, 1976.
3. Albright, F., Butler, A. M., Hampton, A. O., and Smith, P.: Syndrome characterized by osteitis fibrosa disseminata, areas of pigmentation and endocrine dysfunction, with precocious puberty in females. *N. Engl. J. Med.* 216:727, 1937.
4. Anastovos, K., Popov, K., and Kostov, P.: Malignant degeneration of fibrous dysplasia. *Stomatologia* 59:92, 1977.
5. Arlen, M., Higinbotham, N. J., Huvoos, A. G., Marcove, R. C., Miller, T., and Shah, I. C.: Radiation-induced sarcoma of bone. *Cancer* 28:1087, 1971.
6. Aub, J. C., Evans, K. D., Hempelman, L. H., and Martland, H. S.: The late effects of internally deposited radioactive materials in man. *Medicine* 31:221, 1952.
7. Barcells-Govina, A., Bondia Garcia-Puente, M.,

- and Moreno de Vega, V.: Polyostotic fibrous dysplasia with sarcomatous degeneration. *Med. Clin. (Barc.)* 40:7, 1963.
8. Beck, A.: Zur Frage des Rontgensarkomas zugleich ein Beitrag zur Pathogenese des Sarkoms. *Munchen Med. Wchnschr* 69:623, 1922.
 9. Bejui-Thivolet, T., Patricot, L. M., and Vanzelle, J. L.: Transformation sarcomateuse sur dysplasie fibreuse: A propos d'un cas: Revue de la litterature. *Sem. Hop. Paris* 52:1329, 1982.
 10. Bell, W. H., and Hinds, E. C.: Fibrosarcoma complicating polyostotic fibrous dysplasia. *Oral Surg.* 23:299, 1967.
 11. Belloni, L., and Zanetti, E.: Osteodisplasia fibrosa di Jaffe e Lichtenstein ad evoluzione sarcomatosa. *Ric. Sci.* 19:1317, 1949.
 12. Brodeur, G. M., Caces, J., Williams, D. L., Look, A. T., and Pratt, C. C.: Osteosarcoma, fibrous dysplasia and a chromosomal abnormality in a 3-year-old child. *Cancer* 46:1197, 1980.
 13. Brownbill, D., and Snell, J. A.: A case of malignant transformation in fibrous dysplasia. *Aust. N. Z. J. Surg.* 36:254, 1966.
 14. Cabitza, J.: Contributo allo studio delle osteodisplasie fibrose localizzate. *Chir. Organi. Mov.* 36:8, 1951.
 15. Cahan, W. G., Woodard, H. Q., Higinbotham, N. L., Stewart, F. W., and Coley, B. L.: Sarcoma arising in irradiated bone: Report of 11 cases. *Cancer* 1:3, 1948.
 16. Campanacci, M., Bertoni, F., and Capanna, R.: Malignant degeneration in fibrous dysplasia: Presentation of 6 cases and review of the literature. *Ital. J. Orthop. Traumatol.* 5:373, 1979.
 17. Coley, B. L.: *Neoplasms of Bone*. New York, Paul B. Hoeber, 1960, p. 270.
 18. Coley, B. L., and Stewart, F. W.: Bone sarcoma in polyostotic fibrous dysplasia. *Ann. Surg.* 121:872, 1945.
 19. Cruz, M., Coley, B. L., and Stewart, F. W.: Postradiation bone sarcoma. *Cancer* 10:72, 1957.
 20. Dabska, M., and Buraczewski, J.: On malignant transformation in fibrous dysplasia of bone. *Oncology* 26:369, 1972.
 21. de Marchi, R.: Sulla trasformazione sarcomatosa della displasia fibrosa monostotica. *Friuli Med.* 11:639, 1956.
 22. De Smet, A. A., Travers, H., and Neff, J. R.: Chondrosarcoma occurring in a patient with polyostotic fibrous dysplasia. *Skeletal Radiol.* 7:197, 1981.
 23. Dustin, P., and Ley, R. A.: Contribution a l'etude des dysplasies osseuses: Description anatomo-clinique d'un cas d'osteosarcome polymorphe chez un enfant atteint de fibroxanthomatose osseuse avec prematuration sexuelle. *Rev. Belge Path. Med. Exper.* 20:52, 1950.
 24. Ely, J. O., Ross, M. H., Metcalf, R. G., India, F. A., Barnett, T. B., and Casarett, G. W.: In Blair, H. A. (ed.): *Biological Effects of External Radiation*. New York, McGraw Hill, 1954, p. 419.
 25. Feintuch, T. A.: Chondrosarcoma arising in a cartilaginous area of previously irradiated fibrous dysplasia. *Cancer* 31:871, 1973.
 26. Fitzgerald, R. H., Brewer, N. S., and Dahlin, D. C.: Squamous cell carcinoma complicating chronic osteomyelitis. *J. Bone Joint Surg.* 58A:1146, 1976.
 27. Freund, E., and Meffert, C. B.: On different forms of non-generalized fibrous osteodystrophy: Localized diffuse, monostotic unilateral and monomelic forms. *Surg. Gynecol. Obstet.* 62:541, 1936.
 28. Galli, S. J., Weintraub, H. P., and Proppe, K. H.: Malignant fibrous histiocytoma and pleomorphic sarcoma in association with medullary bone infarcts. *Cancer* 41:607, 1978.
 29. Garrison, R. C., Unni, K. K., McLeod, R. A., Pritchard, D. J., and Dahlin, D. C.: Chondrosarcoma arising in osteochondroma. *Cancer* 49:1890, 1982.
 30. Gimes, B., Thaisz, E., and Feher, L.: Beitrag zur Malignen Entartung der Fibrosen Knochendysplasie. *Fortschr. Geb. Rontgenstr. Nuklearmed. Ergaenzungsband.* 113:211, 1970.
 31. Goldenberg, R. R.: Neoplasia in Paget's disease of bone. *Bull. Hosp. Jt. Dis. Orthop. Inst.* 22:1, 1961.
 32. Gross, C. W., and Montgomery, W. W.: Fibrous dysplasia and malignant degeneration. *Arch. Otolaryngol. Head Neck Surg.* 85:653, 1967.
 33. Halawa, M., and Aziz, A. A.: Chondrosarcoma in fibrous dysplasia of the pelvis: A case report and review of literature. *J. Bone Joint Surg.* 66B:760, 1984.
 34. Hall, A., Bersack, S. R., and Vitilo, R. E.: Fibrosarcoma arising in an apparent benign fibrous lesion of bone. *J. Bone Joint Surg.* 37A:1019, 1955.
 35. Hall, M. D., Schlar, A. G., and Gardner, D. F.: Albright's syndrome with reactivation of fibrous dysplasia secondary to pituitary adenoma and further complicated by osteogenic sarcoma: Report of a case. *Oral Surg.* 57:616, 1984.
 36. Harris, W. H., Dudley, H. R., and Barry, R. J.: The natural history of fibrous dysplasia. *J. Bone Joint Surg.* 44A:207, 1962.
 37. Hatcher, H. C.: The development of sarcoma in bone subjected to roentgen or radium irradiation. *J. Bone Joint Surg.* 27:179, 1945.
 38. Hatfield, P. M., and Schultz, M. D.: Post-irradiation sarcoma. *Radiology* 96:593, 1970.
 39. Hellner, A.: Die Osteofibrosis Deformans Juvenilis und ihre Differential Diagnose. *Langenbecks Arch. Chir.* 227:160, 1953.
 40. Hobbs, A., Jr., Fischer, W. C., and Beck, R. E.: Fibrous dysplasia of the skull with sarcoma: A case report. *Am. J. Roentgenol.* 76:320, 1956.
 41. Huvos, A. G., Higinbotham, N. L., and Miller, T. R.: Bone sarcomas arising in fibrous dysplasia. *J. Bone Joint Surg.* 54A:1047, 1972.
 42. Immenkamp, M.: Die Maligne Entartung bei Fibroser Dysplasie. *Z. Orthop.* 113:331, 1975.
 43. Jaeger, M.: Osteoidsarkom auf dem Boden einer Fibrosen-Polyostotischen Dysplasie (Jaffe Lichtenstein). *Zentralbl. Allg. Pathol.* 103:291, 1962.
 44. Jaffe, H. L.: *Tumors and Tumorlike Conditions of the Bones and Joints*. Philadelphia, Lea and Febiger, 1958, p. 134.
 45. Johnson, C. B., Gilbert, E. F., and Gottlieb, L. I.: Malignant transformation of polyostotic fibrous dysplasia. *South Med. J.* 72:353, 1979.
 46. Kiehn, C. L., Des Prez, J. D., and Harris, A. H.:

a complicating chronic os-
t Surg. 58A:1146, 1976.

C. B.: On different forms of
osteodystrophy: Localized
bilateral and monomelic
hist. 62:541, 1936.

H. P., and Proppe, K. H.:
Osteocytoma and pleomorphic
with medullary bone in-
1978.

K. K., McLeod, R. A., Prit-
chard, D. C.: Chondrosarcoma
of the jaw. Cancer 49:1890, 1982.

and Feher, L.: Beitrag zur
Fibrosen Knochendyspla-
sienstr. Nuklearmed. Ergän-
1970.

plasia in Paget's disease of
the bone. Orthop. Inst. 22:1, 1961.
Montgomery, W. W.: Fibrous
degeneration. Arch. Oto-
laryng. 85:653, 1967.

A. A.: Chondrosarcoma in
the pelvis: A case report and
review. Bone Joint Surg. 66B:760,
1984.

and Vitolo, R. E.: Fibrosar-
coma complicating benign fibrous lesion of
the jaw. J. Bone Joint Surg. 37A:1019, 1955.

G., and Gardner, D. F.:
Fibrous reactivation of fibrous
osteoma and fur-
ther degeneration: Report of a
case. J. Bone Joint Surg. 66A:1019, 1984.

H. R., and Barry, R. J.: The
fibrous dysplasia. J. Bone Joint
Surg. 66A:1019, 1984.

development of sarcoma in
the jaw after radium irradiation. J.
Bone Joint Surg. 37A:1019, 1955.

M. D.: Post-irradiation
osteosarcoma. J. Bone Joint Surg. 59A:1019, 1977.

Deformans Juvenilis
fibrosae. Langenbecks Arch.
Chir. 187:1, 1913.

W. C., and Beck, R. E.:
Fibrous dysplasia of the
skull with sarcoma: A case
report. J. Bone Joint Surg. 76:320, 1956.

tham, N. L., and Miller,
J.: Fibrous dysplasia. J.
Bone Joint Surg. 54A:1019, 1972.

Maligne Entartung bei Fi-
brosen. Langenbecks Arch.
Chir. 187:1, 1913.

om auf dem Boden einer Fi-
brosen (Jaffe Lichtenstein).
Langenbecks Arch. Chir. 187:1, 1913.

and Tumorous Conditions of
the Bone. Philadelphia, Lea and Febiger,
1913.

E. F., and Gottlieb, L. I.:
Osteosarcoma arising in fibrous
dysplasia. J. Bone Joint Surg. 72:353, 1979.

J. D., and Harris, A. H.:
Fibrous dysplasia of the facial bones. Am. J. Surg. 102:835, 1961.

47. Kragh, L. V., Dahlin, D. C., and Eric, J. B.: Osteogenic sarcoma of jaws and facial bones. Am. J. Surg. 96:496, 1958.
48. Lichtenstein, L.: Polyostotic fibrous dysplasia. Arch. Surg. 36:874, 1938.
49. Lichtenstein, L.: Bone Tumors, ed. 5. St. Louis, C. V. Mosby, 1977, pp. 405-415.
50. Lichtenstein, L., and Jaffe, H. L.: Fibrous dysplasia of bone. Arch. Path. Lab. Med. 33:777, 1942.
51. Liu, J., Hudkins, P. G., Sweet, R. G., and Unni, K. K.: Bone sarcomas associated with Ollier's disease. Cancer 59:1376, 1987.
52. Milgram, J. W.: Malignant degeneration of polyostotic fibrous dysplasia of bone. Bull. Hosp. Jt. Dis. Orthop. Inst. 36:137, 1975.
53. Mirra, J. M., Bullough, P. G., Marcove, R. C., Jacobs, B., and Huvos, A. G.: Malignant fibrous histiocytoma and osteosarcoma in association with bone infarcts. J. Bone Joint Surg. 56A:932, 1974.
54. Mogensen, E. T.: Fibrous dysplasia of bone: Report of an unusual case with endocrine disorders. Acta Med Scand. 161:435, 1958.
55. Perkinson, N. G., and Higinbotham, N. L.: Osteogenic sarcoma arising in polyostotic fibrous dysplasia. Report of a case. Cancer 8:396, 1955.
56. Platt, H.: Sarcoma in abnormal bones. Br. J. Surg. 34:232, 1947.
57. Pons, A., Arlet, J., Alibelli, M. J., et al: Deux cas de dégénérescence maligne osseuse sur dysplasie fibreuse des os. J. Radiol. Electrol. Med. Nucl. 55:768, 1974.
58. Portis, R. B.: Unusual skeletal fibrodysplasia and cortical bony defects in a patient who succumbed to osteogenic sarcoma of the scapula. Bull. Hosp. Jt. Dis. Orthop. Inst. 17:305, 1956.
59. Pracke, T., Kregci, J., and Jirava, E.: Sarcomatous transformation in fibrous dysplasia of bone. Acta Chir. Orthop. Traumatol. Cech. 35:9, 1968.
60. Pritchard, J. E.: Fibrous dysplasia of the bones. Am. J. Med. Sci. 222:313, 1951.
61. Riddell, D. M.: Malignant change in fibrous dysplasia: Report of a case. J. Bone Joint Surg. 46B:251, 1964.

62. Roze, R. P., Mazabraud, A., and Semet, P.: Dysplasie fibreuse des os et myxomes des tissus mous: Dégénérescence sarcomateuse localisée. J. Radiol. Electrol. Med. Nucl. 48:527, 1967.
63. Rubin, P., Andrews, J. R., Swarm, R., and Gump, H.: Radiation induced dysplasia of bone. AJR 82:206, 1959.
64. Sabans, A. O., Dahlin, D. C., Childs, D. S., and Ivins, J. C.: Post-radiation sarcoma of bone. Cancer 9:528, 1956.
65. Schwartz, D. T., and Alpert, M.: The malignant transformation of fibrous dysplasia. Am. J. Med. Sci. 247:1, 1964.
66. Sethi, R. S., Climie, A. R. W., and Tuttle, W. M.: Fibrous dysplasia of the rib with sarcomatous change. J. Bone Joint Surg. 49A:183, 1962.
67. Slow, I. N., Stern, D., and Freidman, E. W.: Osteogenic sarcoma arising in a pre-existing fibrous dysplasia: Report of a case. Oral Surg. 29:126, 1971.
68. Smith, A. R., and Belcher, D.: Malignant change in fibrous dysplasia: A case report. Ohio State Med. J. 65:826, 1969.
69. Sutro, C. J.: Osteogenic sarcoma of the tibia in a limb affected with fibrous dysplasia. Bull. Hosp. Jt. Dis. Orthop. Inst. 12:217, 1951.
70. Tanner, H. C., Dahlin, D. C., and Childs, D. S.: Sarcoma complicating fibrous dysplasia: Probable role of radiation therapy. Oral Surg. 14:837, 1961.
71. Trubnikov, V. F., and Skoblin, A. P.: Transformation of the local fibroosteodystrophy into a sarcoma. Ortop. Travmatol. Protez. 17:53, 1958.
72. Unni, K. K., and Dahlin, D. C.: Premalignant tumors and conditions of bone. Am. J. Surg. Pathol. 3:47, 1979.
73. Vahkurkina, A. M.: Malignant osteoblastoma developing on the background of fibrous osteodysplasia. Arch. Pathol. Lab. Med. 20:18, 1958.
74. Van Horn, P. E., Johnson, E. W., and Dahlin, D. C.: Fibrous dysplasia of the femur with sarcomatous change. Am. J. Orthop. 5:165, 1963.
75. Yannopoulos, K., Bom, A. F., Griffiths, C. O., and Crikelair, G. F.: Osteosarcoma arising in fibrous dysplasia of the facial bones: Case report and review of literature. Am. J. Surg. 107:556, 1964.