

NIH RELAIS Document Delivery

NIH-10098646

NIH -- W1 J05896

PAMELA GEHRON ROBEY
CSDB/NIDR/NIH Bldng 30 Rm 228
30 CONVENT DRIVE MSC 4320
BETHESDA, MD 20892

ATTN:	SUBMITTED:	2001-12-28 05:22:13
PHONE: 301-496-4563	PRINTED:	2001-12-28 12:01:33
FAX: 301-402-0824	REQUEST NO.:	NIH-10098646
E-MAIL:	SENT VIA:	LOAN DOC 5385348

NIH	Fiche to Paper	Journal
TITLE:	JOURNAL OF CLINICAL PATHOLOGY	
PUBLISHER/PLACE:	BMJ Pub. Group, London,	
VOLUME/ISSUE/PAGES:	1993 Oct;46(10):961-2	961-2
DATE:	1993	
AUTHOR OF ARTICLE:	Blackwell JB	
TITLE OF ARTICLE:	Mesenchymal chondrosarcoma arising in fibrous dysp	
ISSN:	0021-9746	
OTHER NOS/LETTERS:	Library reports holding volume or year 0376601 8227418	
SOURCE:	PubMed	
CALL NUMBER:	W1 J05896	
REQUESTER INFO:	AB424	
DELIVERY:	E-mail: probey@DIR.NIDCR.NIH.GOV	
REPLY:	Mail:	

NOTICE: THIS MATERIAL MAY BE PROTECTED BY COPYRIGHT LAW (TITLE 17, U.S. CODE)

-----National-Institutes-of-Health,-Bethesda,-MD-----

Mesenchymal chondrosarcoma arising in fibrous dysplasia of the femur

J B Blackwell

Abstract

The occurrence of mesenchymal chondrosarcoma in an area of fibrous dysplasia in the upper femur of a 28 year old man is reported. It is believed that this is the first documented example of such an association. A further unusual feature is the presence of benign giant cells in the mesenchymal chondrosarcomatous component.

(J Clin Pathol 1993;46:961-962)

Mesenchymal chondrosarcoma is rare malignant tumour of either bone or soft tissue with a peak incidence in the second and third decades.

Fibrous dysplasia is a common disorder of bone which is monostotic in 80% of patients and has a peak age for diagnosis in the first two decades.

Malignant transformation in fibrous dysplasia is a rare but well recognised complication, with osteosarcoma, fibrosarcoma, and chondrosarcoma the tumours most commonly found in that order of frequency.

It is believed that this is the first report of mesenchymal chondrosarcoma in association with fibrous dysplasia.

Case report

A 28 year old Afghan man presented to a refugee hospital in Pakistan because he was unable to walk. He gave a history of having had increasing difficulty in walking over several years.

Biopsy specimens were taken from the upper and lower components of the lesion and disarticulation planned. A visiting surgeon brought the specimens to Australia as no histopathological facilities were available on site.

Radiological findings

There was a pathological fracture of the right neck of femur (fig 1). Almost complete destruction of the bony trabeculae in the upper femur and intertrochanteric region was seen and this destructive process extended into the head of femur where only a thin rim of cortical bone remained. On the lateral aspect of the upper femur the cortex had been breached and there was some soft tissue extension of tumour.

Material may be protected by copyright law (Title 17, U.S. Code)

The process extended into the upper femoral shaft where a thin zone of reactive sclerosis was seen around the inferior margin. A ground glass appearance was noted, but this may have been, at least in part, due to film type and suboptimal processing. The superior margin of the tumour was less well defined and there was permeated bone destruction extending into the base of the greater trochanter.

The margin of the acetabular fossa was thin and the patient had probably not been weightbearing for a considerable time.

Pathology

In the inferior part of the lesion there were changes typical of fibrous dysplasia, with multiple small islands of woven bone in a background of benign fibrous tissue (fig 2). The biopsy specimen from the upper part of the lesion showed highly cellular tissue composed of cells with ovoid or occasionally elongated nuclei and numerous mitoses. Isolated cell necrosis was present. Plentiful benign

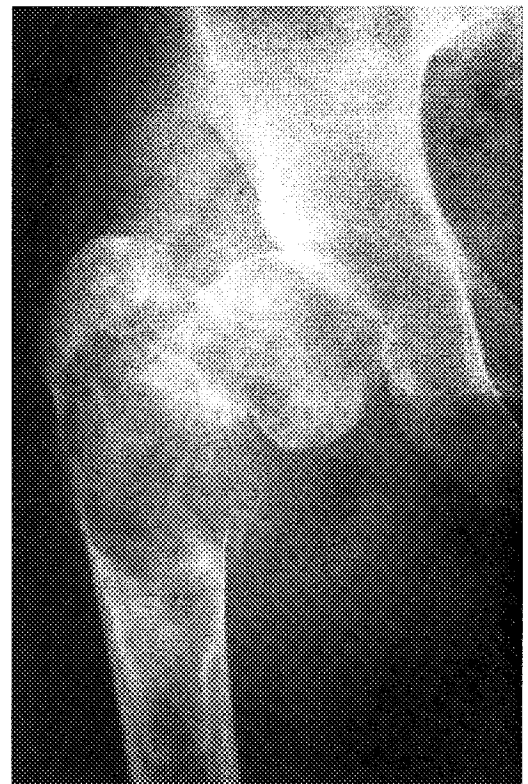

Figure 1 Destructive and lytic lesion in upper right femur with pathological fracture. In lower third margin is well demarcated.

St John of God
Hospital, 175
Cambridge St,
Subiaco, Western
Australia 6008
J B Blackwell

Correspondence to:
J B Blackwell

Accepted for publication
17 May 1993

Figure 2 Area of fibrous dysplasia with small islands of bone in moderately cellular fibrous tissue.

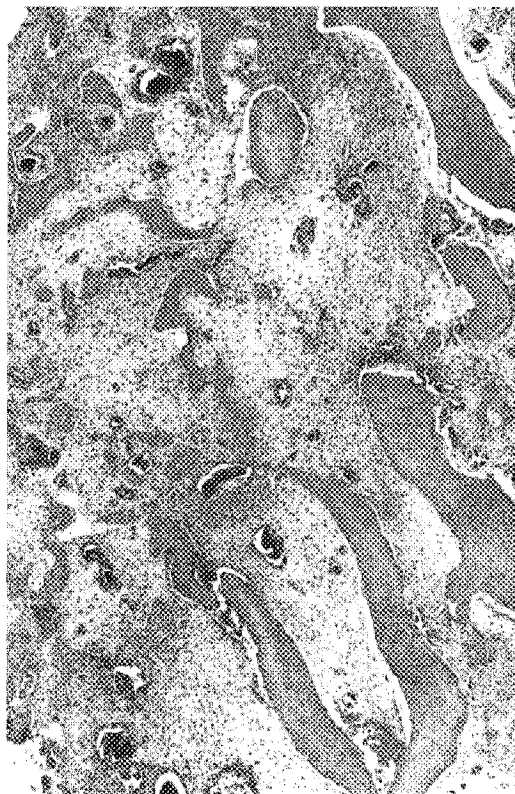

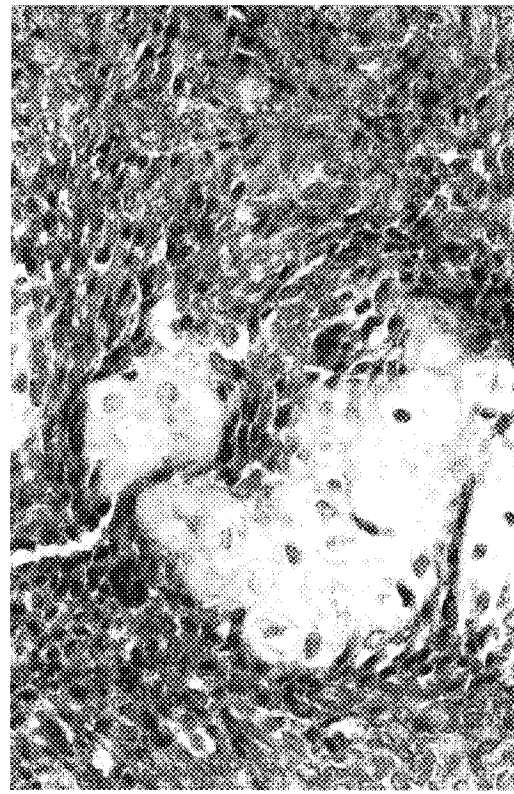

Figure 4 Cartilage island in spindle cell tumour.

multinucleated giant cells were scattered throughout the lesion (fig 3) and some of these lined large vascular spaces. Scattered throughout the lesional tissue were small islands of fairly mature cartilage which was devoid of nuclear atypia (fig 4).

Mesenchymal chondrosarcoma arising in fibrous dysplasia was diagnosed.

Figure 3 Benign multinucleated giant cells.



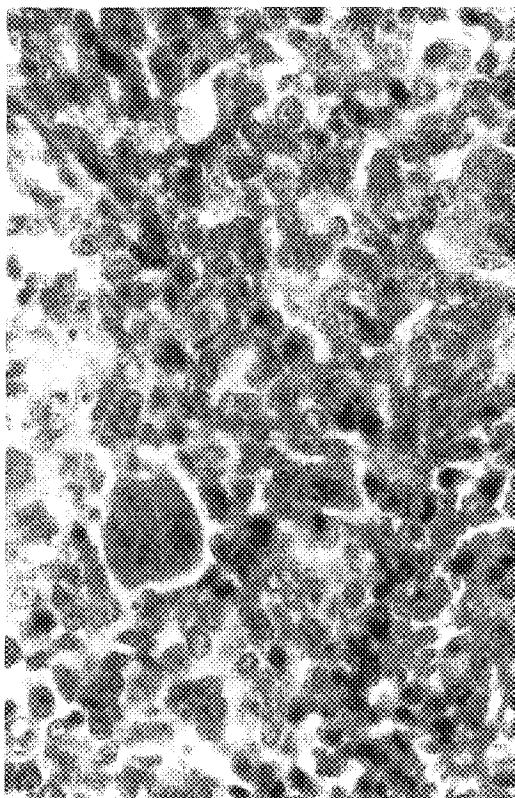

Discussion

The histological features in this case were not those of a classic mesenchymal chondrosarcoma, but after careful consideration this was the preferred diagnosis of four pathologists experienced in bone tumour pathology.

In the differential diagnosis chondroblastoma with secondary aneurysmal bone cyst was considered because of the presence of cartilage and the benign multinucleated giant cells, but the stromal cells were not typical and there was excessive cellularity and a high mitotic rate. This diagnosis did not correlate with the radiological findings.

Benign multinucleated giant cells are not a recognised feature of mesenchymal chondrosarcoma but they have been described.¹

Malignant transformation in fibrous dysplasia is a rare but well recognised complication. In a review of the published findings in 1988, Yabut *et al*² found 83 such cases.

Osteosarcoma, with 40 cases, was the most common, followed by fibrosarcoma ($n = 22$), and chondrosarcoma ($n = 11$). No case of mesenchymal chondrosarcoma was documented. Patients developing sarcoma were usually in the third or fourth decade and the common sites were craniofacial, femur, and tibia.

I thank Mr T Keenan for making available the surgical specimen, Dr I Morrison for radiological interpretation, and Dr AJ Malcolm for review of the pathology. Ms L West typed the manuscript.

1 Scheithauer BW, Rubinstein LJ. Meningeal mesenchymal chondrosarcoma. *Cancer* 1978;42:2744-52.

2 Yabut SM Jr, Kenan S, Sissons HA, Lewis MM. Malignant transformation of fibrous dysplasia. A case report and review of the literature. *Clin Orthop* 1988; 228:281-9.