

# NIH RELAIS Document Delivery

NIH-10082332

NIH -- W1 CL761

PAMELA GEHRON ROBEY  
CSDB/NIDR/NIH Bldng 30 Rm 228  
30 CONVENT DRIVE MSC 4320  
BETHESDA, MD 20892

ATTN:	SUBMITTED:	2001-12-03 15:12:39
PHONE: 301-496-4563	PRINTED:	2001-12-04 11:12:56
FAX: 301-402-0824	REQUEST NO.:	NIH-10082332
E-MAIL:	SENT VIA:	LOAN DOC 5178833

NIH	Fiche to Paper	Journal
TITLE:	CLINICAL ORTHOPAEDICS AND RELATED RESEARCH	
PUBLISHER/PLACE:	J B Lippincott Philadelphia Pa	
VOLUME/ISSUE/PAGES:	1989 Oct;(247):272-8 272-8	
DATE:	1989	
AUTHOR OF ARTICLE:	Bridge JA; Rosenthal H; Sanger WG; Neff JR	
TITLE OF ARTICLE:	Desmoplastic fibroma arising in fibrous dysplasia.	
ISSN:	0009-921X	
OTHER NOS/LETTERS:	Library reports holding volume or year 0075674 2676299	
SOURCE:	PubMed	
CALL NUMBER:	W1 CL761	
REQUESTER INFO:	AB424	
DELIVERY:	E-mail: probey@DIR.NIDCR.NIH.GOV	
REPLY:	Mail:	

NOTICE: THIS MATERIAL MAY BE PROTECTED BY COPYRIGHT LAW (TITLE 17, U.S. CODE)

-----National-Institutes-of-Health,-Bethesda,-MD-----

# Desmoplastic Fibroma Arising in Fibrous Dysplasia

## Chromosomal Analysis and Review of the Literature

JULIA A. BRIDGE, M.D., HOWARD ROSENTHAL, M.D., WARREN G. SANGER, PH.D.,  
AND JAMES R. NEFF, M.D.

A desmoplastic fibroma of bone arose in the fibula of a 17-year-old boy with fibrous dysplasia. This may be the second case of this rare histopathologic association reported in the literature. Benign bone tumors have not previously been subjected to cytogenetic analysis. Analysis of this case revealed a primary abnormal clone trisomic for both chromosomes 3 and 5 and two subclones, one trisomic for chromosome 3 and one trisomic for chromosome 5. This case may also present the first description of nonrandom karyotypic abnormalities in a benign neoplasm of bone.

Fibrous dysplasia of bone was described by Jaffe<sup>8</sup> as a skeletal disorder in which fibroosseous tissue is produced in the cancellous portion of the bone. It is a common lesion and was classified by Lichtenstein and Jaffe<sup>9</sup> as a congenital or developmental anomaly due to a disturbance of the bone-forming mesenchyme. Benign entities arising in bone affected with fibrous dysplasia are almost nonexistent. West *et al.*<sup>22</sup> described the only distinct benign lesion, a desmoplastic fibroma of bone (DFB), known to arise in bone affected with fibrous dysplasia.

From the Departments of Pathology and Oncology and of Orthopaedic Surgery, University of Kansas Medical Center, Kansas City, Kansas, and the Departments of Pediatrics and Pathology, University of Nebraska Medical Center, Omaha, Nebraska.

Reprint requests to Julia A. Bridge, M.D., Department of Pathology and Oncology, 2028 Wahl Hall West, University of Kansas Medical Center, 39th and Rainbow Blvd., Kansas City, KS 66103.

Received: July 14, 1988.

Recently, several benign and malignant soft-tissue tumors have been shown to have characteristic chromosomal aberrations, which are important both diagnostically and in understanding the molecular pathogenesis of these neoplasms.<sup>16</sup> Few reports exist describing cytogenetic abnormalities in primary malignant bone tumors, and there are no reports of cytogenetic analysis of benign bone tumors. The authors report the second known case of a DFB arising in bone affected with fibrous dysplasia. A review of DFB arising in fibrous dysplasia and a chromosomal analysis of this tumor are presented.

### CASE REPORT

A 17-year-old white boy presented with persistent left lateral knee pain. Four days prior to seeking medical attention, the patient had sustained a valgus-producing force to his left knee while playing football. A physical examination demonstrated no soft-tissue mass. Roentgenograms demonstrated a fusiform expansion of the proximal one third of the fibula with cortical thinning and a trabeculated appearance (Fig. 1).<sup>13</sup> Magnetic resonance imaging confirmed the absence of soft-tissue extension. An excisional biopsy of the proximal fibula was performed (Fig. 2).

The specimen consisted of a portion of fibula measuring 3.0 × 17.5 cm in greatest dimension. A 9-cm firm, white homogeneous lesion was present within the marrow of the midshaft of the specimen. Microscopically, there were areas of misshapen trabeculae interspersed with fibrous tissue

# Fibrous Dysplasia

## Literature

W. G. SANGER, PH.D.,

al benign and malignant have been shown to have chromosomal aberrations, but both diagnostically and the molecular pathogenesis is.<sup>16</sup> Few reports exist describing abnormalities in primary bone tumors, and there are genetic analysis of benign authors report the second DFB arising in bone affected fibrosis. A review of DFB arising and a chromosomal abnormality are presented.

## REPORT

A boy presented with persistent pain. Four days prior to admission, the patient had sustained force to his left knee. A physical examination revealed a soft-tissue mass. Roentgenogram showed a fusiform expansion of the shaft of the fibula with cortical thinning and a scalloped appearance (Fig. 1).<sup>13</sup> Imaging confirmed the abnormality. An excisional biopsy of the fibula was performed.

A portion of fibula was obtained in greatest dimension. A homogeneous lesion was present in the midshaft of the specimen, there were areas of interspersed with fibrous tissue



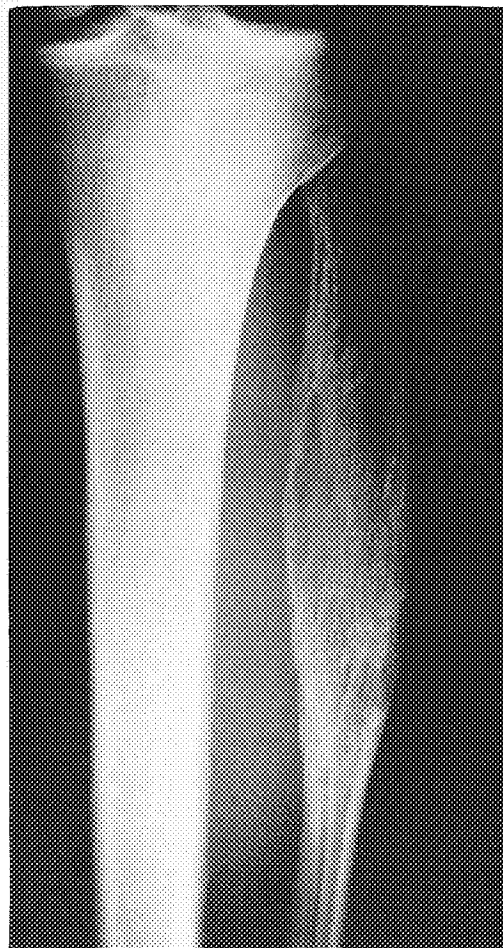

FIG. 1. A roentgenogram demonstrating the anteroposterior projection of a fusiform expansile lesion involving the proximal metaphyseal region of the left fibula in a 17-year-old boy.

(Fig. 3) and other areas dominated by small fibroblasts with intercellular material rich in collagen and lacking bony trabeculae (Fig. 4). A random mixture of these two lesions was seen (Fig. 5). Consultation with another physician at a cancer center confirmed the diagnosis of a DFB arising in fibrous dysplasia.<sup>6</sup> A portion of this specimen was studied cytogenetically.

## MATERIALS AND METHODS

A 1-cm<sup>3</sup> specimen sample was obtained directly from surgery and placed into Roswell Park Me-

morial Institute 1640 media (Gibco, Grand Island, New York) supplemented with 20% fetal bovine serum and antibiotics. The specimen was disaggregated, and cultures were prepared using the technique described by Gibas *et al.*<sup>3</sup> The specimen was harvested following ten days of incubation. Twelve hours prior to the initiation of harvest, cells were exposed to colcemid (0.02 µg/ml), followed by centrifugation, removal of the supernatant, and incubation in hypotonic solution composed of 0.074 M KCl for 30 minutes. Subsequently, the cells were fixed three times with methanol/glacial acetic acid (3:1), and the cell suspension was dropped onto cold, wet slides and G-banded according to the method of Yunis.<sup>24</sup>

## RESULTS

Twenty metaphase cells were analyzed. Of these, 11 cells were chromosomally normal. Of the remaining cells, three abnormal clones were detected: three cells were trisomic for chromosome 3, three trisomic for chromosome 5, and three trisomic for both chromosomes 3 and 5 (46,XY/47,XY,+3/47,XY,+5/48,XY,+3,+5). The abnormal clones trisomic for chromosomes 3 and 5 are most likely subclones derived from the primary abnormal clone trisomic for both chromosomes 3 and 5. Definition of the clones was difficult, however, because a few of the cells also contained several random abnormalities. A representative karyotype of one of the metaphase cells trisomic for chromosome 3 is presented in Figure 6.

## DISCUSSION

Fibrous dysplasia is a common nonneoplastic fibroosseous lesion of bone. Harris *et al.*<sup>4</sup> and Reed<sup>14</sup> emphasized that it may represent a maturation defect of coarse fiber bone to lamellar bone. In a study of 69 cases, Schlumberger<sup>17</sup> demonstrated that the most common sites of skeletal involvement were the ribs, femur, tibia, maxilla, and calvarium.

Infrequently, malignancy may supervene in fibrous dysplasia of bone. Osteosarcoma,

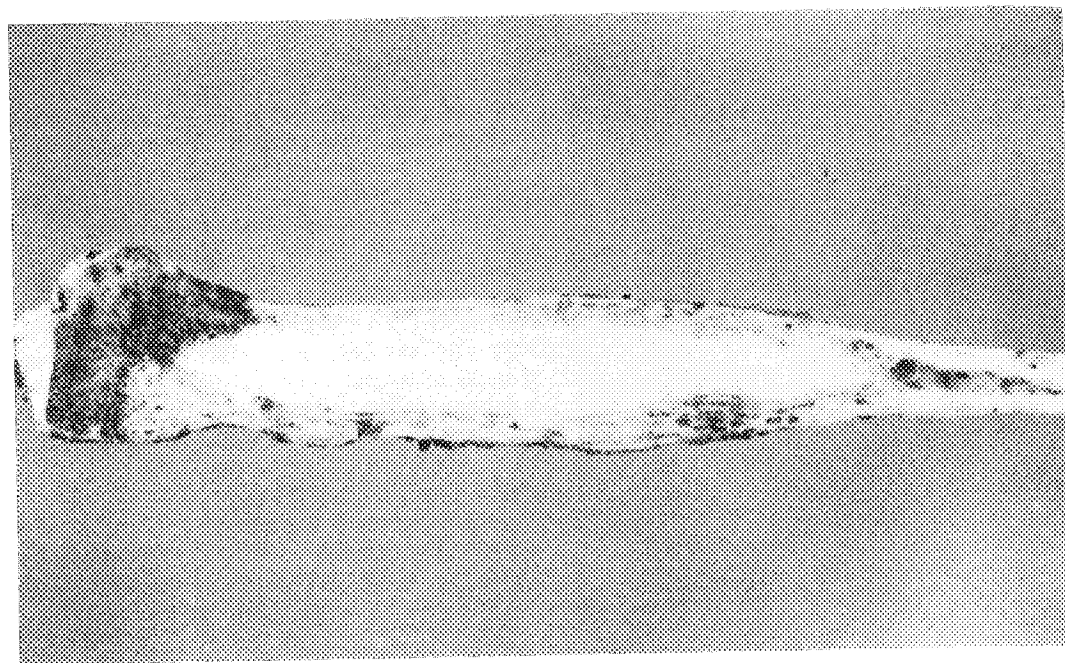

FIG. 2. The excisional biopsy of the proximal fibula demonstrating a white homogeneous lesion present within the medullary canal of the specimen. (Original magnification,  $\times 25$ .)

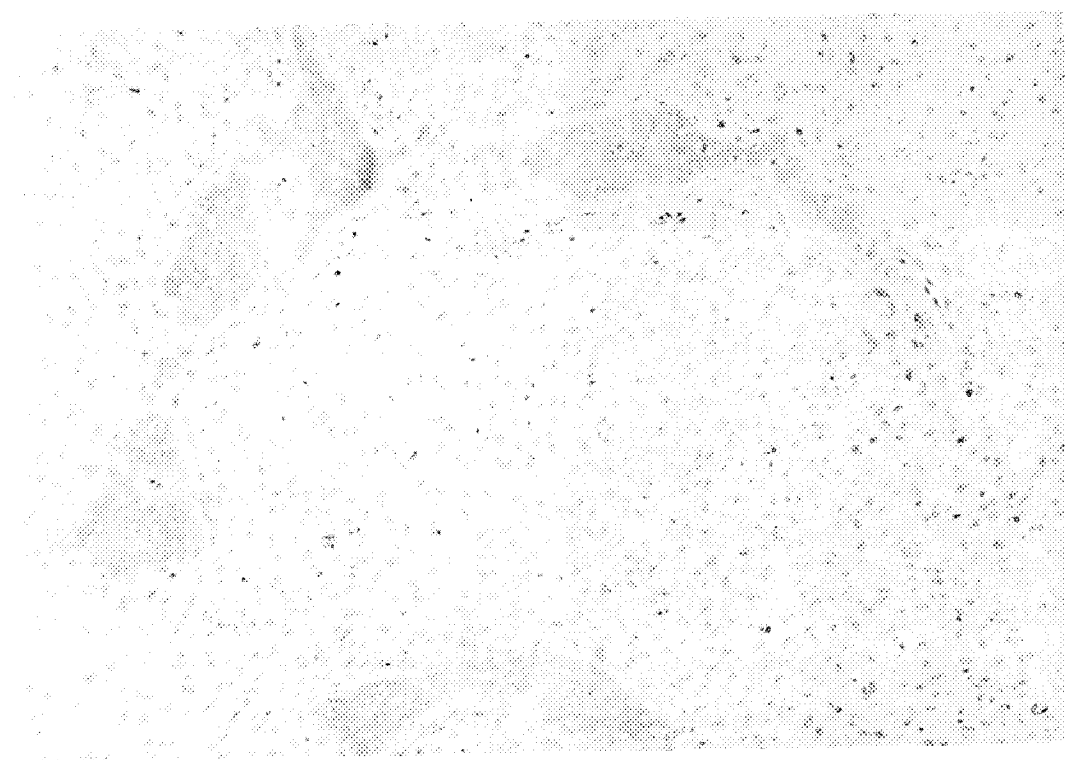

FIG. 3. Misshapen bony trabeculae with intervening cellular fibrous tissue characteristic of fibrous dysplasia. Osteoblastic rimming is not present. (Stain, hematoxylin and eosin; original magnification,  $\times 150$ .)



white homogeneous lesion  
(n,  $\times 25$ .)



ue characteristic of fibrous  
sin; original magnification,

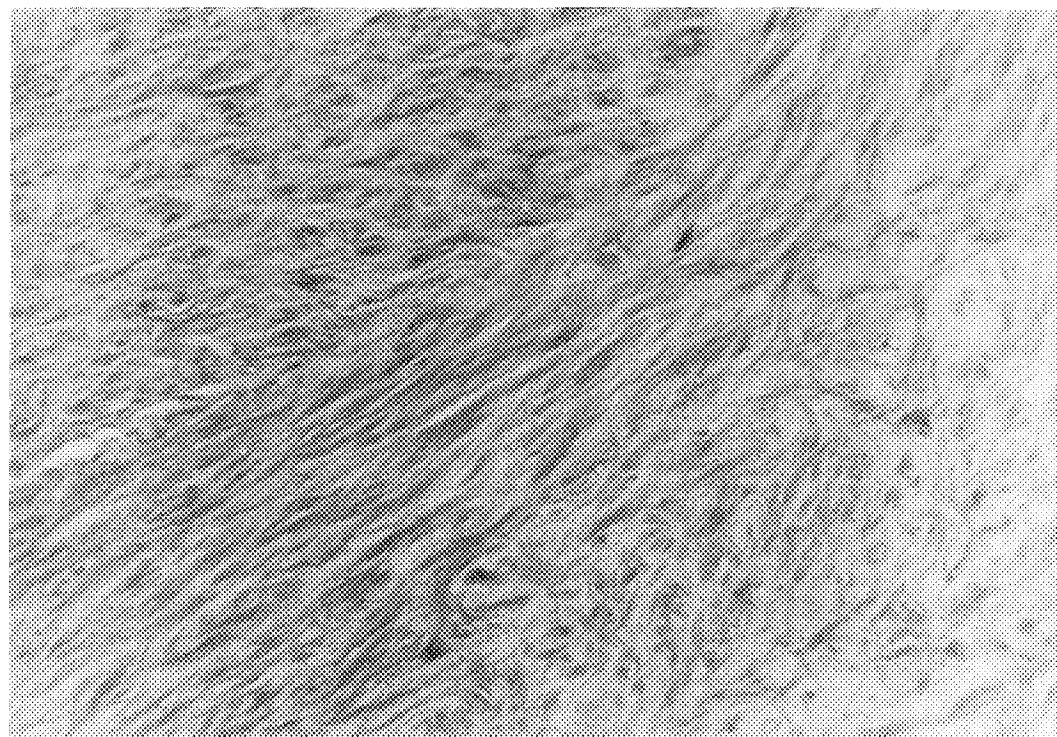

FIG. 4. Well-differentiated, slightly cellular fibrous tissue with thick hyalinized collagen fibers characteristic of desmoplastic fibroma. (Stain, hematoxylin and eosin; original magnification,  $\times 220$ .)

fibrosarcoma, and chondrosarcoma are the most commonly reported associated sarcomas.<sup>7</sup> Association with other histologically distinct benign lesions is extremely rare. In the present case, the occurrence of a desmoplastic fibroma of the fibula in a 17-year-old boy was associated with monostotic fibrous dysplasia of the same bone. Only one other case with this association has been described.<sup>22</sup>

In both the present case and the previously reported case of DFB arising in fibrous dysplasia, the lesions occurred in symptomatic young adult males with roentgenographically evident, centrally destructive lesions of the bone. These lesions demonstrated increased uptake on the bone scan. In the present case, however, the lesion was localized to the med-

ullary canal of the fibula as opposed to the previously reported patient in whom soft-tissue extension of a mass involving the pubis and ilium was present. Neither patient has had a history of other bone problems, endocrinologic abnormalities, or unusual pigmentation.

Since the mutational theory of cancer was formulated at the turn of this century, chromosomal changes have been implicated as the etiologic and/or pathogenetic factors in carcinogenesis. In the past few years, knowledge concerning chromosomal aberrations in mesenchymal tumors has increased. Several of these tumors, including Ewing's sarcoma, synovial sarcoma, and myxoid liposarcoma, have demonstrated specific cytogenetic abnormalities.<sup>1,2,10,18,19,21,23</sup> These





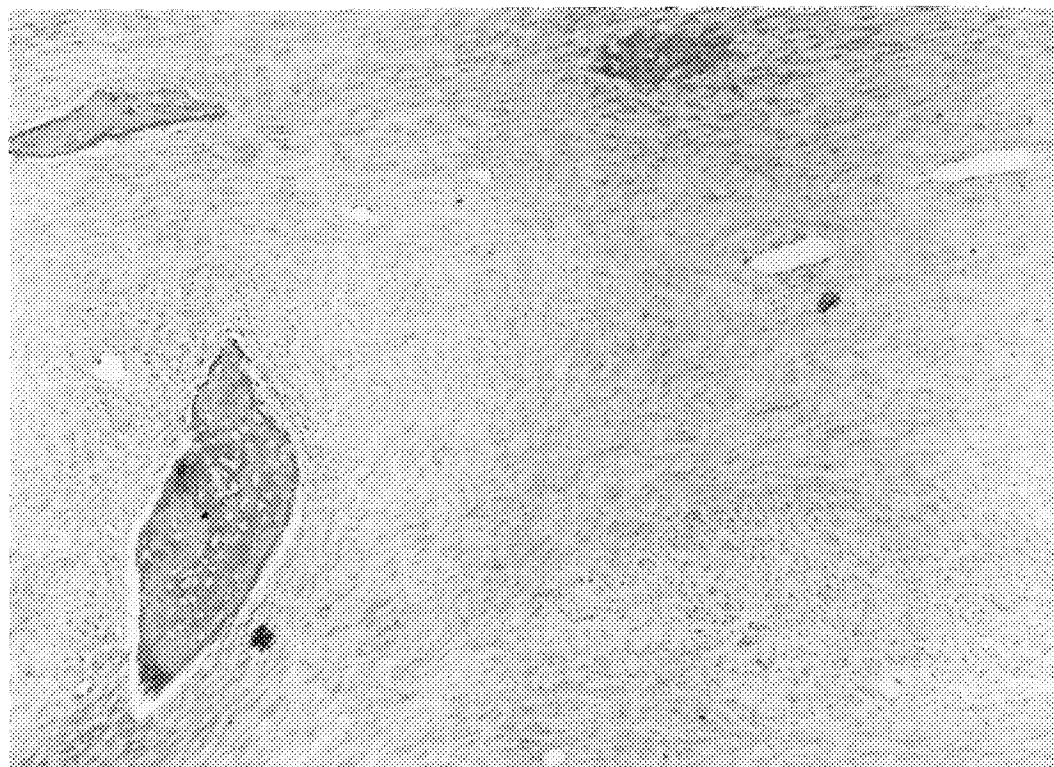

FIG. 5. A random mixture of the fibrous dysplasia (upper left corner) and the desmoplastic fibroma (lower right corner). (Stain, hematoxylin and eosin; original magnification,  $\times 100$ .)

cytogenetic abnormalities have been useful in establishing a diagnosis when there is difficulty with conventional histologic approaches and in providing insight into the histogenesis of many of these tumors.

Cytogenetic studies of primary malignant bone tumors are few.<sup>1,11,21,23</sup> There are no reports of chromosome findings in primary benign bone tumors. Although the majority of tumors studied in the literature with specific chromosomal aberrations are malignant, several benign tumors have also demonstrated specific chromosomal changes. A documented example is the reciprocal translocation  $t(3;12)(q27-28;q13-14)$  in benign lipomas.<sup>5,20</sup> The presence of this specific translocation in lipoma but not in liposar-

coma serves as an additional useful diagnostic tool because of the difficult overlapping morphologic features seen in lipoma versus well-differentiated liposarcoma.

Cytogenetic analysis of this DFB arising in fibrous dysplasia revealed a primary abnormal clone that was trisomic for chromosomes 3 and 5 in three of 20 cells analyzed. Furthermore, six additional cells appeared to have been derived from the primary clone; three were trisomic for chromosome 3 only, and the other three were trisomic for chromosome 5 only. These six cells most likely represent subclones. Although the above abnormalities were clonal, the variation from cell to cell was substantial, indicating several random abnormalities as well.



and the desmoplastic fibroma  
( $\times 100$ .)

additional useful diagnos-  
the difficult overlapping  
res seen in lipoma versus  
liposarcoma.  
analysis of this DFB arising in  
revealed a primary abnor-  
as trisomic for chromo-  
three of 20 cells analyzed.  
Additional cells appeared to  
from the primary clone;  
for chromosome 3 only,  
e were trisomic for chro-  
these six cells most likely  
s. Although the above ab-  
normal, the variation from  
stantial, indicating several  
ities as well.

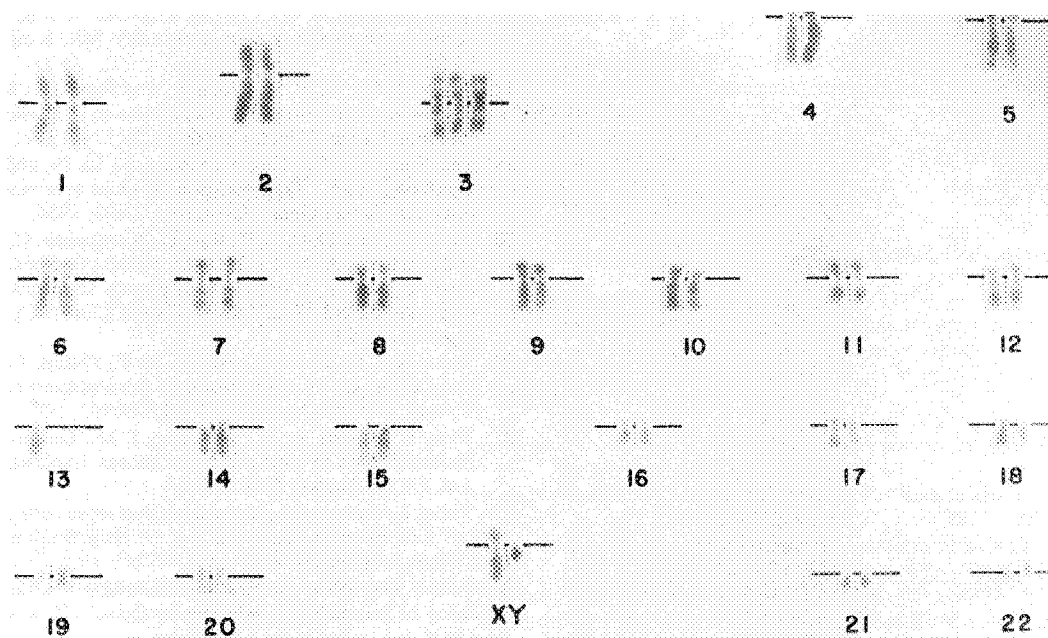

FIG. 6. Representative karyotype, trisomic for chromosome 3.

Benign tumors are not generally associated with clonal chromosome abnormalities. However, clonal chromosome abnormalities have been reported in association with lipomas, meningiomas, and colonic adenomas.<sup>5,12,15,20,25</sup> The authors have studied a chondromyxoid fibroma of bone that demonstrated both structural and numerical chromosomal aberrations. An identical numerical abnormality (trisomy 5) was shared by the DFB arising in fibrous dysplasia and the chondromyxoid fibroma of bone. Additional cases must be studied to determine the significance of these findings. The observation of a clonal abnormality in this DFB arising in fibrous dysplasia may represent another benign state associated with a specific chromosomal change. It is not known if malignancies will develop in individuals who have been identified as having a clonal chromosome abnormality in a histologically benign lesion.

#### ACKNOWLEDGMENTS

The authors would like to thank D. Carnes and B. Shaffer for their expert technical assistance and D. Friesen and D. Lark for their expert photographic assistance.

#### REFERENCES

1. Aurias, A., Rimbaut, C., Buffe, D., Dubousset, J., and Mazabraud, A.: Chromosomal translocations in Ewing's sarcoma. *N. Engl. J. Med.* 309:496, 1983.
2. Bridge, J. A., Bridge, R. S., Borek, D. A., Shaffer, B., and Norris, C. W.: X:18 translocation in orofacial synovial sarcoma. *Cancer* 62:935, 1988.
3. Gibas, L., Gibas, Z., and Sandberg, A. A.: Technical aspects of cytogenetic analysis of human solid tumors. *Karyogram* 10:25, 1984.
4. Harris, W. H., Dudley, H. R., and Barry, R. J.: The natural history of fibrous dysplasia. *J. Bone Joint Surg.* 44A:207, 1962.
5. Heim, S., Mandahl, N., Kristoffersson, U., Mitelman, F., Rooser, B., Rydholm, A., and Willen, H.: Reciprocal translocation t(3;12)(q27;q13) in lipoma. *Cancer Genet. Cytogenet.* 23:301, 1986.
6. Huvo, A. G.: Personal communication, 1987.
7. Huvo, A. G., Higinbotham, N. L., and Miller, T. R.: Bone sarcomas arising in fibrous dysplasia. *J. Bone Joint Surg.* 54A:1047, 1972.
8. Jaffe, H. L.: Tumors and Tumorous Conditions of

- the Bone and Joints. Philadelphia, Lea & Febiger, 1958.
9. Lichtenstein, L., and Jaffe, H. L.: Fibrous dysplasia of bone. A condition affecting one, several or many bones, the graver cases of which may present abnormal pigmentation of skin, premature sexual development, hyperthyroidism, or still other extraskeletal abnormalities. *Arch. Pathol.* 33:777, 1942.
  10. Limon, J., Turc-Carel, C., Dal Cin, P., Rao, U., and Sandberg, A. A.: Recurrent chromosome translocations in liposarcoma. *Cancer Genet. Cytogenet.* 22:93, 1986.
  11. Mandahl, N., Heim, S., Kristoffersson, U., Mitelman, F., Rydholm, A., Rooser, B., and Willen, H.: Multiple cytogenetic abnormalities in a case of osteosarcoma. *Cancer Genet. Cytogenet.* 23:257, 1986.
  12. Mark, J.: Chromosomal patterns in human meningiomas. *Eur. J. Cancer* 6:489, 1970.
  13. Rabhan, W. N., and Rosai, J.: Desmoplastic fibroma. Report of ten cases and review of the literature. *J. Bone Joint Surg.* 50A:487, 1968.
  14. Reed, R. J.: Fibrous dysplasia of bone. A review of 25 cases. *Arch. Pathol.* 75:480, 1963.
  15. Reichmann, A., Martin, P., and Levin, B.: Chromosomal banding patterns in human large bowel adenomas. *Hum. Genet.* 70:28, 1985.
  16. Sandberg, A. A., and Turc-Carel, C.: The cytogenetics of solid tumors. *Cancer* 59:387, 1987.
  17. Schlumberger, H. G.: Fibrous dysplasia of single bones (monostotic fibrous dysplasia). *Mil. Surg.* 99:504, 1946.
  18. Smith, S., Reeves, B. R., Wong, L., and Fisher, C.: A consistent chromosome translocation in synovial sarcoma. *Cancer Genet. Cytogenet.* 26:179, 1987.
  19. Turc-Carel, C., Dal Cin, P., Limon, J., Li, F., and Sandberg, A. A.: Translocation X;18 in synovial sarcoma. *Cancer Genet. Cytogenet.* 23:93, 1986.
  20. Turc-Carel, C., Dal Cin, P., Rao, U., Karakousis, C., and Sandberg, A. A.: Cytogenetic studies of adipose tissue tumors: I. A benign lipoma with reciprocal translocation t(3;12)(q28;q14). *Cancer Genet. Cytogenet.* 23:283, 1986.
  21. Turc-Carel, C., Phillip, I., Berger, M. P., Phillip, T., and Lenoir, G. M.: Chromosomal translocation in Ewing's sarcoma. *N. Engl. J. Med.* 390:497, 1983.
  22. West, R., Huvos, A. G., and Lane, J. M.: Desmoplastic fibroma of bone arising in fibrous dysplasia. *Am. J. Clin. Pathol.* 79:630, 1983.
  23. Yunis, E.: Ewing's sarcoma and related small round cell neoplasms in children. *Am. J. Surg. Pathol.* 10[Suppl. 1]:54, 1986.
  24. Yunis, J. J.: New chromosome techniques in the study of human neoplasia. *Hum. Pathol.* 12:540, 1981.
  25. Zang, K. D., and Singer, H.: Chromosomal constitution of meningiomas. *Nature* 216:84, 1967.