

NIH RELAIS Document Delivery

NIH-10082499

NIH -- W1 CL71

JANICE LEE
NIDCR/NIH, bldg 30, rm 229
Bethesda, MD 20892

ATTN:	SUBMITTED:	2001-12-03 17:17:21
PHONE: 301-435-1674	PRINTED:	2001-12-04 10:32:06
FAX: -	REQUEST NO.:	NIH-10082499
E-MAIL:	SENT VIA:	LOAN DOC
		5181628

NIH	Fiche to Paper	Journal
TITLE:	CLINICAL GENETICS	
PUBLISHER/PLACE:	Munksgaard. Copenhagen,	
VOLUME/ISSUE/PAGES:	1986 Apr;29(4):321-4	321-4
DATE:	1986	
AUTHOR OF ARTICLE:	Happle R	
TITLE OF ARTICLE:	The McCune-Albright syndrome: a lethal gene surviv	
ISSN:	0009-9163	
OTHER NOS/LETTERS:	Library reports holding volume or year	
	0253664	
	3720010	
SOURCE:	PubMed	
CALL NUMBER:	W1 CL71	
NOTES:	i do not have an ip address at this terminal.	
REQUESTER INFO:	JANICELEE	
DELIVERY:	E-mail: jlee@dir.nidcr.nih.gov	
REPLY:	Mail:	

NOTICE: THIS MATERIAL MAY BE PROTECTED BY COPYRIGHT LAW (TITLE 17, U.S. CODE)

-----National-Institutes-of-Health,-Bethesda,-MD-----

ularities inherited as an X-syndrome. *Proc. 2nd Int. Conf. on X-linked diseases*, Vienna (1961), Part I, 13.

Forssman & O. Lehmann (1974). Recessively inherited syndrome with mental deficiency and endocrine disorder. *Acta Paediatr. Scand.* 13, 13.

Forssman & H. Forssman (1974). Syndrome with mental deficiency and endocrine disorder. A patho-anatomical study. *Defic. Res.* 18, 317.

Frias, R. L. Julius & A. H. (1974). Primary hypogonadism in the Forssman-Lehmann syndrome. *J. Clin. Endocrinol.* 34, 63.

Genetics
Human Biology

The McCune-Albright syndrome: a lethal gene surviving by mosaicism

R. HAPPLE

Department of Dermatology, University of Münster, Münster, Federal Republic of Germany

In the McCune-Albright syndrome, fibrous dysplasia of bones and various forms of endocrine dysfunction are associated with multiple pigmented skin lesions. Examination of a 4-year-old female patient and comparison with photographs published in the literature revealed that the cutaneous pigmentation is arranged in a systematized pattern following the lines of Blaschko. Apparently, this pattern visualizes the dorso-ventral outgrowth of two different populations of cells during early embryogenesis. As all cases of the syndrome are sporadic, it is postulated that the disease is caused by an autosomal "dominant" lethal gene, leading to loss of the zygote in utero. Cells bearing the mutation can only survive when they are intermingled with normal cells. The mosaic may arise either from a gametic half chromatid mutation, or from an early somatic mutation. This concept offers an explanation for the scattered asymmetric distribution of bone lesions, and for the observation that the endocrinopathy may be either of central or peripheral origin, according to the random distribution of the mutant population of cells.

Received 21 August, accepted for publication 19 December 1985

Key words: Endocrine disorder; fibrous dysplasia of bones; lethal gene; lines of Blaschko; McCune-Albright syndrome; mosaicism; pigmentation disorder; skin defect.

The McCune-Albright syndrome is characterized by the triad of polyostotic fibrous dysplasia, cutaneous pigmentation, and endocrine dysfunction resulting in sexual precocity (McKusick 1983, No. 17480). The clinical signs and symptoms are very variable, and incomplete forms of the syndrome may occur (Grant & Martinez 1983). The etiology of the disease is unknown. There is no evidence of a hereditary basis since there is no convincing report of a family observation, except a report on monozygotic twins (Lemli 1977). Here the concept is proposed that the syndrome is caused by a dominant lethal gene defect surviving by mosaicism.

Etiological Concept

Evidence for Cutaneous Mosaicism

The pigmented lesions of the McCune-Albright syndrome have been described as café-au-lait spots with an irregular outline and irregular topography. Many authors have noted that the skin lesions display a linear or "segmental" distribution (Boenheim & McGavack 1952, Benedict et al. 1968, Warkany 1971), and that they often show a unilateral arrangement, strictly respecting the ventral midline (Frenk 1971, Ortonne et al. 1980).

One important fact, however, has not been noticed by previous authors. When

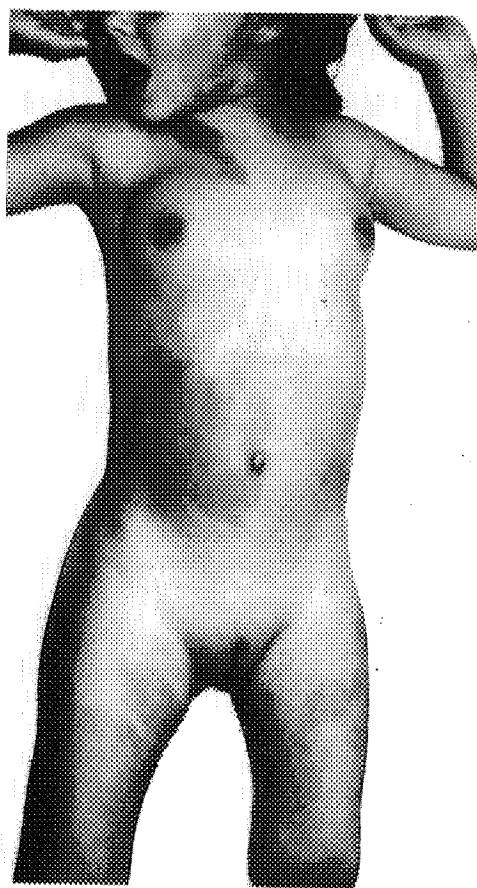

Fig. 1. Linear and patchy pattern of pigmented skin lesions suggesting mosaicism in a four-year-old girl affected with the McCune-Albright syndrome. Note the S-figure of uninvolved skin within the area of pigmentation on the right side of the abdomen. Sexual precocity was noted during the first months of life when regular menstrual periods began.

examining a four-year-old girl affected with the disease, I had the impression that the areas of pigmentation followed the lines of Blaschko (1901) (Fig. 1). An evaluation of photographs published by other authors confirmed this assumption. The typical fountain-like, V-shaped pattern on the back has been documented by Benedict et al. (1968) and Pierini et al. (1981). Evidence for

the characteristic S-shape on the lateral and anterior aspects of the trunk has been provided by Albright et al. (1938), Benedict et al. (1968) and Ortonne et al. (1980). On the extremities, a perpendicular pattern of linear lesions has been documented by Strassburger et al. (1951) and Warkany (1971). The pattern of the lines of Blaschko was less conspicuous but still discernible on photographs published by Aarskog & Tveteraas (1968), Gorlin et al. (1976) and Smith (1982).

As a general rule, nevoid skin lesions following the lines of Blaschko visualize the dorso-ventral outgrowth of two different populations of cells during early embryogenesis, thus reflecting mosaicism (Happle 1978). As patients suffering from the McCune-Albright syndrome show this cutaneous pattern, it is likely that their organism is composed of two different cell clones.

Evidence for Lethality of the Gene

If the cutaneous mosaicism would be merely functional, as proposed in several other skin disorders arranged in a pattern following the lines of Blaschko (Happle 1985), one would expect that the McCune-Albright syndrome should be a hereditary trait. All cases, however, are sporadic, and this is best explained by the action of a "dominant" lethal gene, killing the embryo during its development. Cells bearing this mutation would be able to survive only in a mosaic state, in close proximity with normal cells. (The same mechanism of origin may apply to several other sporadic syndromes showing a mosaic distribution of anomalies. For obvious reasons, this mosaic pattern will be most easily detected when the underlying gene defect involves the skin.)

Mechanisms Which May Give Rise to the Mosaic

The mosaic pattern observed in the

McCune-Albright syndrome may be produced either by a gametic half chromatid mutation, as first assumed for incontinentia pigmenti in males by Lenz (1975), or by an early somatic mutation. A unilateral or even more circumscribed involvement would result from a mutation occurring at a later time in embryogenesis.

Applicability and Relevance of the Concept

What can be learned from this concept for the understanding of the various clinical features of the McCune-Albright syndrome?

First, this theory explains the scattered and asymmetric distribution of bone lesions, including the marked asymmetry of the face (Delacrétaz & Rutschmann 1960, Firat & Stutzman 1968).

Second, the concept of mosaicism explains the protean variability of endocrine disturbances observed in this syndrome (DiGeorge 1975). In the past, there was a controversy as to whether the endocrine dysfunctions are mediated by hypothalamic-pituitary mechanisms (Hall & Warrick 1972, Lightner et al. 1975, Chung et al. 1983), or result from autonomous activity of peripheral glands (Danon et al. 1975, Giovannelli et al. 1978, D'Armiento et al. 1983). The proposed concept implies that both mechanisms are possible, depending on the random distribution of mutant cells within the endocrine glands. This view is supported by the histological demonstration of a mosaic distribution of abnormal cells within endocrine glands (Kovacs et al. 1984), and by the clinical observation that sexual precocity may be arrested by unilateral ovariectomy (Pray 1951).

Third, this concept explains the occurrence of incomplete forms of the syndrome (Grant & Martinez 1983, Lorini et al. 1984) which would be attributed to a minor proportion of mutant cells within the mosaic.

Fourth, mosaicism resulting from a ga-

metic half chromatid mutation may explain the simultaneous occurrence of this nonhereditary trait in monozygotic twins (Lemli 1977). The twins differed with regard to the degree of involvement, and this would be due to a random distribution of the mutant cells.

Conclusion

In the McCune-Albright syndrome, both male and female patients are able to have offspring. For the practical purpose of genetic counseling, the action of a lethal gene would explain why the risk of recurrence is not increased for the patients' sibs and children. The concept would imply that affected women should have an increased rate of abortions. The loss of the zygote, however, may already occur at the time of implantation and thus remain unnoticed. Special attention should be given to this question in further clinical studies.

Moreover, if the concept of mosaicism holds true, an *in vitro* comparison of the two different populations of cells may help to further elucidate the underlying gene defect.

References

- Aarskog, D. & E. Tveteraas (1968). McCune-Albright's syndrome following adrenalectomy for Cushing's syndrome in infancy. *J. Pediatr.* **73**, 89-96.
- Albright, F., B. Scoville & H. W. Sulkowitch (1938). Syndrome characterized by osteitis fibrosa disseminata, areas of pigmentation, and a gonadal dysfunction. Further observations including the report of two more cases. *Endocrinology* **22**, 411-421.
- Benedict, P. H., G. Szabó, T. B. Fitzpatrick & S. J. Sinesi (1968). Melanotic macules in Albright's syndrome and in neurofibromatosis. *JAMA* **205**, 618-626.
- Blaschko, A. (1901). *Die Nervenverteilung in der Haut in ihrer Beziehung zu den Erkrankungen der Haut*. Wien & Leipzig, Braumüller.

- Boenheim, F. & T. H. McGavack (1952). Polyostotische fibröse Dysplasie. *Erg. inn. Med. Kinderheilk.* **3**, 157-184.
- Chung, K. F., J. Alagband-Zadeh & A. Guz (1983). Acromegaly and hyperprolactinemia in McCune-Albright syndrome. Evidence of hypothalamic dysfunction. *Am. J. Dis. Child.* **137**, 134-136.
- Danon, M., S. J. Robboy, S. Kim, R. Scully & J. D. Crawford (1975). Cushing syndrome, sexual precocity, and polyostotic fibrous dysplasia (Albright syndrome) in infancy. *J. Pediatr.* **87**, 917-921.
- D'Armiento, M., G. Reda, A. Camagna & L. Tardella (1983). McCune-Albright syndrome: Evidence for autonomous multiendocrine hyperfunction. *J. Pediatr.* **102**, 584-586.
- Delacrétaz, J. & J. P. Rutschmann (1960). Syndrome d'Albright et troubles associés. *Dermatologica* **121**, 107-120.
- DiGeorge, A. M. (1975). Albright syndrome: Is it coming of age? *J. Pediatr.* **87**, 1018-1920.
- Firat, D. & L. Stutzman (1968). Fibrous dysplasia of the bone. Review of twenty-four cases. *Am. J. Med.* **44**, 421-429.
- Frenk, E. (1971). Etude ultrastructurale des taches pigmentaires du syndrome d'Albright. *Dermatologica* **143**, 12-20.
- Giovannelli, G., S. Bernasconi & G. Banchini (1978). McCune-Albright syndrome in a male child: A clinical and endocrinological enigma. *J. Pediatr.* **92**, 220-226.
- Gorlin, R. J., J. J. Pindborg & M. M. Cohen, jr. (1976). *Syndromes of the Head and Neck*. 2nd Edit. New York, McGraw-Hill, pp. 441-445.
- Grant, D. B. & L. Martinez (1983). The McCune-Albright syndrome without typical skin pigmentation. *Acta Paediatr. Scand.* **72**, 477-478.
- Hall, R. & C. Warrick (1972). Hypersecretion of hypothalamic releasing hormones: A possible explanation of the endocrine manifestations of polyostotic fibrous dysplasia (Albright's syndrome). *Lancet* **i**, 1313-1316.
- Happle, R. (1978). Genetische Interpretation streifenförmiger Hautanomalien. *Hautarzt* **29**, 357-363.
- Happle, R. (1985). Lyonization and the lines of Blaschko. *Hum. Genet.* **70**, 200-206.
- Kovacs, K., E. Horvath, M. O. Thorner & A. D. Rogol (1984). Mammosomatotroph hyperplasia associated with acromegaly and hyperprolactinemia in a patient with the McCune-Albright syndrome. A histologic, immunocyto-logic and ultrastructural study of the surgically-removed adenohypophysis. *Virchows Arch. [A.] (Pathol. Anat. Histopathol.)* **403**, 77-86.
- Lemli, L. (1977). Fibrous dysplasia of bone. Report of female monozygotic twins with and without the McCune-Albright syndrome. *J. Pediatr.* **91**, 947-949.
- Lenz, W. (1975). Gametic half chromatid mutations may explain incontinentia pigmenti in males. *Am. J. Hum. Genet.* **27**, 690.
- Lightner, E. S., R. Penny & S. D. Frasier (1975). Growth hormone excess and sexual precocity in polyostotic fibrous dysplasia (McCune-Albright syndrome): Evidence for abnormal hypothalamic function. *J. Pediatr.* **87**, 922-927.
- Lorini, R., D. Larizza, M. Cisternino, G. Beluffi & F. Severi (1984). The McCune-Albright syndrome. *Acta Paediatr. Scand.* **73**, 860.
- McKusick, V. A. (1983). *Mendelian Inheritance in Man*. Catalogs of autosomal dominant, autosomal recessive, and X-linked phenotypes. 6th Edit. Baltimore, Johns Hopkins University Press, p. 440.
- Ortonne, J. P., E. Brocard, D. Floret, H. Perrot & J. Thivolet (1980). Valeur diagnostique des taches café-au-lait (T.C.L.). *Ann. Dermatol. Venereol. (Paris)* **107**, 313-327.
- Pierini, A. M., J. P. Ortonne & D. Floret (1981). Signes dermatologiques du syndrome de McCune-Albright. A propos d'un cas. *Ann. Dermatol. Venereol. (Paris)* **108**, 969-976.
- Pray, L. G. (1951). Sexual precocity in females. Report of two cases, with arrest of precocity in the McCune-Albright syndrome after removal of a cystic ovary. *Pediatrics* **8**, 684-692.
- Smith, D. W. (1982). *Recognizable Patterns of Human Malformation. Genetic, Embryologic and Clinical Aspects*. 3rd Edit. Philadelphia, W. B. Saunders, p. 380.
- Strassburger, P., C. Z. Garber & H. Hallock (1951). Fibrous dysplasia of bone. *J. Bone Joint Surg.* **33A**, 407-420.
- Warkany, J. (1971). *Congenital Malformations. Notes and Comments*. Chicago, Year Book Medical Publishers, pp. 878-882.

Present address:

Prof. R. Happle
Department of Dermatology
University of Nijmegen
Javastraat 104
NL-6524 MJ Nijmegen
The Netherlands